



# National Museum of Health and Medicine

---

## Otis Historical Archives

### OHA 229 Medical Illustration Collection

#### Finding Aid for

#### Medical Illustrations Collection OHA 229

**Date of Records:** 1802-1960s

**Size:** 18 linear feet, 33 boxes

*Otis Historical Archives*  
*National Museum of Health and Medicine*

**Finding Aid by:** Eric W. Boyle

**Access and Use:** The Otis Historical Archives is committed to providing open access to its collections as much as possible within the limits of privacy and confidentiality. Some of the records may contain restricted material. Access to this collection is at the discretion of the Otis Historical Archives and material contained within the records may be subject to review before access is granted.

**Series/Scope and Content Note:** This artificial collection of medical art (completed primarily by Museum staff) includes illustrations from the nineteenth century, World War I era, the interwar period, and World War II through the 1960s. The collection is organized into three series based on chronology. Within each series the illustrations are organized by the individual artists represented. A wide range of military medicine subjects include battlefield wounds, anatomical and pathological studies, hygiene and preventive medicine measures, and surgical techniques.

#### **SERIES 001: PRE-WORLD WAR I ERA ILLUSTRATIONS**

This series, limited to Box 001, consists of two 19<sup>th</sup>-century caricatures by Milton and Williams, and four post-Civil War medical illustrations by two unknown artists and Schultze.



**SERIES 002: WORLD WAR I ERA ILLUSTRATIONS**

This series comprises the bulk of the collection (Boxes 001-017) and includes several hundred illustrations from the following artists: Bower, Brainard, Chesney, Chickering, Conrath, Drake, Edwards, Ewald, Faber, French, Goodwin, Handforth, Hier, Meyer, Moncure, More, O’Brien, Owens, Perry, Prior, Richardson, Schwarz, Stocking, PBS, JFS, and Wild. Box 018 contains single pieces by Butler, Lambert, Mayer, Summers, Thayer, and Waters. Boxes 019-022 include nearly 100 illustrations by unknown artists.

**SERIES 003: POST-WORLD WAR I ERA ILLUSTRATIONS**

This series (Boxes 023-032) includes a series of illustrations by Burrage, Cleare, Dorne, Gibbons, Jex, Jones, Netter, Simpkin, and Wilson. Boxes 031-033 contain single pieces by Askey, Childs, Day, Hadden, Hollis, Potter, Smith, and Sturm along with a limited number of illustrations by unknown Artists.

**Contents**

---

**SERIES 001: PRE-WORLD WAR I ERA ILLUSTRATIONS** .....4

**Box 001: 19th-Century Caricatures and Post-Civil War Illustrations** .....4

**Box 001: Post-Civil War Era Illustrations** .....5

**SERIES 002: WORLD WAR I ERA ILLUSTRATIONS** .....6

**Box 001: Bower, Brainard and Chesney** .....6

**Box 002: Chesney, Chickering and Conrath** .....17

**Box 003: Drake, Edwards and Ewald**.....22

**Box 004: F.F. Faber** .....28

**Box 005: French**.....36

**Box 006: Goodwin** .....45

**Box 007: Handforth, Hier, Meyer, Moncure, More, O’Brien and Owens**.....51

**Box 008: J.J. Owens** .....65

**Box 009: E.S. Perry [1 of 2]** .....71

**Box 010: E.S. Perry [2 of 2]** .....80

**Box 011: F.E. Prior [1 of 3]**.....83



Box 012: Prior [2 of 3].....	90
Box 013: Prior [3 of 3] (Oversized).....	93
Box 014: Richardson [1 of 2] .....	100
Box 015: Richardson [2 of 2] .....	104
Box 016: Lt. William T. Schwarz.....	105
Box 017: Stocking, PBS, JFS and Wild.....	117
Box 018: Misc. Single Artist.....	134
Box 019: Unknown Artists, Drawings and B&Ws.....	137
Box 020: Misc. Unknown Artists (Color) .....	146
Box 021: Misc. Unknown Artists, Oversized [1 of 2] .....	158
Box 022: Misc. Unknown Artists, Oversized [2 of 2] .....	162
SERIES 003: POST-WORLD WAR I ILLUSTRATIONS.....	166
Box 023: Mildred G. Burrage, Halloran General Hospital.....	166
Box 024: Cleare and Dorne .....	173
Box 025: Gibbons .....	180
Box 026: Garnet W. Jex.....	186
Box 027: Tom Jones.....	193
Box 028: Frank H. Netter's Drawings of Diseased Lungs: .....	202
Box 029: A.N. Simpkin .....	208
Box 030: Woodrow Wilson @ Mc Cornack Hospital .....	213
Box 031: Working Drawings for Dibble and McCormick Hospitals.....	221
Box 032: Misc. Artists .....	223
Box 033: Elementary Sanitation for Chinese .....	230



## SERIES 001: PRE-WORLD WAR I ERA ILLUSTRATIONS

### Box 001: 19th-Century Caricatures and Post-Civil War Illustrations

00001: "Monster Soup Commonly Called Thames Water," Vide Milton, ca. 1830-35



00002: "The Tractors," C. Williams, 1802





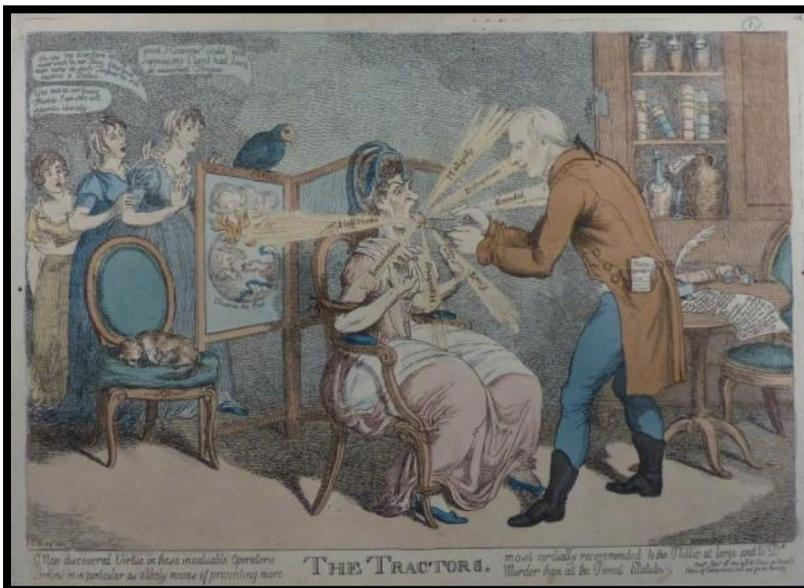

## **Box 001: Post-Civil War Era Illustrations**

00003: Unknown Artist, Head Wound, Surgeon G.E. Bushnell, 3/9/82



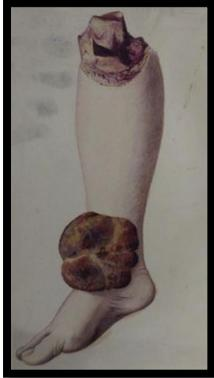

00004: Unknown Artist, Leg Wound, A.T., A White Female, 12/22/92



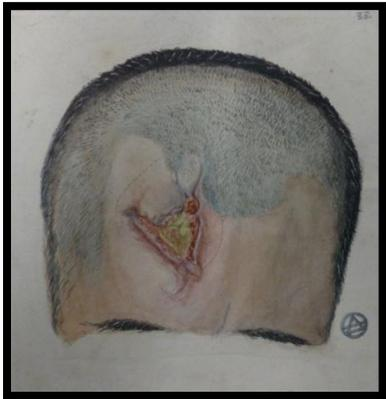

00005: Wm. Schultze, Chronic Ulcer of Rt. Leg (2 images), Henry Jackson, Acc # 10001944, PS # 3095





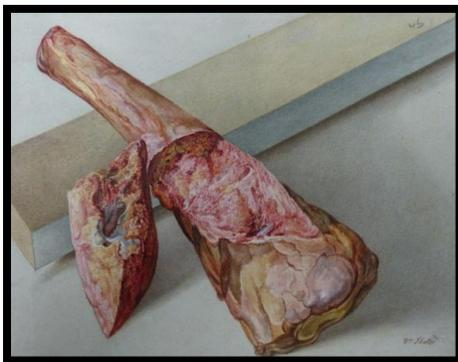

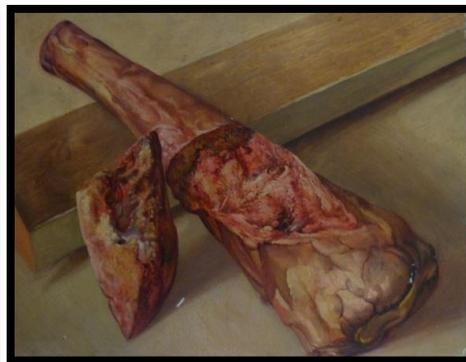

## SERIES 002: WORLD WAR I ERA ILLUSTRATIONS

### Box 001: Bower, Brainard and Chesney

Illustrations by Lt. M.L. Bower:

00006: Section of Tuberculous Intestine, 1918



00007: Specimen G319, Trachea and Lungs From Dog Dying One Day After Exposure to Arsine



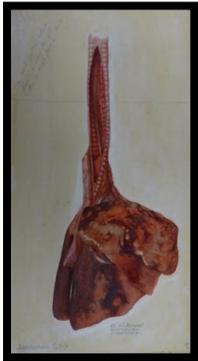

00008: Specimen BL40, Pneumonia Confined to One Lobe in Dog Dying 5 Days After Exposure





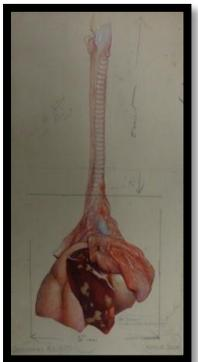

00009: Specimen C569, Trachea and Lungs (Unlabeled)



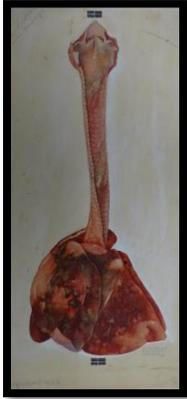

**Illustrations by Sgt. E. Brainard:**

00010: Bullet Wound Above Knee, n.d., Pencil

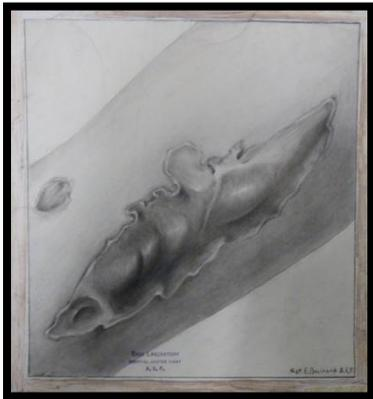

00011: Mustard Burns (Back), 10/10/18, Watercolor, Pvt. Jacob Leifer

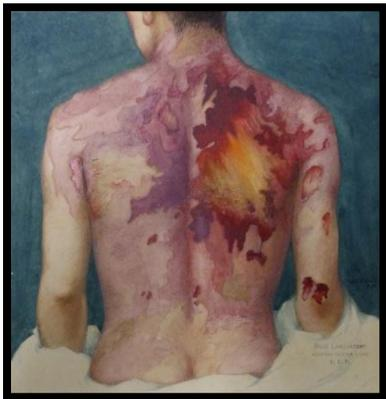

00012: Brain, 10/6/18, Pvt. Edgar McCarthy



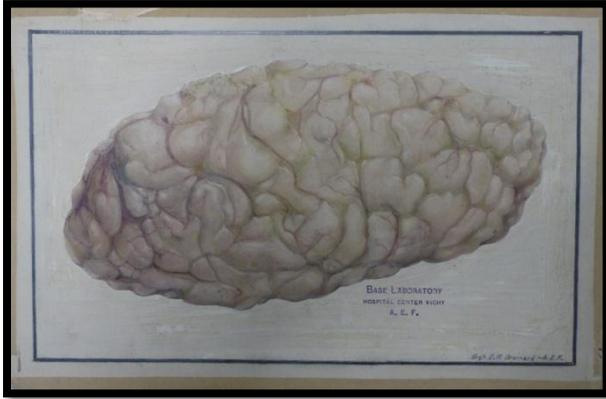

00013: Peritoneal Cavity, 12/9/18, 1<sup>st</sup> Sgt. Hugh Gregory



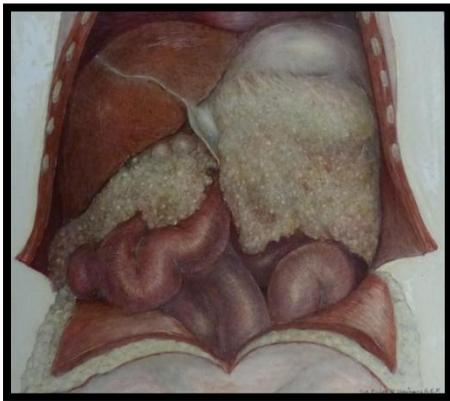

00014: Open Chest (Autopsy), n.d., Eric Bauer

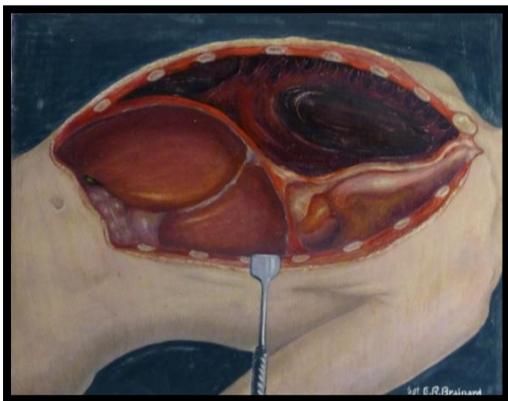

00015: Right Lung (Septic Thrombosis), n.d., Pvt. RHC Strong



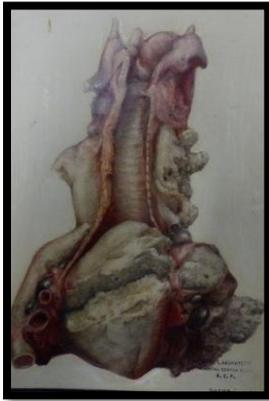

00016: Two Pictures of Open Chest (Autopsy), n.d., 1<sup>st</sup> Lt. W.L. Argo



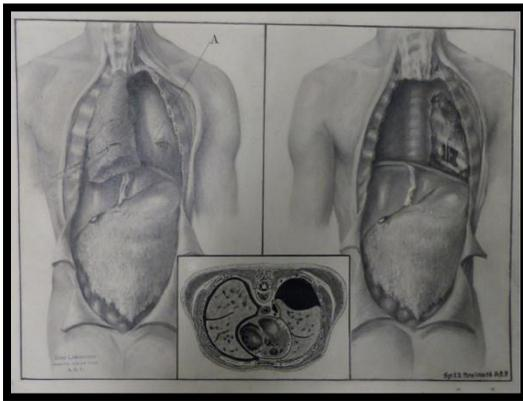

00017: Tuberculosis of Peribronchial Glands" n.d., Pvt. Trailer





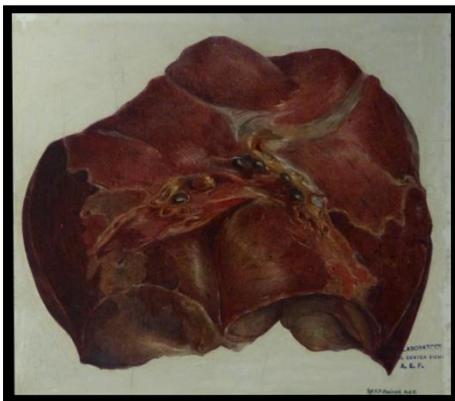

00018: Trachea and Lung, 10/2/18, Chas. Frankhauser



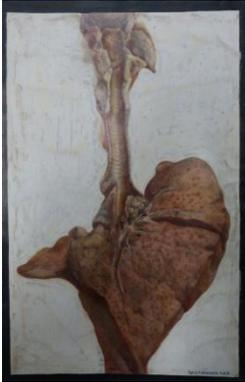

00019: Section of Lung, n.d., Pvt. W. Deaker



00020: Infected Ulcer of Hand, 9/22/18, Pvt. Frank Schlend



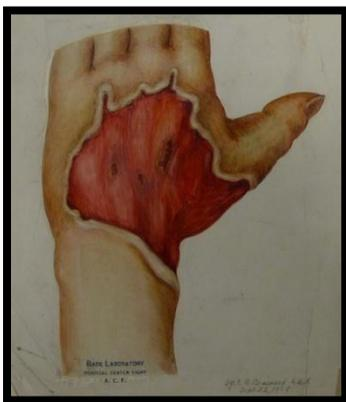

00021: Misc. Section of Internal Organ, ca. 1917-19

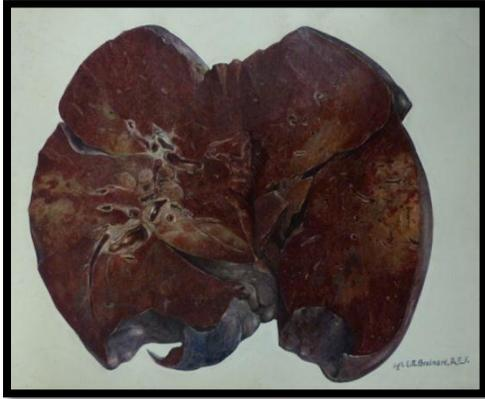

**Illustrations by C.C. Chesney:**

00022: Paralysis, Complete, of Left Musculospinal Nerve, 11/13/18, Pvt. Frank Bactus

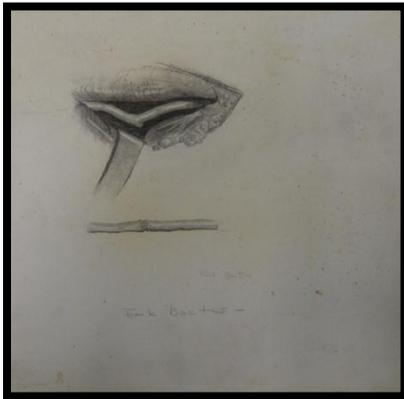

00023: Paralysis, Complete, of Right Ulnar Nerve, 12/16/18, Col. Edward Bauman

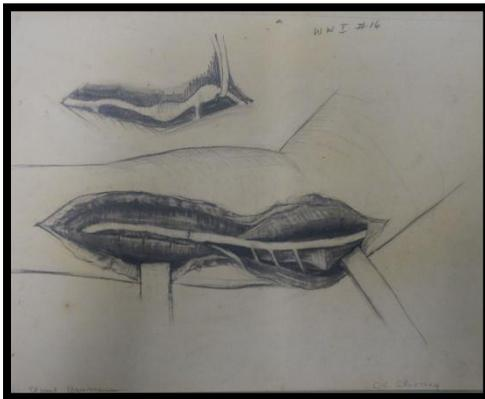

00024: Paralysis, Partial, of Right Ulnar Nerve, 12/2//19, Pvt. Amedio Bilancetti



00025: Paralysis, Complete, of Left Internal Popliteal Nerve, 5/31/19, Frank Byrne



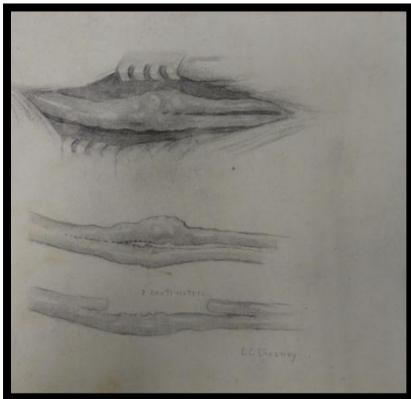

00026: Paralysis, Partial, of Left Sciatic Nerve, 12/4/18, Pvt. Sam Conley

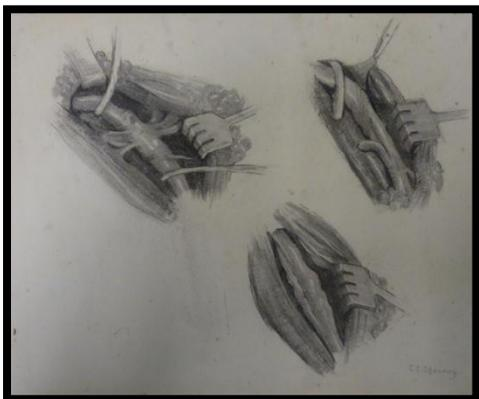

00027: Avulsion of Brachial Plexus, 12/19/18, Pvt. Max Davis (With Case History)



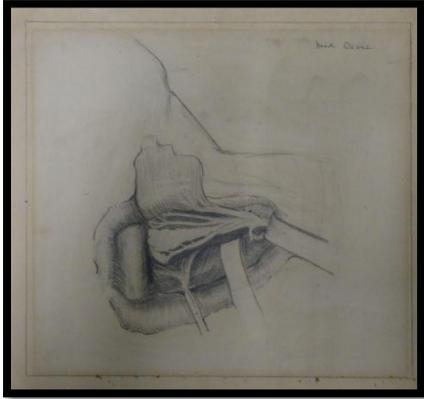

00028: Paralysis, Partial, of Median Ulnar Nerve, 11/6/18, Pvt. Charles Greenleaf [1 of 2]

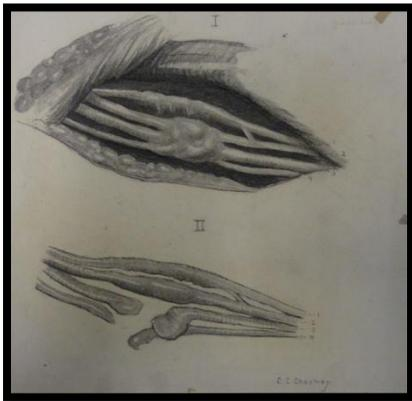

00029: Paralysis, Partial, of Internal Cutaneous Nerves, 11/6/18, Pvt. Charles Greenleaf [2 of 2]

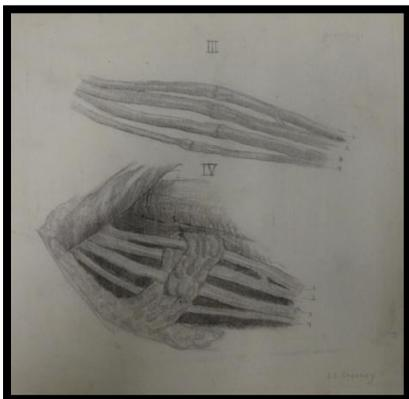

00030: Paralysis of Left Brachial Plexus, 11/6/18, Pvt. Charles Greenleaf (With Case History)



00031: Paralysis of Musculospinal Nerve, 12/10/18, 2<sup>nd</sup> Lt. Joseph Hanrahan

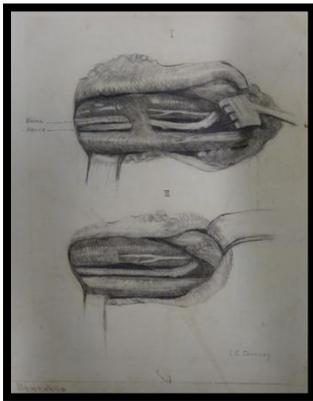

00032: Paralysis of Right Median Nerve, 11/25/18, Pvt. Christopher C. Howard

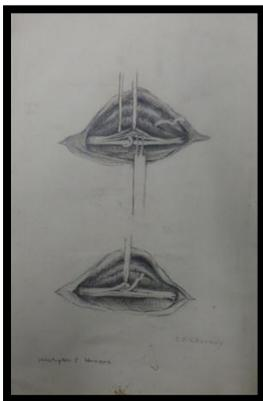

00033: Paralysis, Partial, Popliteal Nerves, 2/10/19, Pvt. John Masters



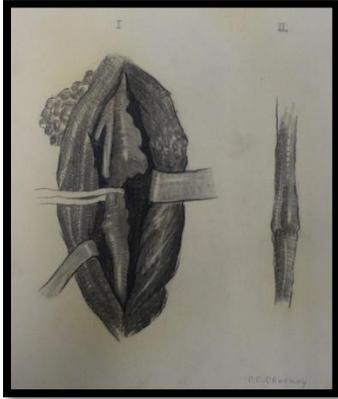

00034: Paralysis of Right Ulnar, Median and Internal Popliteal Nerves, 2/10/19, Wm. Murphy

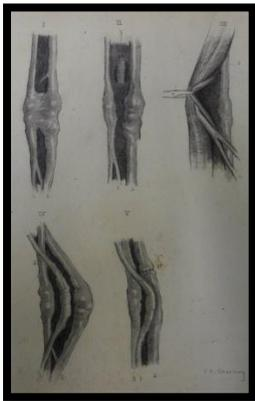

00035: Three Nerve Segments, 2 ½ Centimeters Long

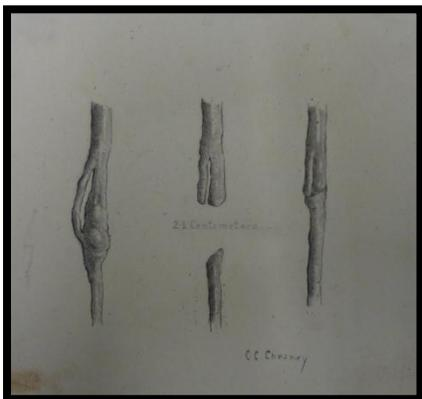

00038: Picture of Broken Nerve in Tissue and One Sewn Nerve by Itself



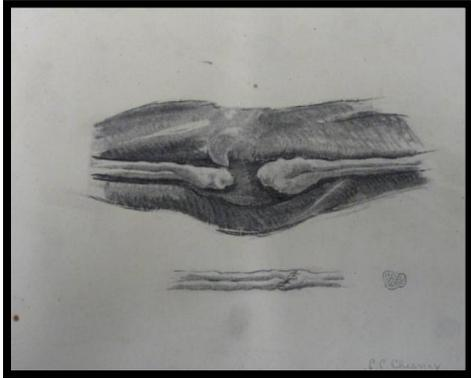

00039: Two Pictures of Nerves in Tissue, One Broken, Second Sewn





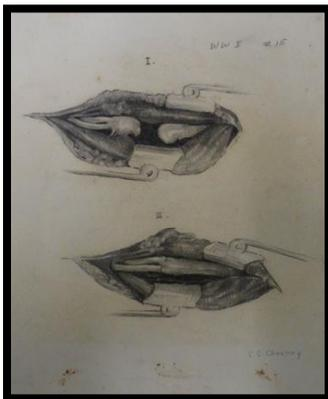

**Box 002: Chesney, Chickering and Conrath**

**Illustrations by C.C. Chesney:**

00001: Exploration of Sciatic, 12/11/18



00002: Popliteal Nerves, Pvt. Wm. Ulrich, 11/26/18



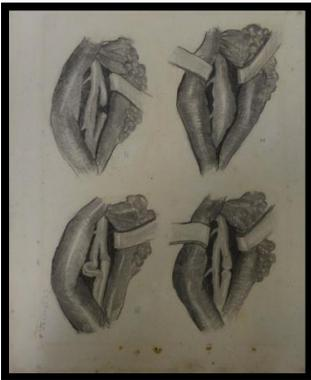

00003: Popliteal Nerves, Pvt. James R. Shearer, 1/29/19



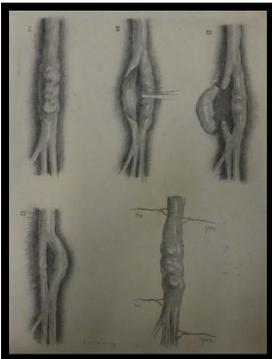

**Illustrations by Sgt. C.R. Chickering:**

00004: Bruise From Fall After Injection of Antitetanic Serum, Pvt. Geo. B. McDevitt



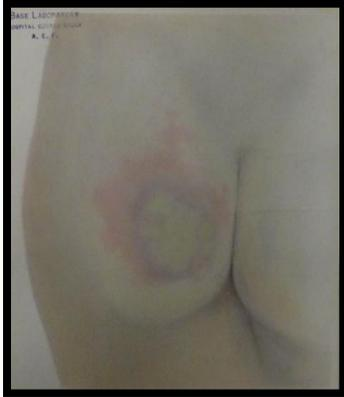

00005: Hemorrhages in Lung of Dog Killed 10 Days After Phosgene Gas



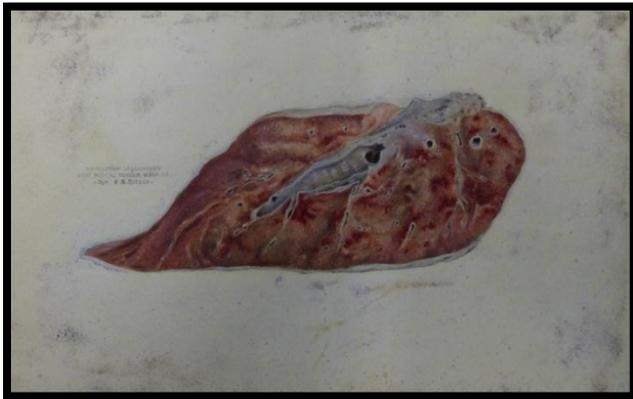

00006: Lung of Dog Surviving 5 Days After Exposure to Superpalite, Specimen A290M

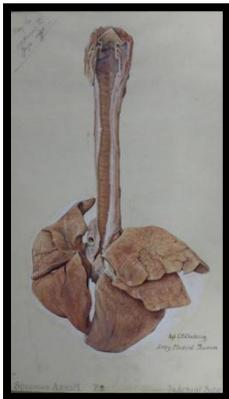

00007: Thoracic Organs in Situ of Dog Surviving 24 Hrs After Lethal Dose of Superpalite, Specimen A293



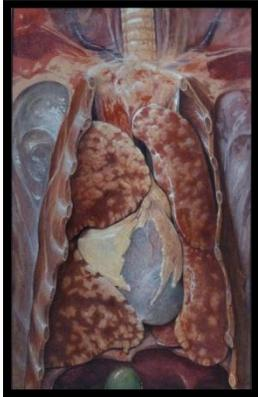

00008: Stones of Right Kidney, Pvt. Henry Oostdyke, AEF, 1918

00009: Typhoid Kidney, C.W. Rhode, cook, 7/16/18





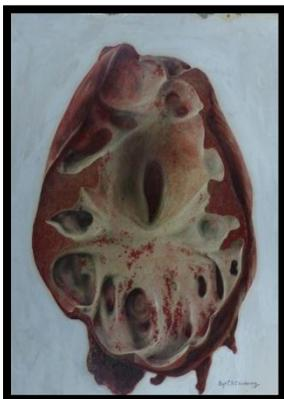

00010: GSW of Vertebra, Extradural Hemorrhage, Softening of Spinal Cord, Pvt. Fred D. Jones, 8/10/18

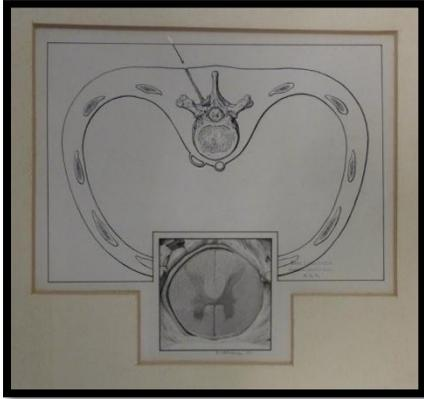

00011: Mustard Gas Burn, Pvt. Aug. W. Dreher, AEF, Dijon, France, 9/27/18



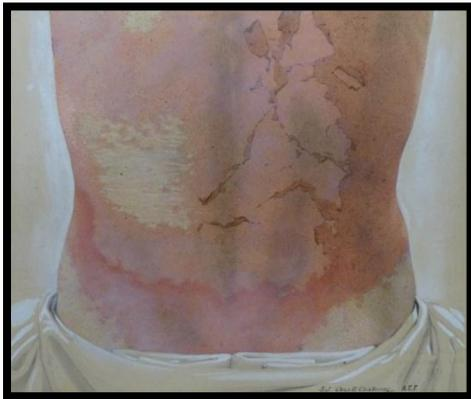

#### Illustrations by Conrath:

00012: Shrapnel Wound of Head Showing Point of Entrance and Tract of Shell Fragment

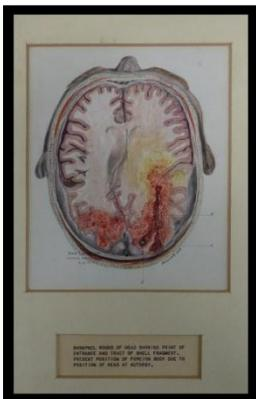

00013: Gunshot Wound of Head, Coil Spring Drainage



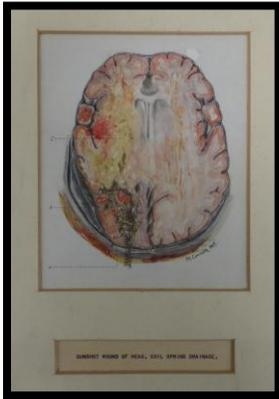

00014: Gunshot Wound, Groin, Henri Sylvester, 8/29/19



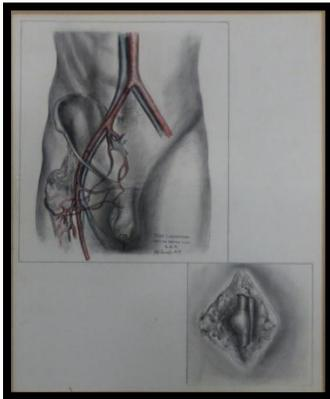

00015: Congenital Absence of Right Kidney at Autopsy, Pvt. Dan Kaufman, 7/28/18





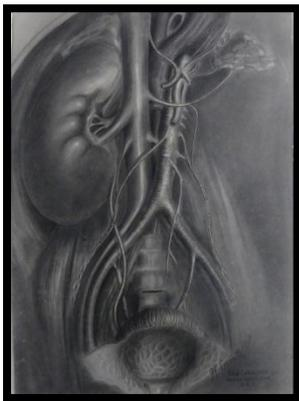

**Box 003: Drake, Edwards and Ewald**

**Illustrations by Drake:**

00001: Section of Lung, Acc #1136



00002: Heart, Acc # 1321

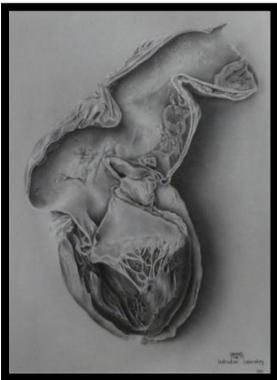

00003: Papilloma of the Kidney, Involving Pelvis and Ureter, Acc #1343



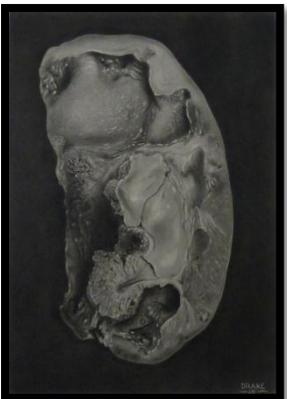

00004: Heart, Acc #1346

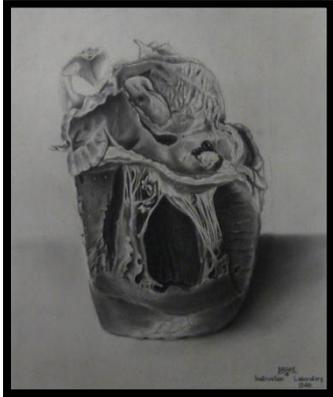

**Illustrations by Parke E. Edwards:**

00005: Anterior Surface, Right Lung, 10/13/18

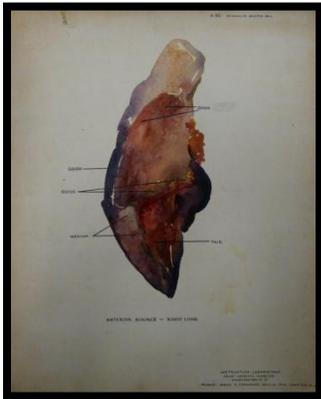

00006: Right Lung, 10/13/18





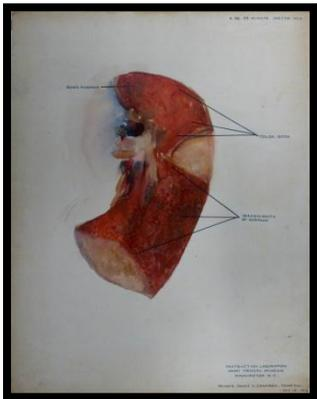

00007: Left Lung, Autopsy No. 80



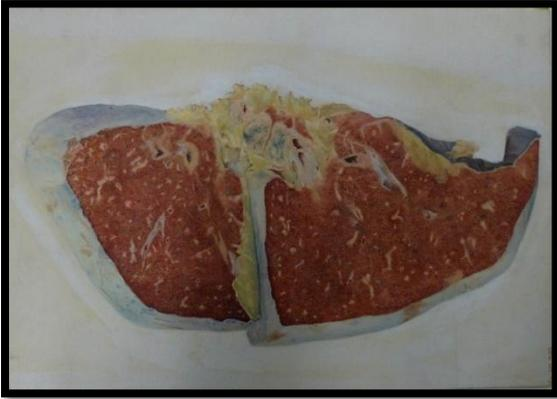

00008: Left Lung, Autopsy No. 81, 10/17/18



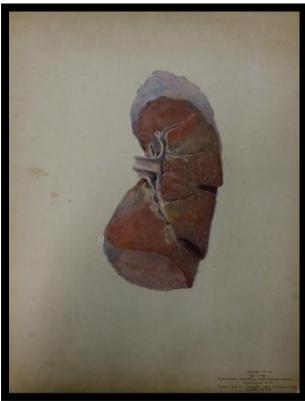

00009: Left Lung, Autopsy No. 82, 10/17/18





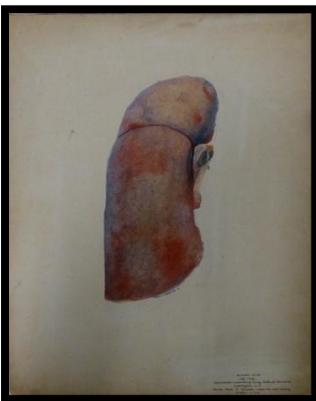

00010: Left Lung, Autopsy No. 89, 10/19/18



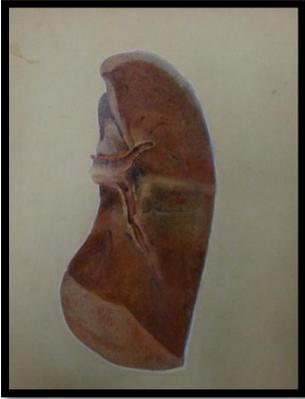

00011: Left Lung, Autopsy No. 92, 10/28/18

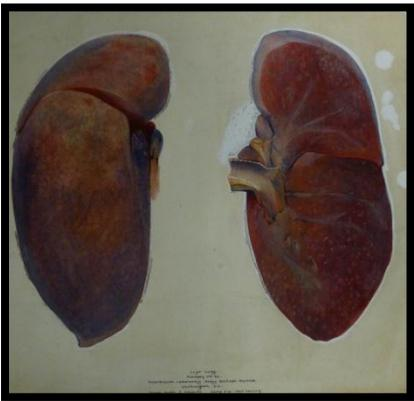

00012: Lung, Autopsy No. 479





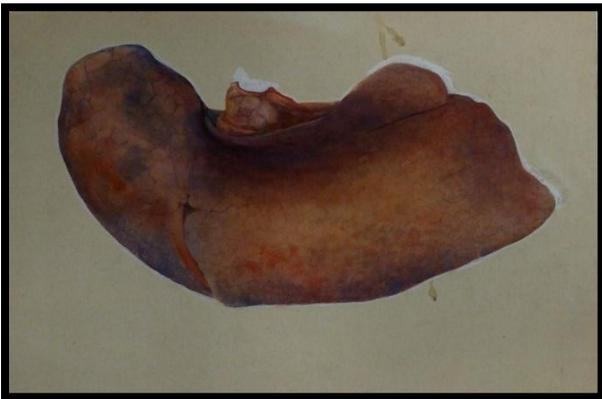

00013: Lungs, Autopsy No. 2707, 1/8/19

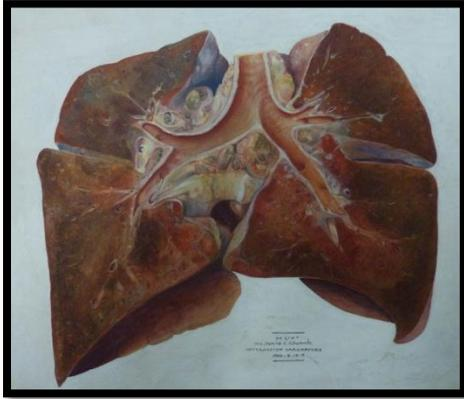

**Illustrations by L. Ewald:**

00014: Tongue and Trachea, Section VI, n.d.

00015: P1015, Heart and Lung of Dog Dying 24 Hours After Gassing





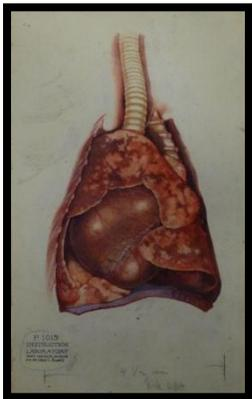

00016: CP218, Heart and Lung of Dog Dying 12 Hours After Chlorpicrin Gassing



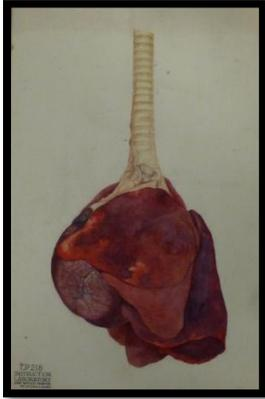

00017: Lung, Acc #114



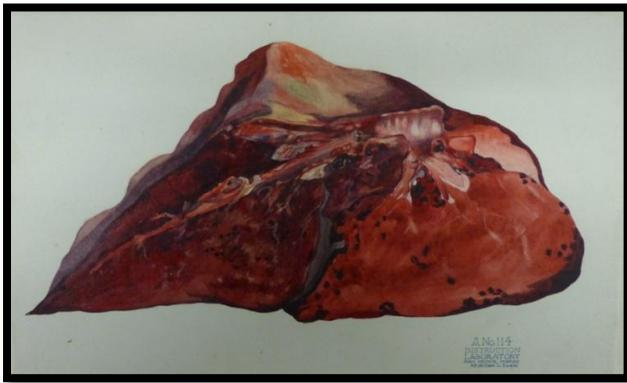

00018: Lung, Acc #134





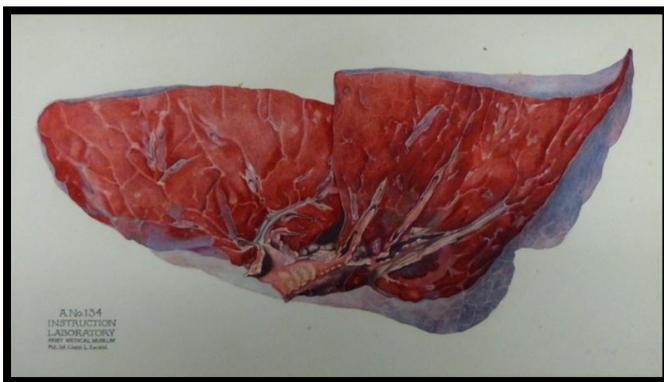

## **Box 004: F.F. Faber**

Note: Due to the large number of images in this series, only a representative sample of the images are provided in the finding aid below.

00001: #1, Neurorrhaphy, Pvt. Charles F. Caucher; Co. C; 126<sup>th</sup> Inf; DOI: 1 Aug 1918 @ Chateau Thierry



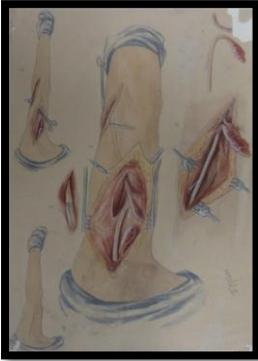

00002: #2, Neurorrhaphy, Pvt. Robert B. Gilmore; Co. B; 109<sup>th</sup> Inf.; DOI: 6 Sept 1918 @ Fismes



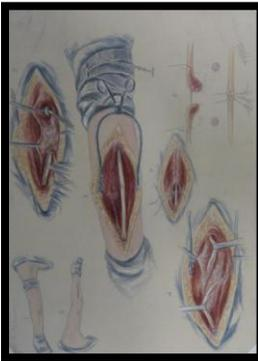

00003: #12, Neurorrhaphy, Pvt Earl E. Domer; Co. C; 58<sup>th</sup> Inf; DOI: 6 Aug 1918 @ Fismes





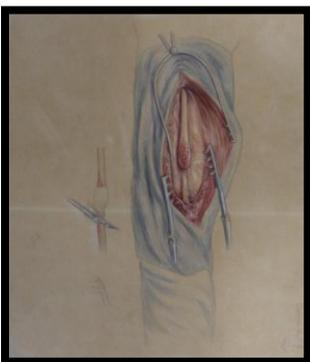

00004: #17, Neurorrhaphy, Pvt. Fred Stegkemper; Co.B; 26<sup>th</sup> Inf; DOI: 29 Sept. 1918 @ Verdun Sector



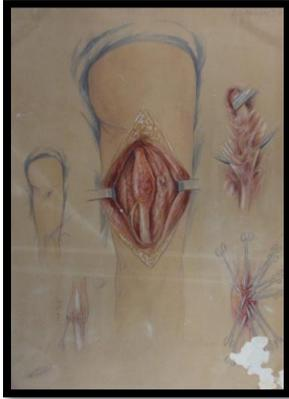

00005: #18, Neurorrhaphy, Corp. John I. Leslie; Co. Co; 110<sup>th</sup> Inf; DOI: 15 July 1918 @ Chateau Thierry



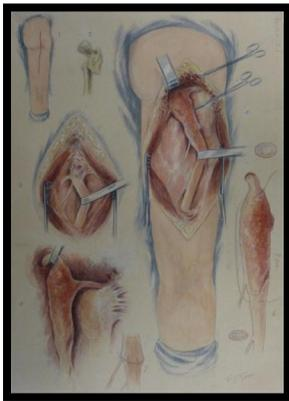

00006: #19, Nerve Transplant & Suture, Pvt. Kail Kuhl; Co. A; 59<sup>th</sup> Inf; DOI: 7 Aug 1918, Chateau Thierry

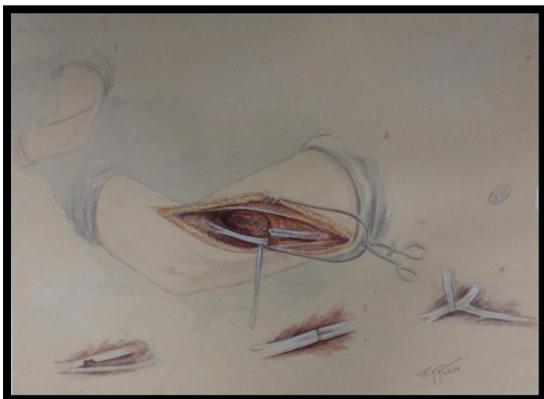

00007: #20, Neurolysis & Neurorrhaphy, Corp. Ray H. Miller; Co. C; 112<sup>th</sup> Inf; DOI: 8 Aug 1918 @ Fismes



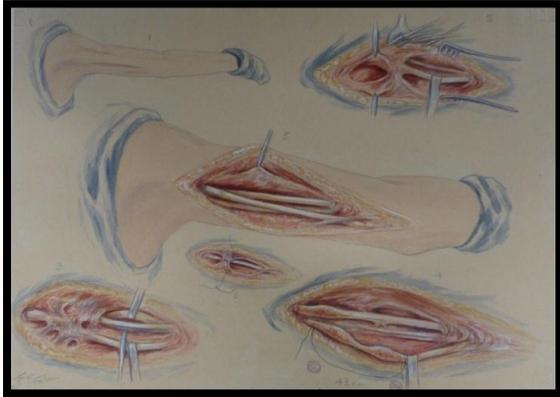

00008: #22, Neurorrhaphy, 2<sup>nd</sup> Lt. James H. Couper; MTC; DOI: 2 July 1917 @ Fort McPherson, GA

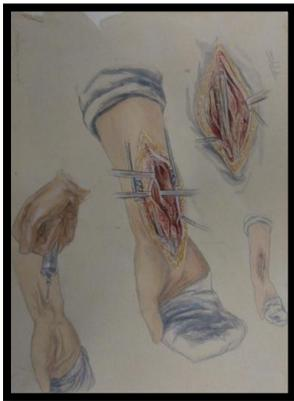

00009: #23, Neurorrhaphy, Pvt Andrew J. Barnes; Btty. D; 77<sup>th</sup> F.A.; DOI: 6 Oct 1918 @ Argonne Forest





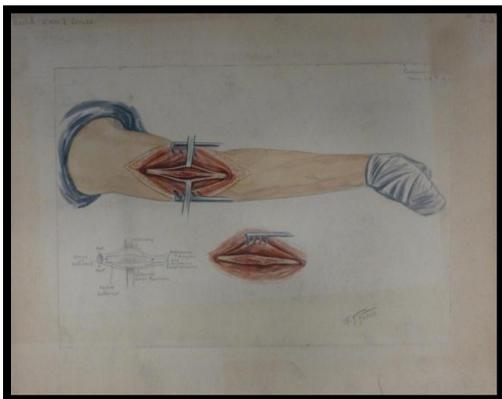

00010: #24, No Title, (Neurorrhaphy?), No additional information



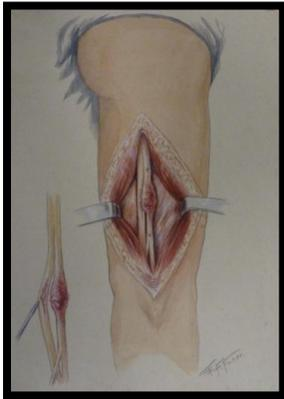

00011: #25, Neurorrhaphy, Cp Robert M. McCullough; Co. C; 15<sup>th</sup> M.G. Bn; DOI: 14 Sept '18 @ St. Mihiel  
00012: #26, Neurorrhaphy, Pvt. Frank Ripley; Co. A; 305<sup>th</sup> Mq; DOI: 5 Oct 1918 @ Argonne Forest  
00013: #32, Neurorrhaphy, Pvt. Robert L. Deeds; Co. D; 102<sup>nd</sup> Inf; DOI: 22 July 1918 @ Chateau Thierry  
00014: #33, Neurolysis, Pvt William Goldman; Co. A; 61<sup>st</sup> Inf; DOI: 13 Oct 1918 @ Argonne Forest  
00015: #34, Neurorrhaphy, Pvt Norman B. Emerson; Co. D; 18<sup>th</sup> Inf; DOI: 21 July 1918 @ Soissons  
00016: #35, No Title, Gavino Zinter, Col L; 47<sup>th</sup> Inf; DOI: 29 Sept 1918 @ Verdun Sector, See #64  
00017: #36, Neurorrhaphy, Corp. Norman Gray, Co. D; 101<sup>st</sup> Inf; DOI: 27 Oct 1918 @ Verdun Sector  
00018: #37, Neurorrhaphy, Cp. Gilbert H. Kohlmierl; Co. M; 30<sup>th</sup> Inf; DOI: 9 Oct 1918 @ Argonne Forest  
00019: #38, No Title, (Neurorrhaphy?), No additional information  
00020: #39, Neurorrhaphy, Pvt Hugh Wilson; Hdqrs Co.; 314<sup>th</sup> Inf; DOI: 28 Sept 1918 @ Verdun  
00021: #42, Neurorrhaphy, Pvt Charles Schmidlin; Co. B; 113<sup>th</sup> Inf; DOI: 12 Oct 1918 @ Verdun Sector  
00022: #43, Neurorrhaphy, Pvt Charles Wiseman; Hdqrs; 30<sup>th</sup> Inf; DOI: 4 Oct 1918 @ Champagne Front  
00023: #45, Neurorrhaphy, Pvt. Francis Sullinger; M.G. Co; 47<sup>th</sup> Inf; DOI: 27 Sept. 1918 @ Verdun  
00024: # 46, Neurorrhaphy, Pvt. Vincent Venuta, Co. D; 310<sup>th</sup> Inf; DOI: 22 Sept 1918 @ Verdun Front  
00025: #47, Neurolysis, Pvt. John J. Shaughnessy; Co. I; 23<sup>rd</sup> Inf; DOI: 27 June 1918 @ Chateau Thierry  
00026: #49, Neurorrhaphy, Pvt. George Branch, Co. A, 114<sup>th</sup> Inf; DOI: 18 April 1918  
00027: # 50, Neurorrhaphy/Neurolysis, Simmie Henderson; Co M; 112<sup>th</sup> Inf; DOI: 29 Sept '18 @ Argonne  
00028: #51, Neurorrhaphy, Pvt. Clinton J. Neal, Btty. C; 16<sup>th</sup> F.A.; DOI: 29 Sept 1918 @ Argonne Forest  
00029: #52, Neurorrhaphy, Corp. Edward D. O'Connell; Co. I; 314<sup>th</sup> Inf; DOI: 29 Sept 1918 @ Argonne  
00030: #53, Excision of Lateral Neuroma, 1<sup>st</sup> Lt. William H. Howard; 9<sup>th</sup> Inf; DOI: 18 July 1918 @ Soissons  
00031: #54, Partial Resection, Sgt. Frank L. McNulty; Co. A; 320<sup>th</sup> Inf; DOI: 30 Sept 1918 @ Argonne  
00032: #55, Nerve Transplant, Capt. Ralph M. Davenport; Co. B; Gen Hdqrs; DOI: 27 Feb 1918 @ Toule  
00033: #56, Neurorrhaphy, Corp. Alva Cole; Co. C; 313<sup>th</sup> Inf; DOI: 29 Sept 1918 @ Argonne Forest  
00034: #57, Pvt. Henry N. Jones; Batty. B; 103<sup>rd</sup> F.A.; DOI: 26 July 1918 @ Chateau Thierry, See # 66  
00035: #58, Neurorrhaphy, Pvt. Cornelius Davis; Btty. F; 7<sup>th</sup> F.A.; DOI: 21 July 1918 @ Soissons  
00036: #59, Neurorrhaphy, Pvt Mateo Zaffarano; Co. D; 324<sup>th</sup> Inf; DOI: 29 Sept 1918 @ Verdun



00037: #60, Neurorrhaphy, 3<sup>rd</sup> Operation

00038: #61, Cranioplasty, Pvt. George DeRosier; Co. G; 103<sup>rd</sup> Inf; DOI: 18 July 1918 @ Chateau Thierry

00039: #62, Neurorrhaphy and Neurolysis, Arthur F. Posner; Co. F; 1<sup>st</sup> Enq; DOI: 18 July '18 @ ChThierry

00040: #63, Cranioplasty, Charles J. Hilton, Cook; Co. H; 165<sup>th</sup> Inf; DOI: 15 July 1918@ Champagne



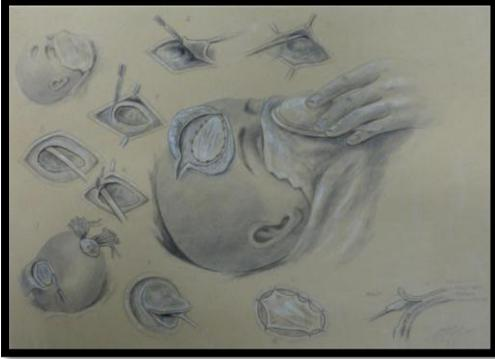

00041: #64, Neurorrhaphy, Pvt Gavino Zinter; Col L; 45<sup>th</sup> Inf; DOI: 29 Sept 1918 @ Verdun Sector, See 35



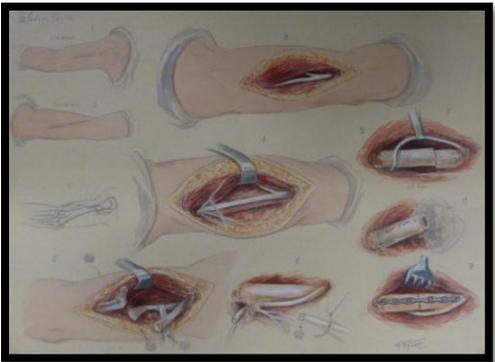

00042: #66, Arm Operation, Henry Hones; Btty B.; 103<sup>rd</sup> F.A.; DOI @ Chateau Thierry, See # 57

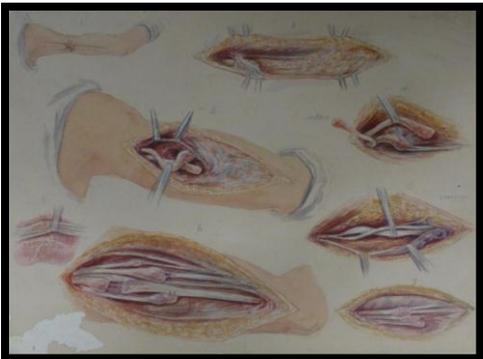

00043: #67, No title, Cyril Ford; DOI: 14 July 1918 (May not be Faber, possibly artist is J.F. Corbert)



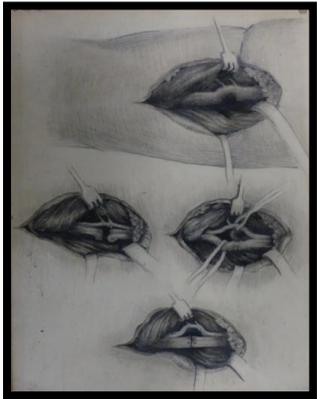

00044: #68, Fat Transplant, No additional information

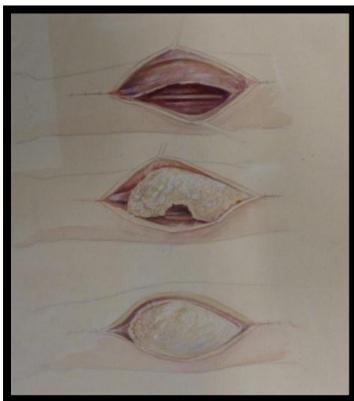

00045: #69, Aneurismorrhaphy and Neurolysis, Corp Raymond Kelly; Co. C; 109<sup>th</sup> Inf; DOI: 6 Sept 1918 @ Fismes

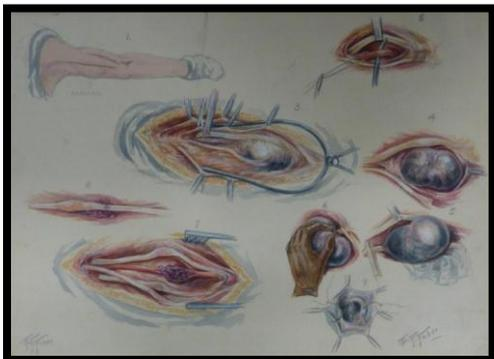

00046: #70, Neurorrhaphy and Neurolysis, 2<sup>nd</sup> Lt. John W. Wallace; 321<sup>st</sup> F.A.; DOI 1 Nov 1918 @ Verdun



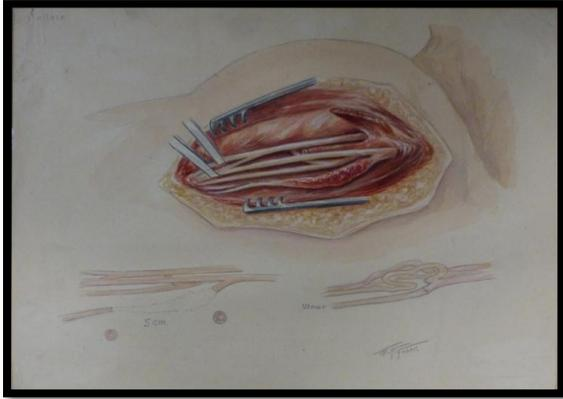

00047: No#, Femur Operation, No additional information



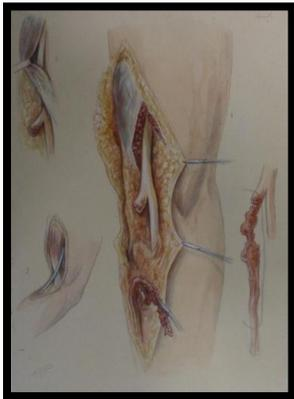

00048: No#, Femur Operation, No additional information





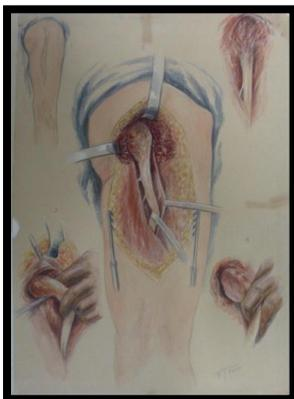

00049: No#, Pvt. 1<sup>st</sup> Class Oliver C. Smith; Co. A; 106<sup>th</sup> M.G. Bn; DOI: 4 Aug 1918 @ Ypves



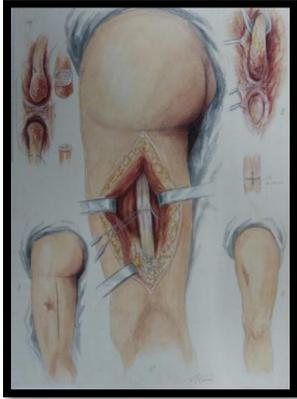

00050: No#, Neurolysis, Pvt Robert Morris; Co. K; 23<sup>rd</sup> Inf; DOI: 6 June 1918 @ Chateau Thierry



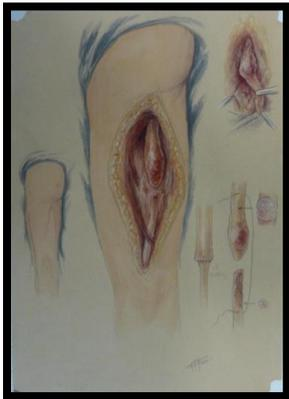

**Box 005: French**

00001: Retinitis Pigmentosa, Pvt. Rueben Hendrickson, No. 3081453



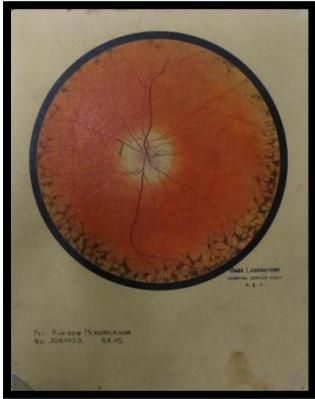

00002 Fundus of Eye Showing Injury by a Foreign Body, Floyd William, No. 285611

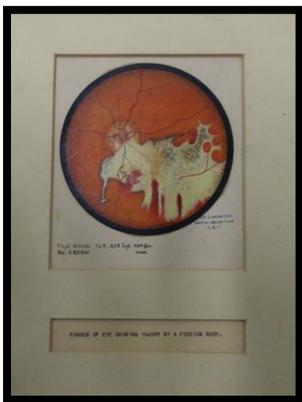

00003: Fundus of Eye Showing Injury by a Foreign Body, Pvt. E. Myers, No. 2709473

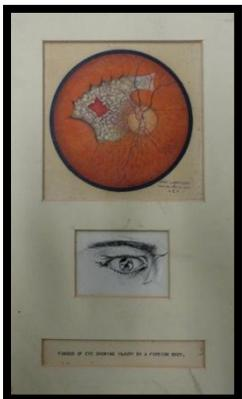

00004: Fundus of Eye Showing Tract of Foreign Body, Pvt. Earl Boze, No. 573481



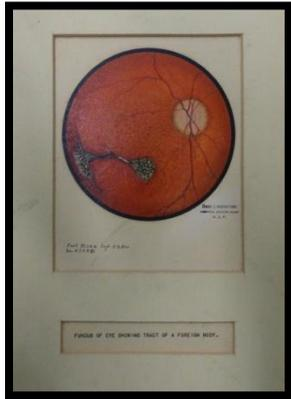

00005: Fundus of Eye Showing Injury by a Foreign Body, Pvt. John Monahan, No. 1695907

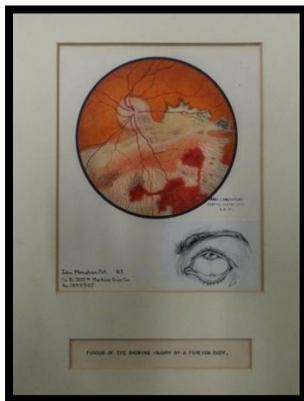

00006: Streptococcus Meningitis Following GSW of Lumbar Spine, Pvt. Ed. Saulek, 11/11/18





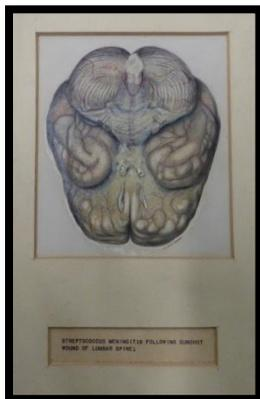

00007: Shrapnel Wound of Head, The Foreign Body Lodged in the Anterior Horn, Pvt. DH Call, 8/5/18



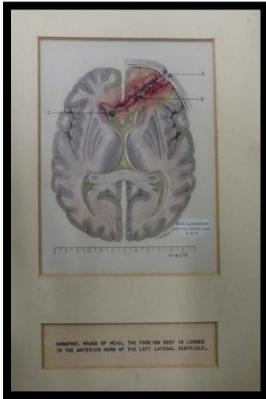

00008: Thrombo-Phlebitis Following GSW of Leg, Pvt. Sidney Rollins, 11/25/18

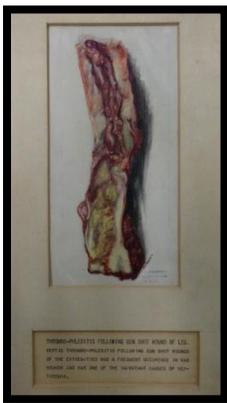

00009: Acute Encephalitis Associated with Tetanus Following GSW of Legs, Pvt. Peter Hubach, 10/14/18

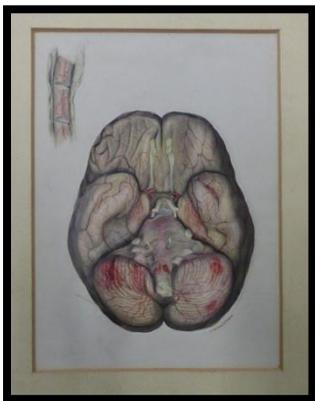

00010: Mastoid Operation, n.d.



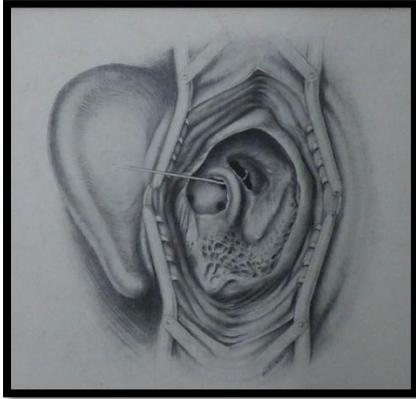

00011: Intestinal Infection, n.d.

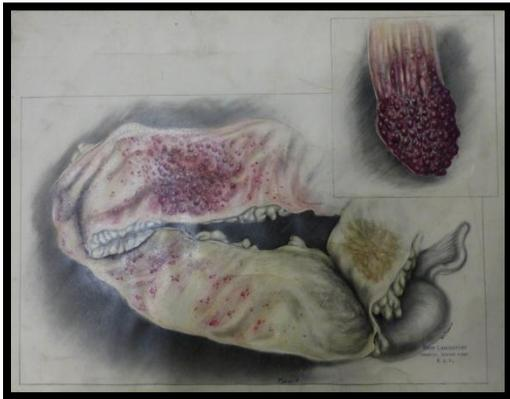

00012: Injury to Cheek and Tongue, Herbert H. Jones, No. 3208094

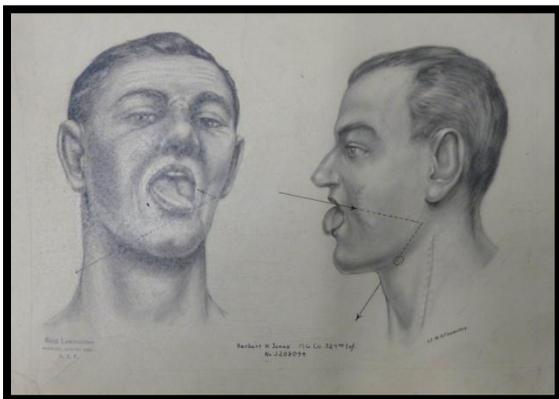

00013: Spinal Cord Injured by FB Without Penetrating Dura, Pvt. Valentine Martin, 1/11/19



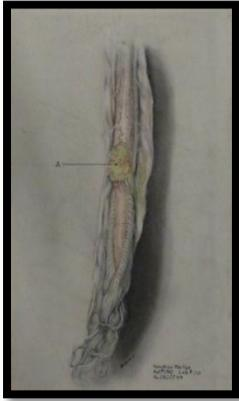

00014: GSW of Head with Abscess of Brain, Autopsy No. 307, n.d



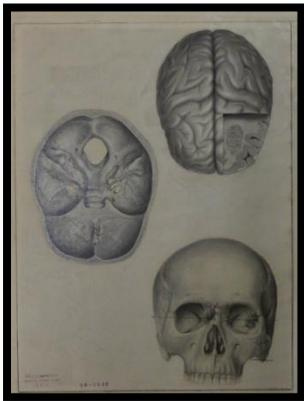

00015: Wound Over Right Temporal Region and Path of the FB, Pvt. G.S. Hargus, 9/15/18

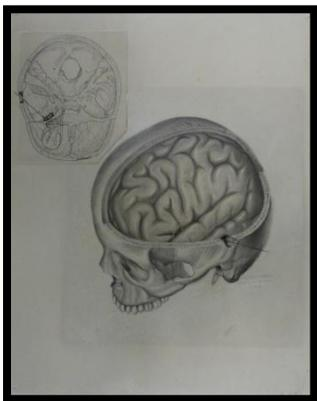

00016: Portion of Shell Lodged in Sacrum, Pvt. Ed Saulek, 10/11/18



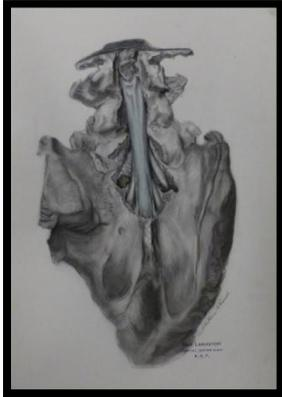

00017: Traumatic Aneurysm Right Facial Artery, Pvt. G. Duffy, 9/17/18



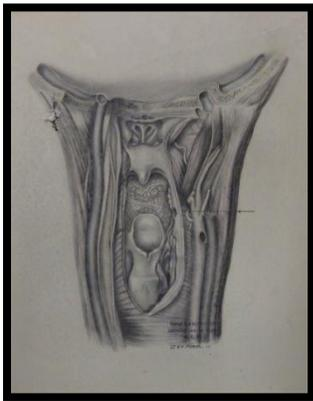

00018: GSW Showing Portion of Shell Lying On Spinal Cord, Pvt. Chas. Ysebart, 10/4/19





00019: Shell Casing Wound of Liver, Pvt. F. Houck, 11/5/18



00020: Septic Thrombo-Phlebitis, Right Lung with Embolic Abscesses, Pvt. Sidney Rolins, 11/25/18

00021: Abdominal Cavity Showing Hemorrhage, Muscle Tissue, 10/29/18

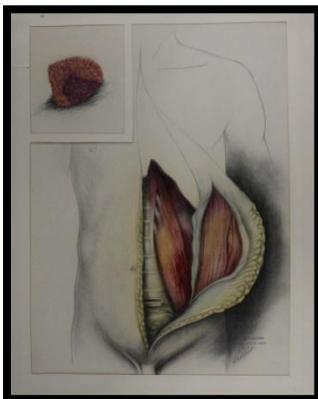

00022: Brain from Negro Soldier Showing Abnormal Pigmentation of Meninges, n.d.



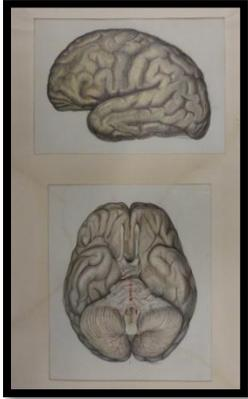

00023: Brain Showing Discoloration of Meninges, Fred Drake, Autopsy No. 117, n.d.

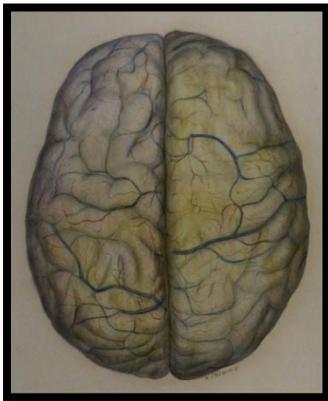

00024: Heart Showing Acute Endocarditis Due to Meningococcus, Pvt. R.L. Spainhour, 2/3/19

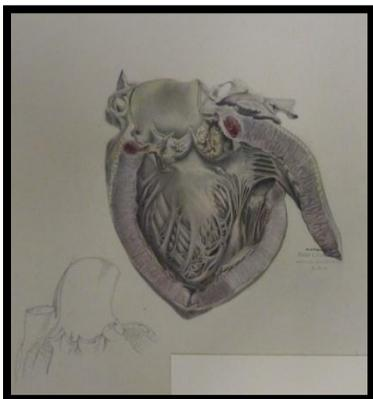

00025: GSW of Back, Spinal Cord Injured, Cpl. Alb. Poole, 8/4/18



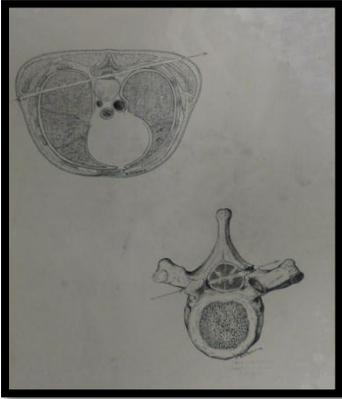

00026: Gunshot Wound of Head Showing Path of Bullet, Michael Gall, 7/18





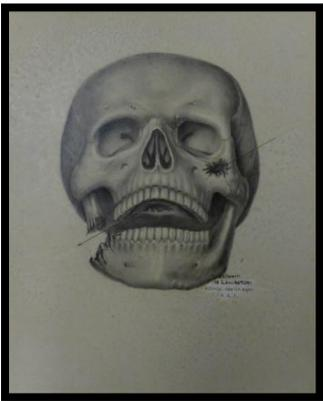

## **Box 006: Goodwin**

00001: GSW to Leg, Lt. Benj. H. Pollock, 3/1/19, Catalog No. 507



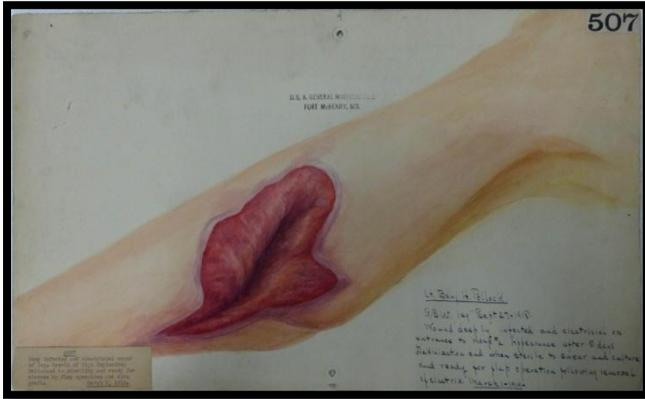

00002: Injury to Eye and Shrapnel to Face, Serial No. 1271644, Catalog No. 628



00003: GSW Herniating Into Skull Defect, William Murray, Serial No. 1697719, Aut. No. 160. Path. 402





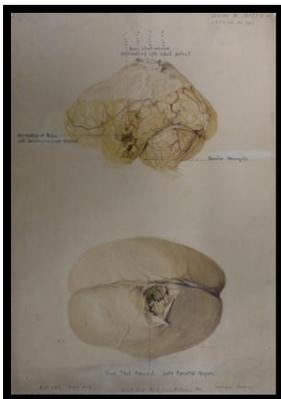

00004: Gunshot Wound to Shin, Serial No. 1283950, Catalog No. 2132



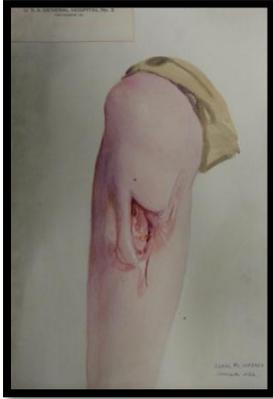

00005: Perforating Shoulder Wound, Serial No. 1686054, Catalog No. 2133



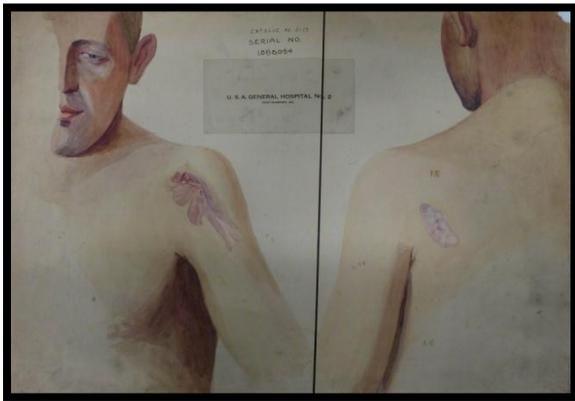

00006: Gunshot Wound, Carrel-Dakin Treatment, Serial No. 561101, Catalog No. 2134

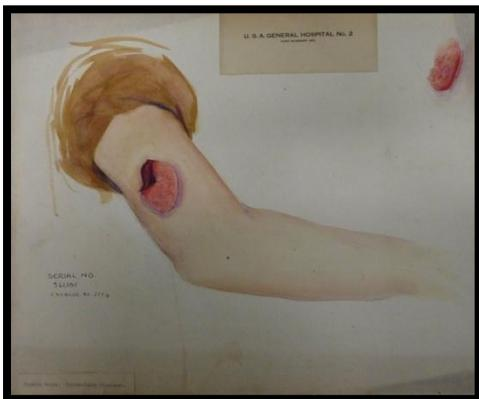

00007: Result of Carrel-Dakin Treatment, Serial No. 1285101, Catalog No. 2135



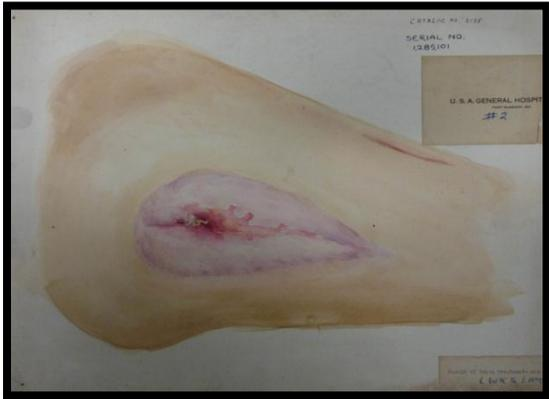

00008: Gunshot Wound, Subluxation of Tibia, Serial No. 3108691, Catalog No. 2140



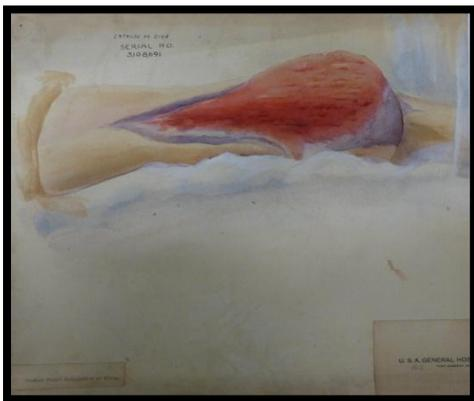

00009: Mustard Gas Burn, Site of Old Scar, Recrudescent Eczema, Serial No. 1828258, Catalog No. 2141

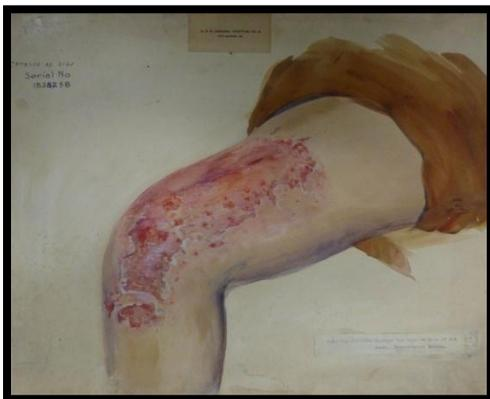

00010: GSW of Chest and Arms, Serial No. 1316416, Catalog No. 2142



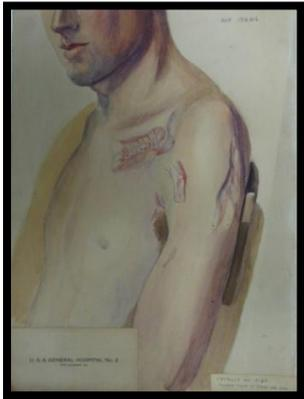

00011: Extensive Wound Involving Head and Neck of Femur, Serial No. 1285101, Catalog No. 2143

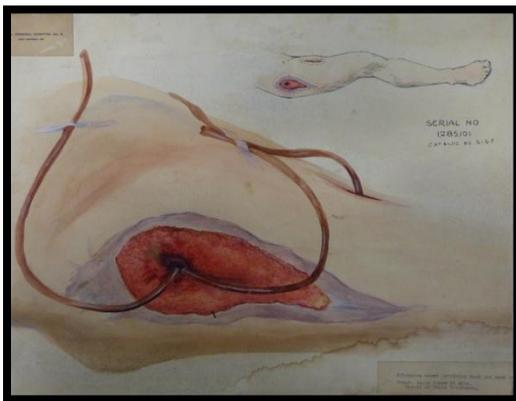

00012: Spinal Cord, Path. No. 504, Aut. No. 170, Catalog No. 2170





00013: Spinal Cord, Path. No. 504, Aut. No. 170, Catalog No. 2171



00014: Gunshot Wound of Ear, Serial No. 263552, Catalog No. 2173



00015: Gunshot Wound of Ear, Serial No. 2407264, Catalog No. 2174





00016: Gunshot Wound of Ear, Serial No. 2407264, Catalog No. 2175





**Box 007: Handforth, Hier, Meyer, Moncure, More, O'Brien and Owens**

**Illustrations by T.S. Handforth:**

00001: Specimen No. 29625, Head of Femur

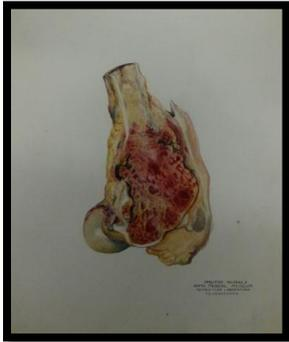

00002: Specimen No. 4081, Lung



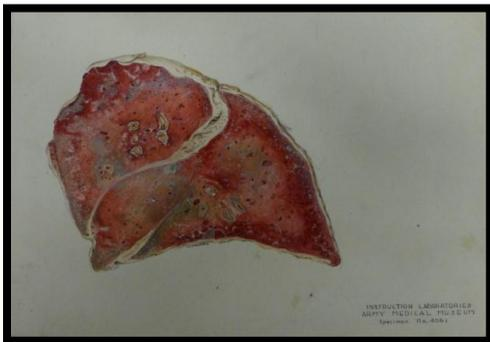

**Illustrations by R.K. Hier:**

00003: Pulmonary Tuberculosis, Pvt. Mike Kostinshak, Autopsy 58, 6/26/18 (3 copies)





00004: Pleuritis, Pvt. Clyde L. Murphy, Autopsy 57, 6/24/18



00005: Lung Specimen No. 2710



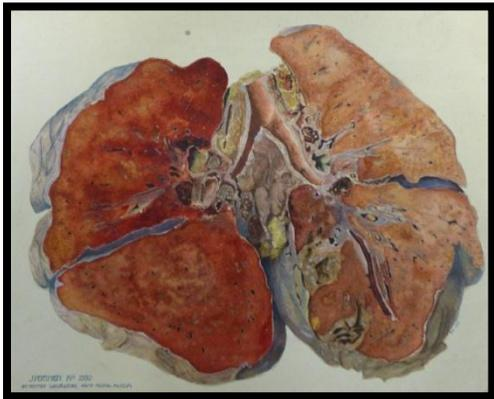

**Illustrations by A.W. Meyer:**

00006: Specimen No. 4077, Unlabeled (Lungs)



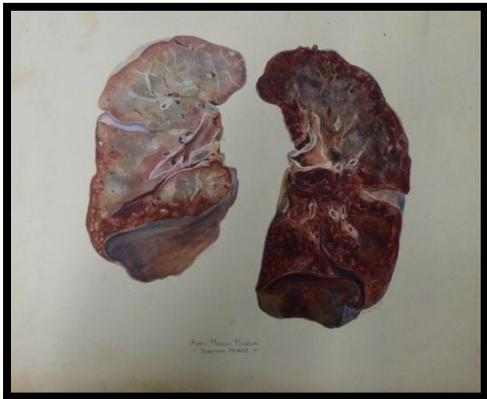

00007: Kidney-White Infarcts, Med School of South Carolina, Dept. of Pathology, Specimen No. 135



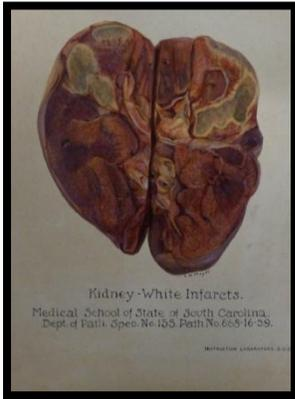

**Illustrations by E.C. Moncure:**

00008: Actinomycosis, Incision Shows Underlying Granulating Tissue, Col. SD Boak, Walter Reed Hosp



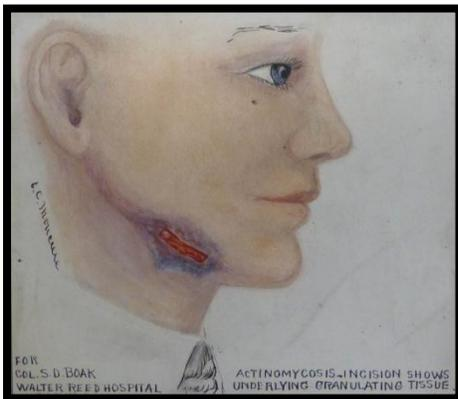

00009: Facial Wound, for Col. SD Boak, Walter Reed Hospital





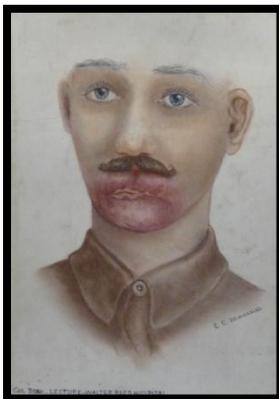

00010: Novocaine Poisoning, Draw for Col. SD Boak, Chief of Dental Department, Walter Reed Hospital

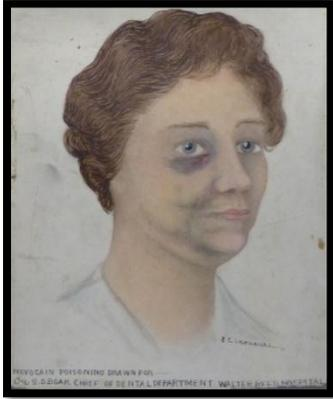

**Illustrations by Herman More:**

00011: Specimen No. 4081, Liver



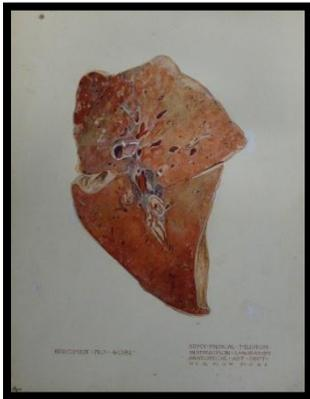

00012: Specimen No. 2702, Liver



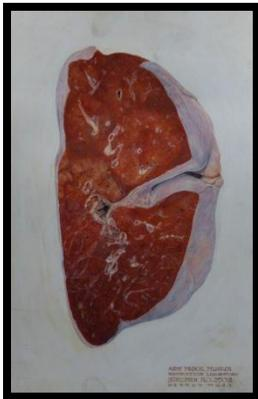

**Illustrations by Inez Demonet O'Brien:**

00013: Facial Reconstruction Surgery, Pvt. J.R.; Operation 4/9/19



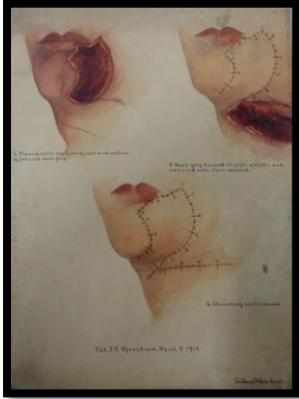

00014: Facial Reconstruction Surgery, Pvt. H.H.; Wounded 10/4/18; Operation 4/11/19

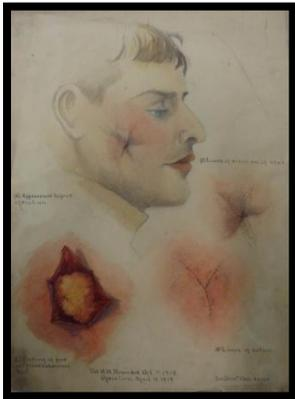

00015: Facial Reconstruction Surgery, Pvt. E.E.; Operation 4/30/19





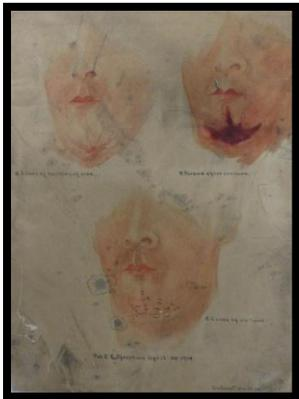

00016: Facial Reconstruction Surgery, Pvt. J.K.; Operation 5/2/19



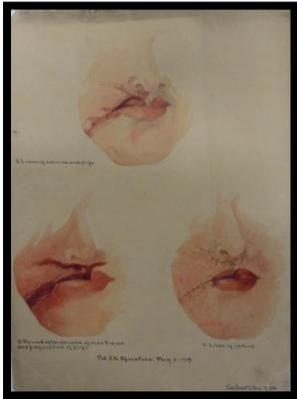

00017: Facial Reconstruction Surgery, Pvt. M.I.; Operation 5/14/19



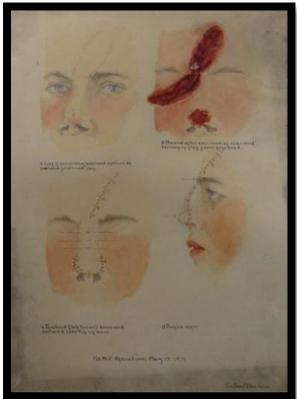

**Illustrations by Owens in Box 007:**

00018: Mustard Gas Contact, Pvt. John Whitten, DOI: 10/5/18





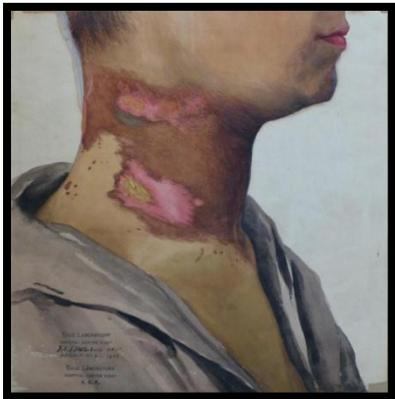

00019: Mustard Burns, Contact of Scrotum and Penis, Pvt. Frank Burma, AEF, 10/10/18



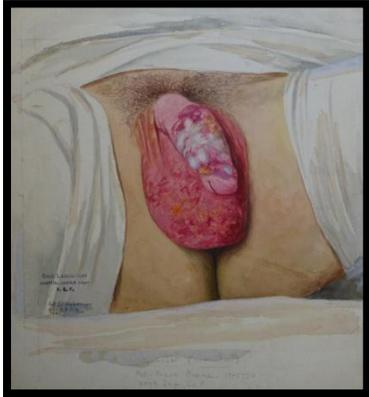

00020: Mustard Contact Burns of Scrotum and Penis, Pvt. Hugh Hammill, AEF, Paris, 10/11/18



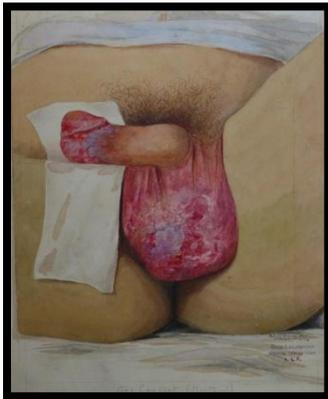

00021: Postmortem Gangrene in Back and Muscle Tissue of Amputated Stump, Pvt. Elmer Stamer, AEF, Paris, 10/23/18

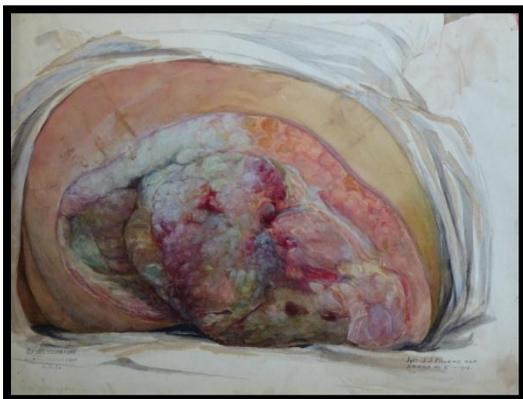

00022: Teratoma, Metastasis in Liver, Autopsy 56, 6/20/18, #1379

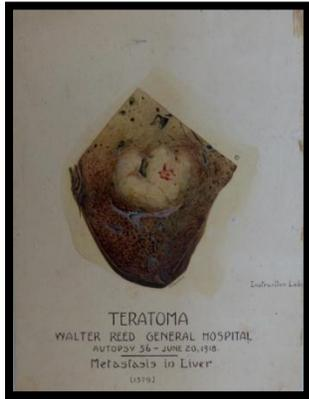

00023: Teratoma, Large Metastasis in Liver, Autopsy 56, 6/20/18, #1380



00024a: Teratoma, Small Metastasis in Liver, Autopsy 56, 6/20/18, #1381

00024b: Teratoma, Part of Tumor Mass Deep in Abdomen and Connected w/ 1382 and 1439, Autopsy 56, #1427

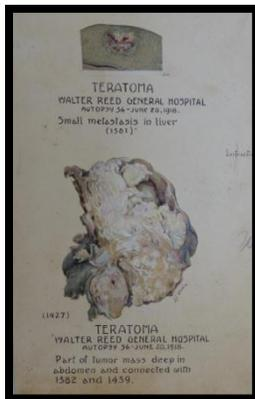

00025: Teratoma, Tumor Mass Lying on Dorsal Aorta, Autopsy 56, 6/20/18, #1382



00026: Teratoma, Growth in Omentum Section, Autopsy 56, 6/20/18, #1428

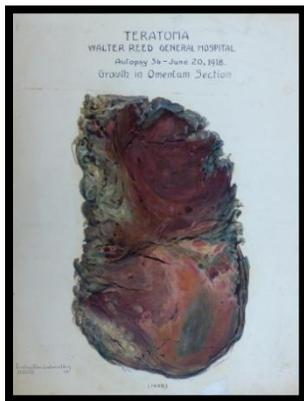

00027: Teratoma, Another Portion of Tumor Mass, Autopsy 56, 6/20/18, #1439

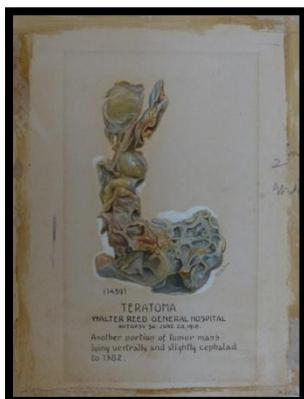

00028: Tuberculosis, Gaseous Pneumonic Phthisis, Right Middle Lobe, Autopsy 61, 7/17/18, #1440



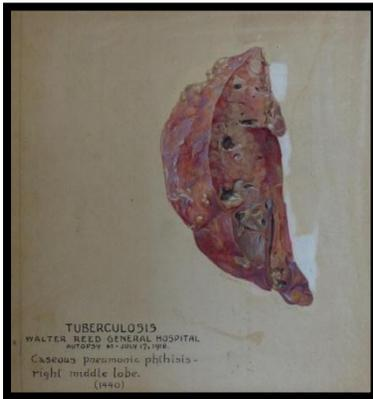

00029: Tuberculosis, Anterior Border of Left Upper Lobe, Autopsy 61, 7/17/18, #1441

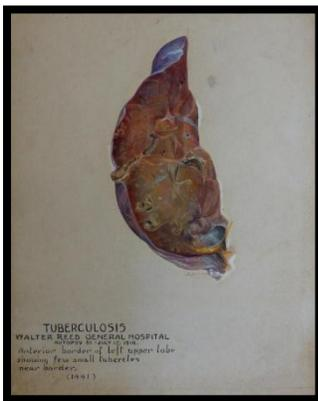

00030: Gangrene of the Appendix, Sgt. Louis J. Wilmotte, Autopsy 64, 8/13/18, #1483

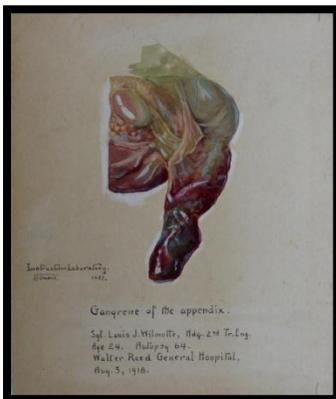

00031: Liver, Penetrating Wound



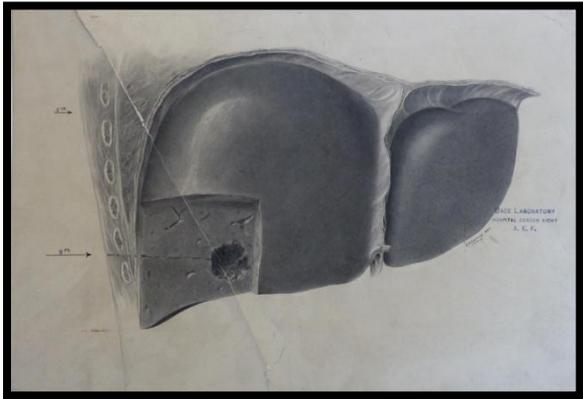

00032: Calf Traction, 1918

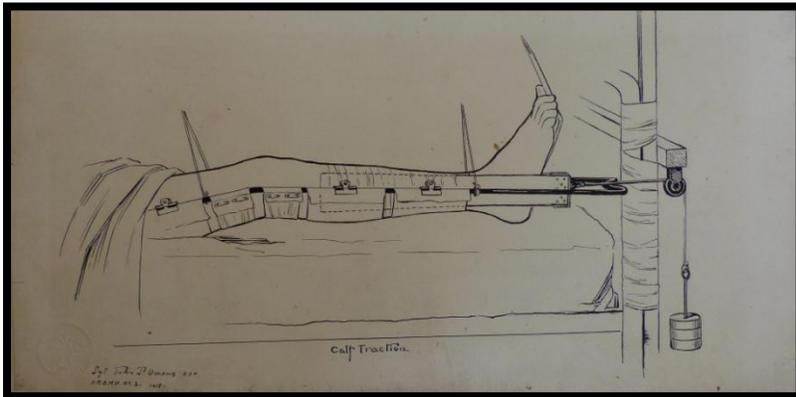

00033: FCC Femur Mille 1/3, Pvt. Sidney J. Mothis, 11/29/18

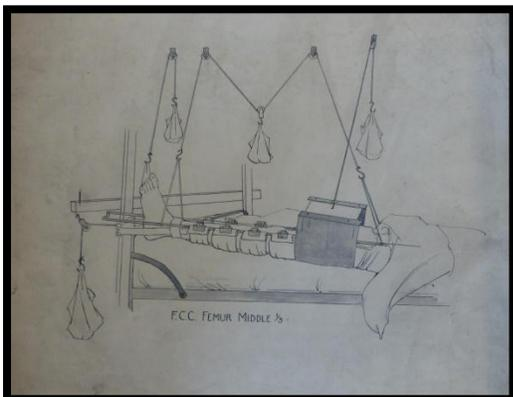

00034: Stienman Pin



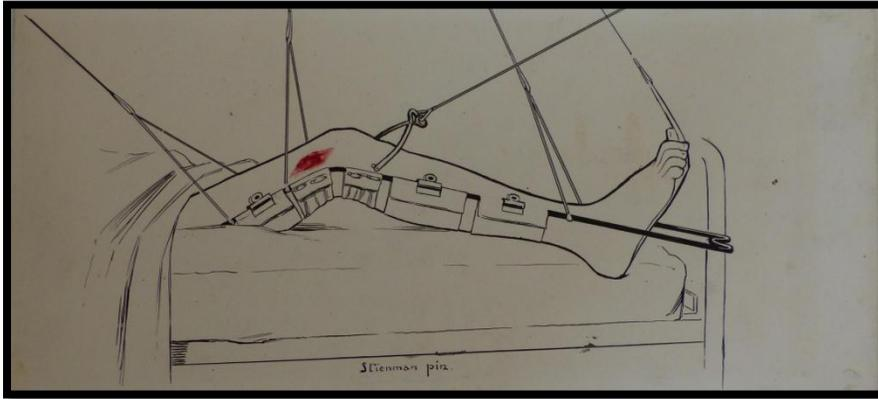

00035: Ice Tongs

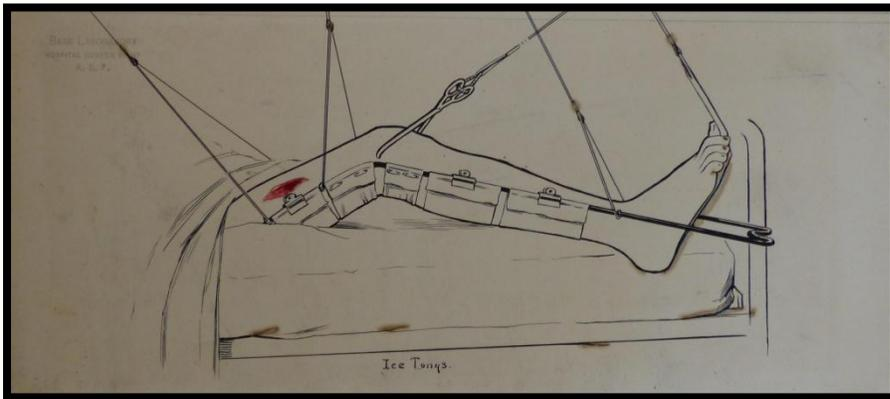

00036: Traction Treatment for Fractured Humerus, 1919 [1 of 3]





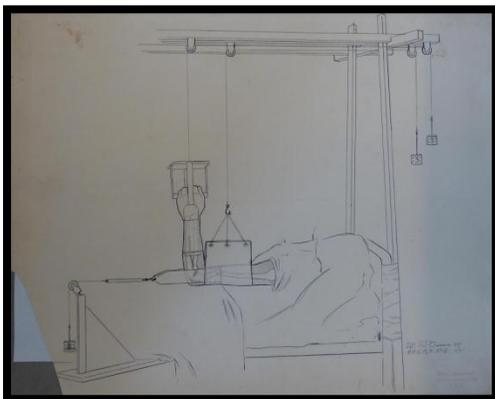

00037: Traction Treatment for Fractured Humerus, 1919 [2 of 3]



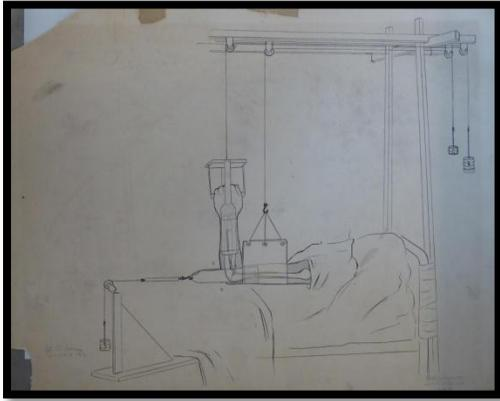

00038: Traction Treatment for Fractured Humerus, 1919 [3 of 3]

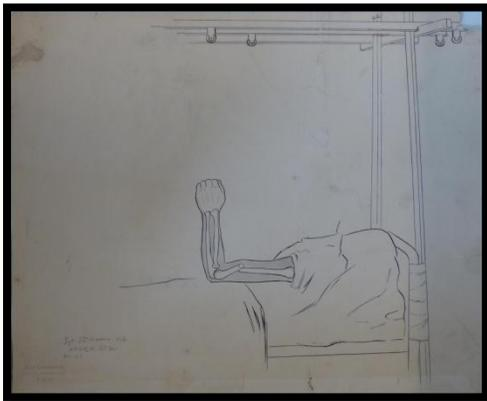

00039: Treatment for Fractured Femur, 1918





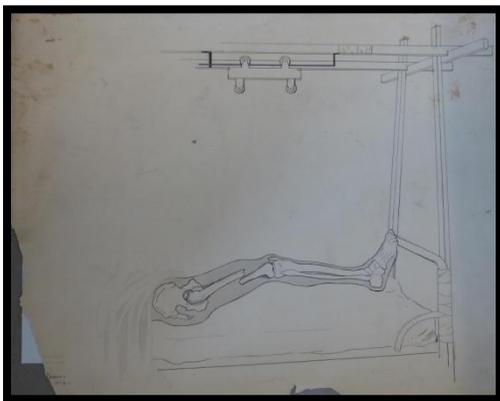

00040: Tightly Drawn Bandage, Femur Treatment, 1/15/19



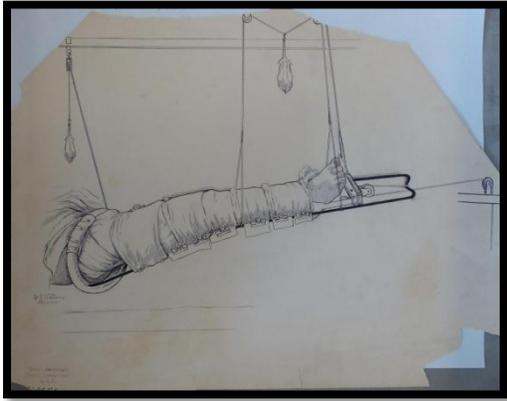

**Box 008: Sgt. JI. Owens**

00001: High Explosive Shell Wound of Face, 12/18/18, # 78-1337



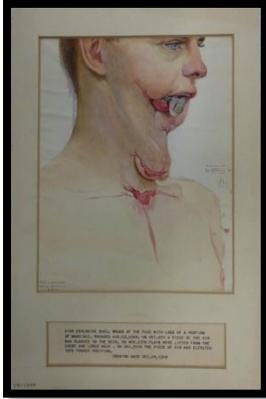

00002: High Explosive Shell Wound of Face, 12/18/18, # 78-1338

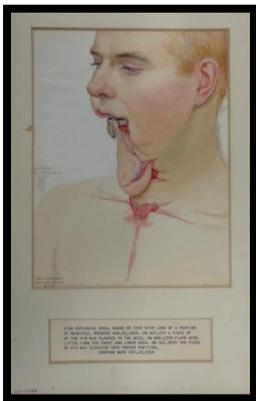

00003: High Explosive Shell Wound of Face, 1/24/19, # 78-1339





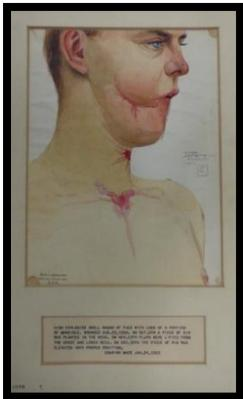

00004: High Explosive Shell Wound of Face, 1/24/19, # 78-1340



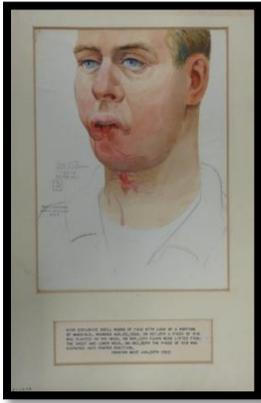

00005: Gasoline Burns, 4/22/18

00006: Fractured Femur and Steinman Pin, 11/18





00007: Fractured Tibia and Fibula, and Sinclair Skate, Antoine Cathary and Willard Rice, 1917-18



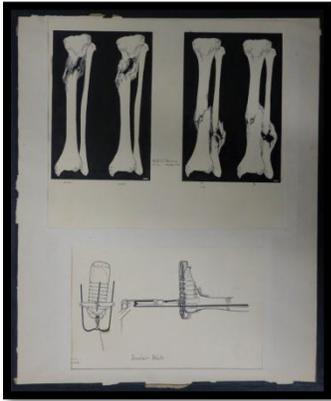

00008: Left Foot Showing Gangrene Following Trench Foot, Arthur McArthur, 11/29/18

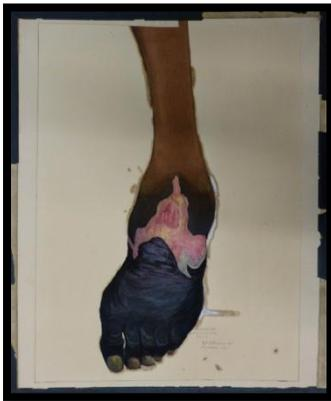

00009: Cast of Trachea and Bronchi Coughed Up 8 Hours Before Death, Walter J. Fornier, 10/11/18

00010: F.C.C. Femur Lower 1/3 Without Over Ride, Pvt. Julius Robbins, 11/29/18



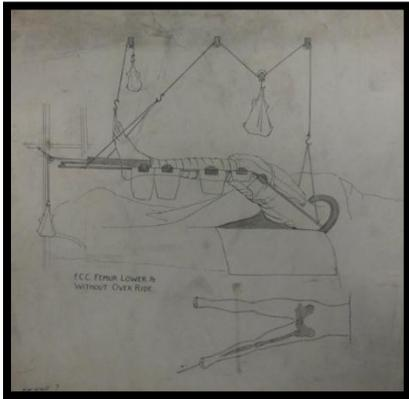

00011: Illustrated Apparatus for Treatment of Fracture of Femur, 1/20/19

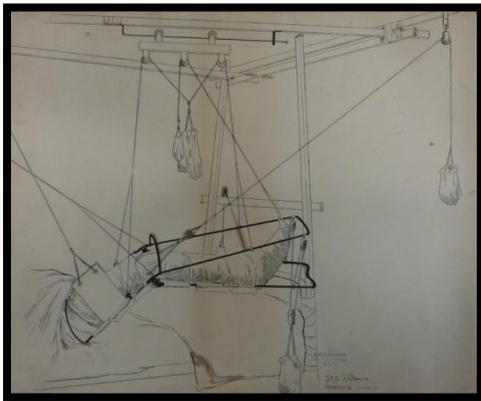

00012: Fractured Tibia and Fibula, #4354, 3323, 2031, 2001, Boyer, (1919)





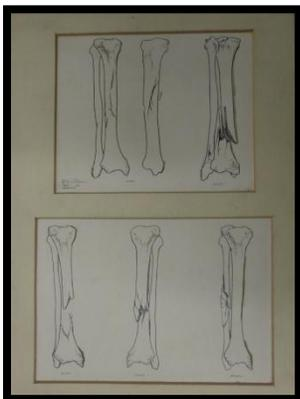

00013: Fractured Tibia and Fibula, #47-B, 3706, 3824, 3822, 4688, 142-D (1919)



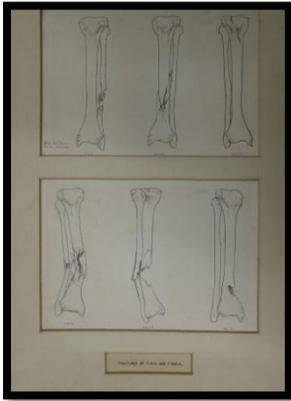

00014: Gangrene of Hand Following Ligation of Subclavian Artery After Shell Wound, 11/16-22/18



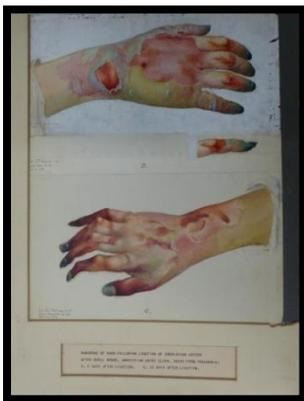

00015: Gunshot Wound of Left Thigh, 11/26/18





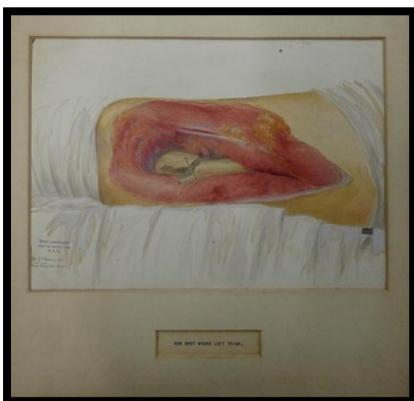

00016: Creosote Burns, Sgt. Thomas S. Davis, 10/4/18



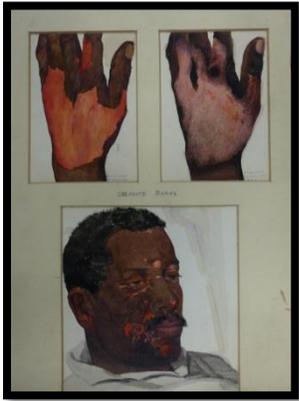

00017: Gangrene Following Trench Foot, Arthur McArthur, 11/29/18



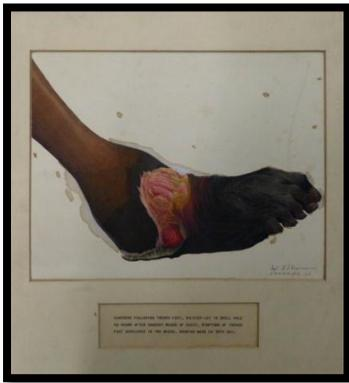

00018: Mustard Gas Burn, Pvt. ????, 10/9/18

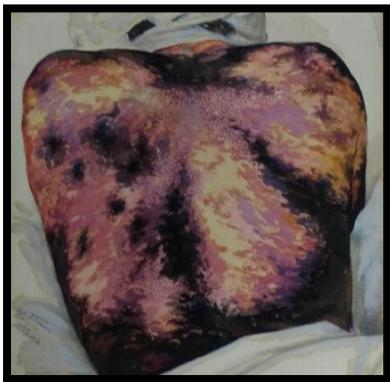

## **Box 009: E.S. Perry [1 of 2]**

Note: the illustrations in Box 009 and 010 include two separate groups of images. Items 0001-0065 are predominantly images of surgeries involving head injuries. Items 0066-0185 are predominantly images of surgeries involving nerve repair. In each group, some illustrations include information about the surgical cases; other illustrations only list the name of the patient and the date of the surgery because no additional information about the case was included in the original. Due to the large number of images in these boxes, only a representative sample of the images is provided in the finding aid below.

00001: Fibrous Tumor Removed From Right Parietal Lobe, Catalog No. 434



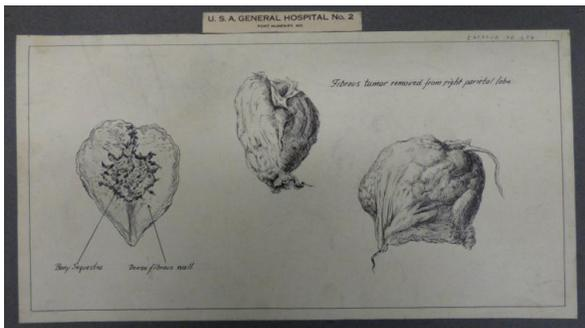

00002: Depressed Skull Fracture, Right Occipital, Audley Morrow, I, 5/16/19

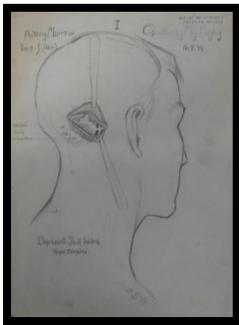

00003: Audley Morrow, III, 5/16/19

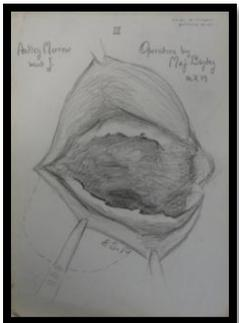

00004: Audley Morrow, IV, 5/16/19



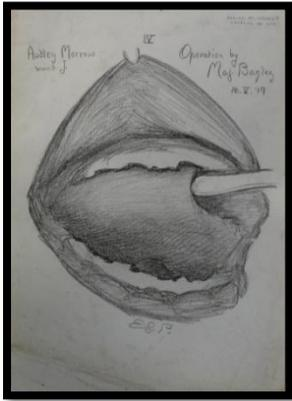

00005: 2<sup>nd</sup> Stage Operation, Audley Morrow, I, 8/20/19



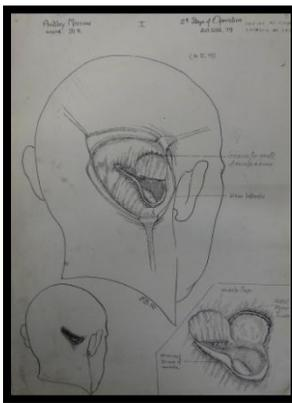

00006: 2<sup>nd</sup> Stage Operation, Audley Morrow, II, 8/20/19

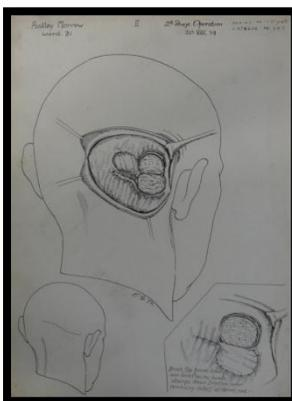

00007: X-ray, Albert R. Coppeck, 5/21/19



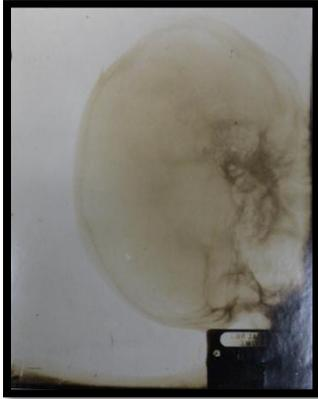

00008: Sketch, Albert R. Coppeck, 6/2/19

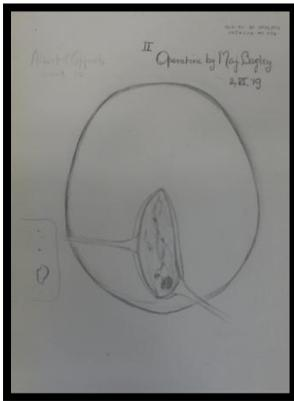

00009: Defect of Skull and Osteoperiostial Graft, Albert Coppeck, 6/30/19





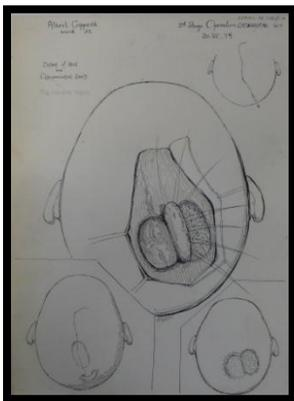

00010: Defect of Skull and Left Parietal Bone, Tony Disandro, I, 6/4/19



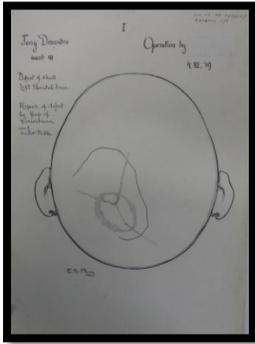

00011: Tony Disandro, II, 6/4/19

00012: Tony Disandro, III, 6/4/19

00013: Removal of Sequestrum, Lt. Occipital, David Fennessy, 6/5/19

00014: Right Parietal, Ozro Studebaker, 6/5/19

00015: Excision of Scar, Ozro Studebaker, 7/7/19

00016: Operation I, Roy Lithgow, 6/7/19

00017: Scalp Plastic, Howard Carter, I, 6/9/19

00018: Scalp Plastic, Howard Carter, II, 6/9/19

00019: Scalp Plastic, Howard Carter, III, 6/9/19

00020: Joseph Bulgheroni [sic], I, 6/11/19

00021: Joseph Bulgaroni, II, 6/11/19

00022: Joseph Bulgaroni, III, 6/11/19

00023: Defect of Skull and Cranioplasty, Joseph Bulgerhoni [sic], 2<sup>nd</sup> Stage Operation, 7/15/19

00024: Left Temporal Region of Skull, David Schmidt, I, 6/13/19

00025: Left Temporal Region of Skull, David Schmidt, II, 6/13/19

00026: Cpl. Alexander Lee, I, 6/18/19

00027: Cpl. Alexander Lee, II, 6/18/19

00028: Paul Hartley, II, 6/19/19

00029: Paul Hartley, III, 6/19/19

00030: Operation II, Wesley C. Bartlett, 6/23/19

00031: Wesley C. Bartlett, VI, 6/23/19

00032: James Pennell, 6/23/19

00033: Scalp Plastic in Right Parietal Region, Excision of Scar, Ernest Schneider, I, 6/26/19

00034: Bony Living Sequestrum, Cut in Two, Ernest Schneider, II, 6/26/19

00035: Osteoperiostial Graft, Ernest Schneider, I, 7/9/19

00036: Osteoperiostial Graft, Ernest Schneider, II, 7/9/19

00037: Defect of Skull, Osteoperiostial Graft, Geo. F. Schwartz, 6/27/19

00038: Defect of Skull, Harry F. Taylor, I, 6/28/19



- 00039: Area of Cortical Exploration with Blunt Instrument, Harry F. Taylor, II, 6/28/19
- 00040: Defect of Skull in Right Parietal Region, Harry Taylor, I, 7/25/19
- 00041: Harry Taylor, II, 7/25/19
- 00042: Dominick Bisiccio, I, 7/3/19
- 00043: Defect of Skull, Paul B. Bralton, I, 7/3/19
- 00044: Paul B. Bralton, II, 7/3/19
- 00045: Defect of Skull, Lloyd Hale, I, 7/7/19
- 00046: Two Silver Clips at Most Likely Point, Lloyd Hale, II, 7/7/19
- 00047: Lloyd Hale, A-B-C, 8/11/19
- 00048: Lloyd Hale, II, 8/11/19
- 00049: 2<sup>nd</sup> Stage Operation, Howard Carter, I, 7/8/19
- 00050: 2<sup>nd</sup> Stage Operation, Howard Carter, II, 7/8/19
- 00051: Scalp Plastic and Osteoperiostial Graft, William A. George, I, 7/22/19
- 00052: William A. George, II, 7/22/19
- 00053: William A. George, III, 7/22/19
- 00054: William A. George, IV-V, 7/22/19
- 00055: William A. George, VI, 7/22/19
- 00056: Sinus With Foreign Body, Paul J. Gieska, 7/3/19
- 00057: Alex Lee, 3<sup>rd</sup> Stage Operation, 8/29/19
- 00058: Defect of Skull, Osteoperiostial Graft, Meredith Dunkerly, 8/22/19
- 00059: Meredith Dunkerly, II, 8/22/19
- 00060: Defect of Skull in Right Frontal Region, Roy Radford, I, 2<sup>nd</sup> Stage, 9/9/19
- 00061: Roy Radford, II, 2<sup>nd</sup> Stage, 9/16/19
- 00062: Roy Radford, III, 2<sup>nd</sup> Stage, 9/16/19
- 00063: Roy Radford, IV, 2<sup>nd</sup> Stage, 9/16/19
- 00064: Roy Radford, V, 2<sup>nd</sup> Stage, 9/16/19
- 00065: Roy Radford, VI, 2<sup>nd</sup> Stage, 9/16/19

Note: Items 0066-0185 are predominantly images of surgeries involving nerve repair.

00066: Ulnar Nerve Caught in Scar, Harold Jenson, I, 3/28/19 (Color)





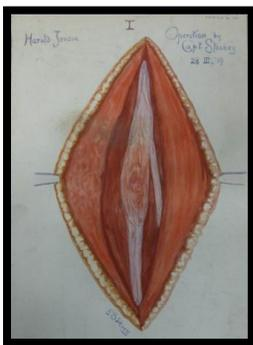

00067: Separation of Both Branches of Ulnar Nerve, Harold Jenson, II, 3/28/19 (Color)



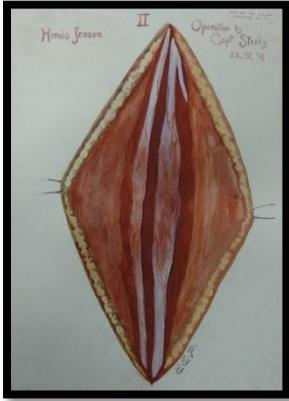

00068: Separation of Fibers of the Supinator Brevis, Herman Weiser, I, 3/29/19

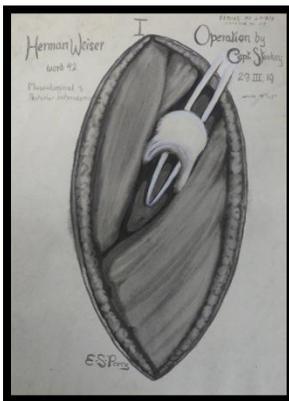

00069: Bulbous Enlargement on Posterior Interosseus, Herman Weiser, 3/29/19

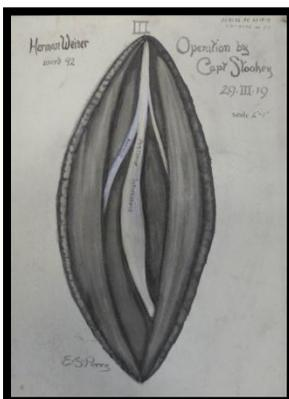

00070: Central Stumps of Median, Ulnar and Internal Cutaneous, Henry Bisner, I, 4/2/19



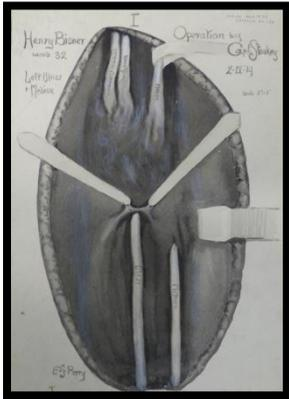

00071: Dissection of the Central and Distal Stumps of the Median Nerve, Henry Bisner, II, 4/2/19

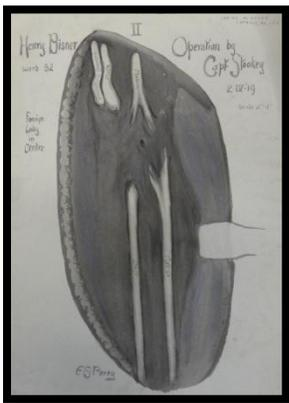

00072: Dissection of the Distal Stump, Henry Bisner, III, 4/2/19

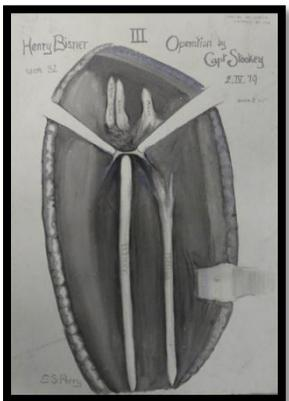

00073: Union of Distal Ulnar Stump, Henry Bisner, IV, 4/2/19



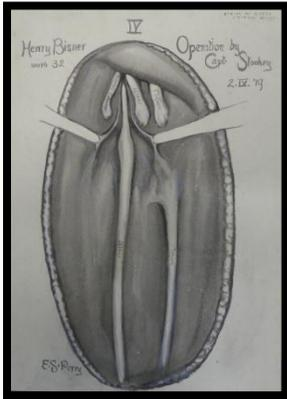

00074: Multiple Grafts Bridging Defect in Median Nerve, Henry Bisner, V, 4/2/19



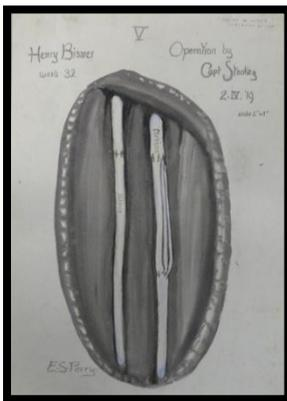

00075: Median Nerve Severed, Chas. Gustofson, I, 4/4/19





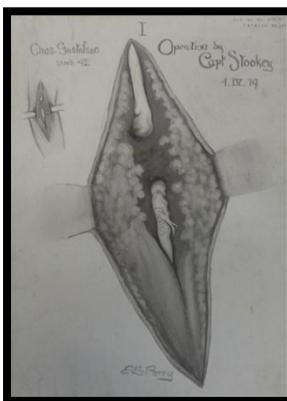

- 00076: Median and Ulnar Nerves, Chas. Gustofson, II, 4/4/19
- 00077: Chas. Gustofson, I, 4/4/19
- 00078: Chas. Gustofson, II, 4/4/19
- 00079: Chas. Gustofson, III, 4/4/19
- 00080: Sciatic Nerve Exposed Above and Below Scar, Robert Parker, I, 4/7/19
- 00081: Nerve Trunk Freed From Scar, Robert Parker, II, 4/7/19
- 00082: Two Divisions Separated, Scar and Destruction of Nerve, Robert Parker, III, 4/7/19
- 00083: Sciatic Nerve Exposed, Robert Parker, I, 4/7/19
- 00084: Two Divisions Separated, Robert Parker, III, 4/7/19
- 00085: End Sutures Having Been Accomplished of External Popliteal, Robert Parker, IV, 4/7/19
- 00086: Harry Anderson, I, 4/8/19
- 00087: Harry Anderson, IV, 4/8/19
- 00088: Musculo-Cutaneous Branch, Harry Anderson, V, 4/8/19
- 00089: Harry Anderson, VII, 4/8/19
- 00090: Preliminary Sutures, Ulnar and Median Nerves, Marcus Short, IV, 4/9/19
- 00091: Ulnar Nerve, John Holleran, I, 4/10/19
- 00092: Ends of Ulnar Nerve Held with Suture, John Holleran, IV, 4/10/19
- 00093: Sciatic Nerve Stem Caught in Dense Scar, Clayton Buchanan, I, 4/11/19
- 00094: Internal Popliteal and External are Separated, Clayton Buchanan, II, 4/11/19
- 00095: External Popliteal Sutured, Clayton Buchanan, III, 4/11/19
- 00096: Median and Ulnar Nerves Caught in Scar, Hyman Feingold, I, 4/11/19
- 00097: Both Median Ends Interlacing, Hyman Feingold, II, 4/11/19
- 00098: Median Nerve Being Freed, Hyman Feingold, III, 4/11/19
- 00099: Median and Ulnar Nerves, Hyman Feingold, IV, 4/11/19
- 00100: Ulnar Nerve is Shown Sutured, Hyman Feingold, V, 4/11/19
- 00101: Rene Klay, I, 4/15/19
- 00102: Rene Klay, II, 4/15/19
- 00103: Rene Klay, III, 4/15/19
- 00104: Rene Klay, IV, 4/15/19
- 00105: Rene Klay, V, 4/15/19
- 00106: Central Stump of Median Nerve, Willie S. Rudd, I, 4/16/19
- 00107: Distal End of Median Nerve is Being Freed, Willie S. Rudd, II, 4/16/19
- 00108: Both Ends Feed, Willie S. Rudd, III, 4/16/19



## **Box 010: E.S. Perry [2 of 2]**

Note: the illustrations in Box 009 and Box 010 include two separate series. Items 0001-0065 are predominantly images of surgeries involving head injuries. Items 0066-0185 are predominantly images of surgeries involving nerve repair. In each series, some illustrations include information about the surgical cases; other illustrations only list the name of the patient and the date of the surgery because no additional information about the case was included in the original.

- 00109: Nerve After End to End Suture, Willie S. Rudd, IV, 4/16/19
- 00110: Gluteus Maximus, Fibers Out Transversely, Elmer Raybon, I, 4/17/19
- 00111: Gluteus Maximus, Showing Central End of the Sciatic, Elmer Raybon, II, 4/17/19
- 00112: Intervening Scar Tissue Folded Down and Sutured, Elmer Raybon, III, 4/17/19
- 00113: Sciatic Trunk Sutured, Elmer Raybon, V, 4/17/19
- 00114: Proximal Extremity Entering Firm Scar Tissue Mass, Leonard Hill, I, 4/19/19
- 00115: Scar Tissue Film Divided Over Distal End, Leonard Hill, II, 4/19/19
- 00116: Liberation Completed, Leonard Hill, III, 4/19/19
- 00117: Nerve Retracted Forward Over Condyle, Leonard Hill, IV, 4/19/19
- 00118: Complete Interruption of Ulnar Nerve, Joe Kayzer, I, 4/21/19
- 00119: Proximal and Distal End With Absolutely No Intervening Tissue, Joe Kayzer, II, 4/21/19
- 00120: Partial Liberation of Ulnar Nerve, Joe Kayzer, III, 4/21/19
- 00121: Alex Scotch, I, 4/22/19
- 00122: Median Above Elbow, No Name, 4/22/19
- 00123: Posterior Communicator, No Name, 4/22/19
- 00124: Posterior Interosseus, Walter B. Wadsworth, 4/24/19
- 00125: Posterior Interosseus, Harvey Stevens, I, 4/24/19
- 00126: Harvey Stevens, II, 4/24/19
- 00127: Andy G. Vadala, I, 4/25/19
- 00128: Andy G. Vadala, II, 4/25/19
- 00129: Andy G. Vadala, III, 4/25/19
- 00130: Sciatic Nerve Exposed, Jos. Fleischman, I, 5/1/19
- 00131: Jos. Fleischman, II, 5/2/19
- 00132: External Popliteal Sutured, Jos. Fleischman, III, 5/2/19
- 00133: Distal End Caught in Scar Tissue Towards Internal Aspect of Leg, Eugene Hartley, I, 5/2/19
- 00134: Central End Buried in Scar Tissue, Eugene Hartley, II, 5/2/19
- 00135: Nerve Liberated, Eugene Harley, III, 5/2/19
- 00136: Gluteus Maximus Retracted Above Biceps Medially, Robert E. Clark, I, 5/5/19
- 00137: External and Internal Popliteal Have Been Separated, Robert E. Clark, II, 5/5/19
- 00138: External Popliteal Sutured End to End, Robert Clark, III, 5/5/19
- 00139: Nerve Ends Freed and United by Two Chromic Cat Gut Sutures, James A. Bullotti, I, 5/6/19



- 00140: James A. Bullotti, II, 5/6/19
- 00141: Right Popliteal External, Martin McDonough, I, 5/6/19
- 00142: Martin McDonough, III, 5/6/19
- 00143: Left Sciatic, George Burkhardt, I, 5/7/19
- 00144: George Burkhardt, II, 5/7/19
- 00145: Median Exposed Beneath Flexor Sublimis Digitorum, Joseph Kelly, I, 5.8.19
- 00146: Multiple Autogenous Grafts, Joseph Kelly, II, 5/8/19
- 00147: Proximal End Retracted, Musculospinal, Joseph Pepitone, III, 5/8/19
- 00148: After Complete End to End Suture, Joseph Pepitone, IV, 5/8/19
- 00149: Median Nerve in Ante-Cubital Fossa Surrounded by Scar, Bastino Vaccaro, 5/13/19
- 00150: Exposure of Right Sciatic by Retraction of Gluteal Fibres, John Ammel, I, 5/14/19
- 00151: Enlarged View of Upper Field, Fusiform Enlargement of Trunk and Bulb, John Ammel, II, 5/14/19
- 00152: Two Sections From Proximal Stump, Joe Kayzer, I, 5/19/19
- 00153: Proximal and Distal End Mobilized with 1cm Over-lapping, Joe Kayzer, II, 5/19/19
- 00154: Neuroma of Proximal Stump Exposed in Scar Tissue, Joe Kayzer, III, 5/19/19
- 00155: After Completion of End to End Suture, Joe Kayzer, IV, 5/19/19
- 00156: Sciatic Nerve Held in Scar Tissue Below Gluteus Maximus Muscle, Alva Pyles, I, 5/21/19
- 00157: Left Popliteal, Patrick Murphy, I, 5/22/19
- 00158: External Popliteal Feed and Separated From Internal, Patrick Murphy, III, 5/22/19
- 00159: External Popliteal Practically Destroyed, Patrick Murphy, IV, 5/22/19
- 00160: Internal Popliteal Freed and Injected, External Sutured, Patrick Murphy, V, 5/22/19
- 00161: External Popliteal Nerve Traversing Popliteal Space, Alphaeus Gastan, I, 5/27/19
- 00162: External Popliteal Nerve Has Been Liberated, Alphaeus Gastan, II, 5/27/19
- 00163: Central End of Nerve Dissected, Robert Carlin, I, 6/2/19
- 00164: Both Ends of Nerve Dissected, Robert Carlin, II, 6/2/19
- 00165: Liberation of Nerve, Robert Carlin, III, 6/2/19
- 00166: Both Ends of Nerve Caught in Scar Tissue Under Triceps, Elmore Sanderson, I, 6/13/19
- 00167: Ulnar Nerve Exposed Just Below Elbow, Owen J. Scally, I, 7/12/19
- 00168: Excision Approximately 4cm With End to End Suture, Owen J. Scally, II, 7/3/19
- 00169: Thos. Milligan, II, 7/8/19
- 00170: Thos. Milligan, III, 7/8/19
- 00171: Vincent Carey, I, 7/11/19
- 00172: Right Brachial Plexus, Robert Park, 7/15/19
- 00173: Old Scar Excised, Gluteus Maximus Split, William Esplin, 7/17/19
- 00174: Brachial Plexus, Farlin Carpenter, I, 7/24/19
- 00175: Farlin Carpenter, II, 7/24/19
- 00176: Farlin Carpenter, IV, 7/24/19
- 00177: John Busy, II, 7/25/19
- 00178: Joseph O'Neill, I, 7/26/19
- 00179: Joseph O'Neill, II, 7/26/19



00179: Joseph O'Neill, III, 7/26/19

00180: Median Nerve Exposed, Antonio Zouras, I, 7/28/19

00181: Both Nerve Ends Feed, Antonio Zouras, II, 7/28/19

00182: Distal End Feed Down to Elbow, Antonio Zouras, III, 7/28/19

00183: Right External Popliteal, Daniel McGeary, I, 7/31/19

00184: Daniel McGeary, III, 7/31/19

00185: Harvey Stevens, III, 9/24/1



**Box 011: F.E. Prior [1 of 3]**

00001: High Explosive Shell Wound, Gas Gangrene, Left Knee, Accession #2920



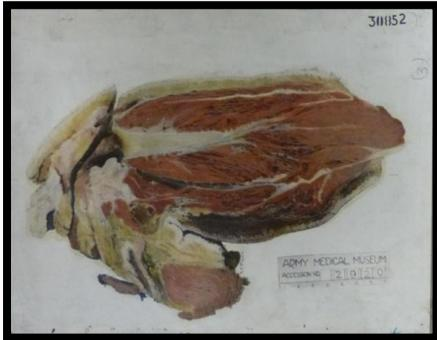

00002: Gunshot Wound Gas Gangrene, Right Leg, Accession #2936,

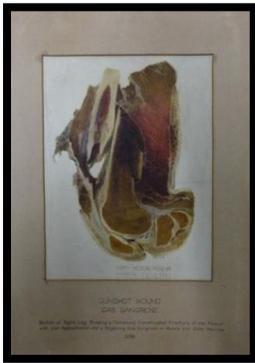

00003: High Explosive Wound, Left Leg, Accession #4706,





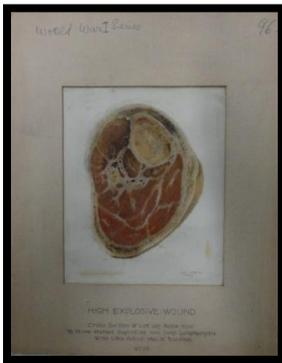

00004: High Explosive Shell Wound, Lacerating Shell Wound of Right Leg, CCF w/ Gangrene, #4707



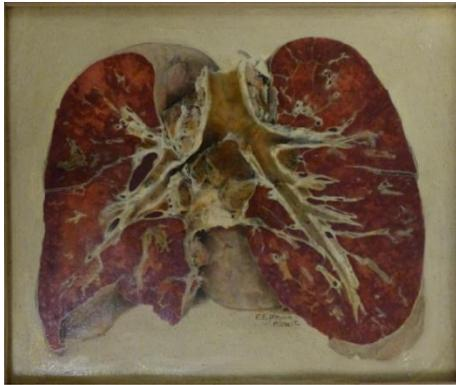

00005: Multiple High Explosive Wounds, Left Leg, Accession #4711

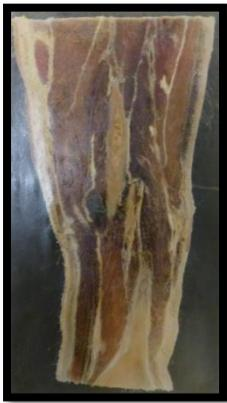

00006: Through and Through Bullet Wound, Debrided, Right Leg, Accession #4717





00007: Autopsy 123, Camp Meade, Lungs, Pulmonary Tuberculosis, Accession #6145,



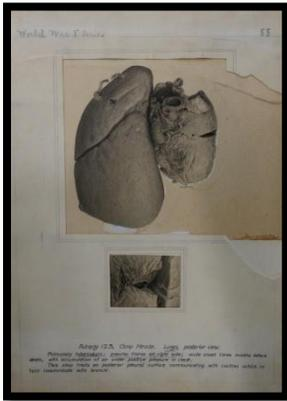

00008: Unlabeled, Accession #6951



00009: Influenza Zenkers Degeneration, Rectus Muscle Rupture, Accession # 6951

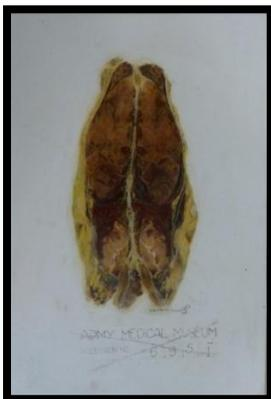

00010: Rt. Lung Showing a Terminal Broncho Pneumonia in a Soldier Aged 51, Accession # 12623



00011: Gas Poisoning, Lungs

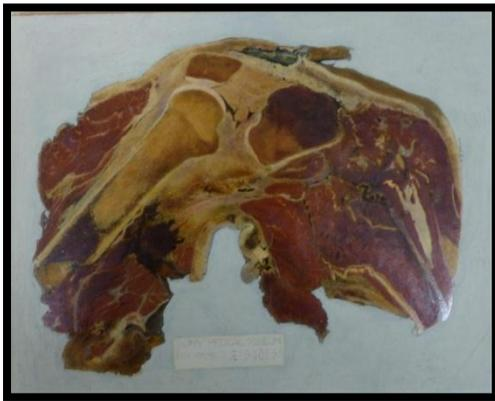

00012: Photomicrograph, Camp Meade Base Hospital, Autopsy #82

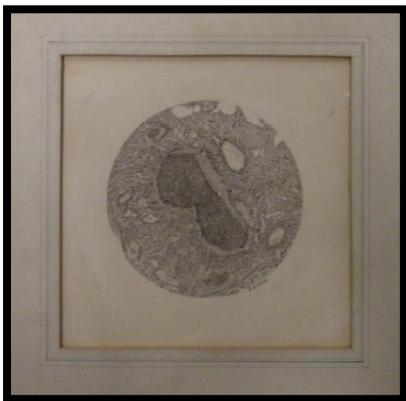

00013: Skin Flap Sewed Down and Amputation Complete



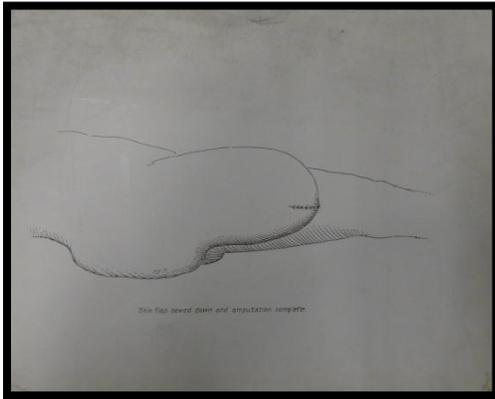

00014: Showing Line of Incision for Amputation in Middle Third of Thigh

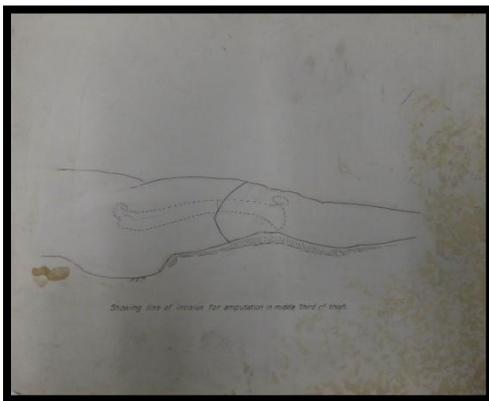

00015: Showing Fascia Flap Being Sutured Down Over Muscle Flap

00016: Sawing on Line of Cut Periosteum



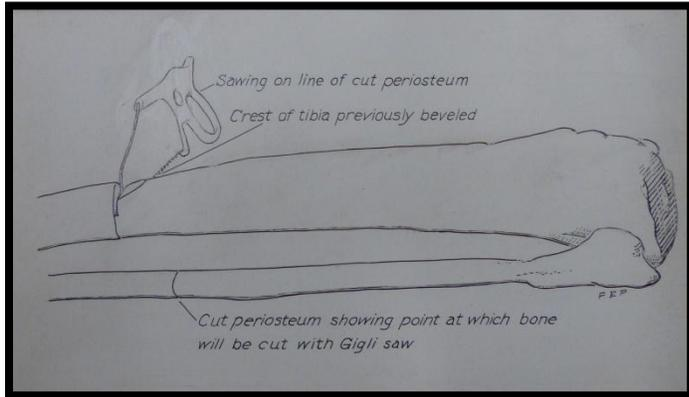

00017: After Removal of 1/4 Inch Cuff of Periosteum

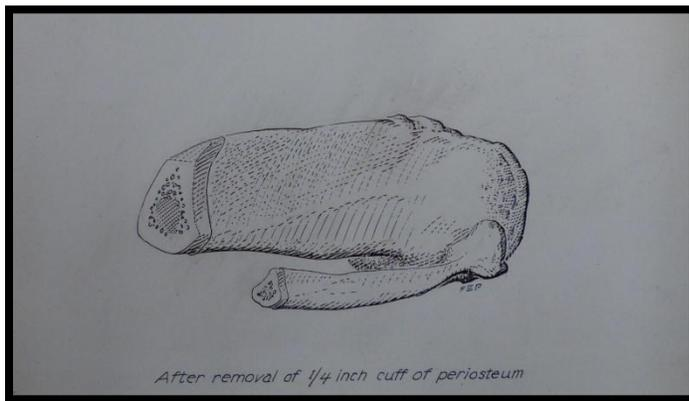

00018: Showing Muscle Flap Being Sewed Down

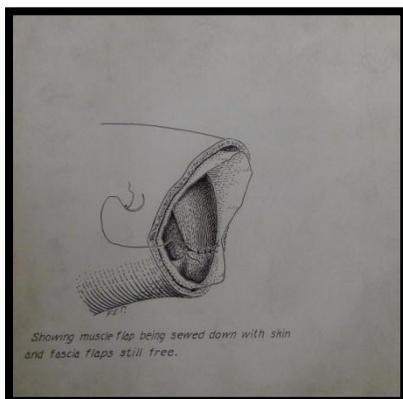

00019: Skin Flap Sewed Down and Amputation Complete



00020: Inguinal Lymph Node, Giant Cells From Zone of Granulation Tissue



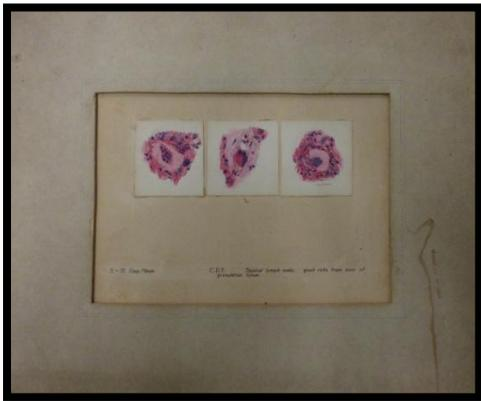

## Box 012: Prior [2 of 3]

00001: Inguinal Lymph Node, Fibrosis, Caseation, and Granulation, S-71



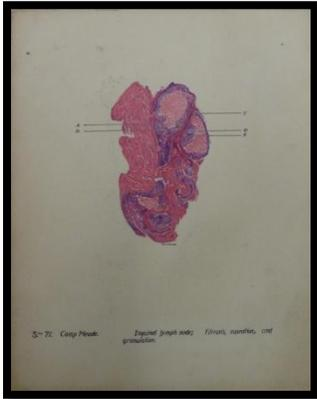

00002: Inguinal Lymph Node, Edge of Caseous Area and Zone of Granulation Tissue, S-71



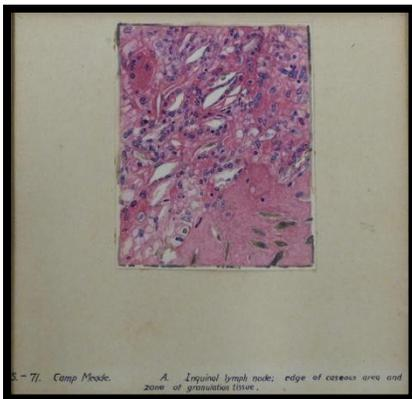

00003: Accession # 6140, Unlabeled [1 of 2]

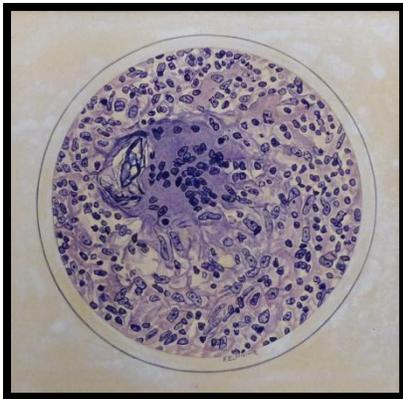

00004: Accession # 6140 Unlabeled [2 of 2]



00005: Inside of Heart



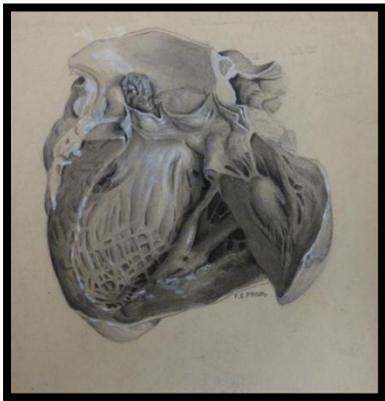

00006: Unlabeled Lung, Accession # 1547?





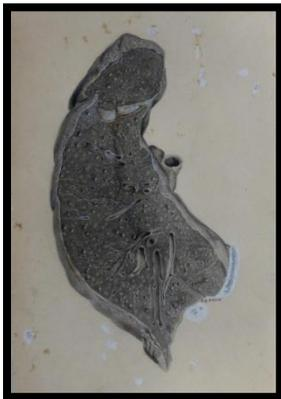

00007: Empyema Drawings (39 images—samples below), 5/8/26





**Box 013: Prior [3 of 3] (Oversized)**

00001: Kidney, Large Branching Stone Removed, Surgical #105, Camp Meade Base Hospital Laboratory



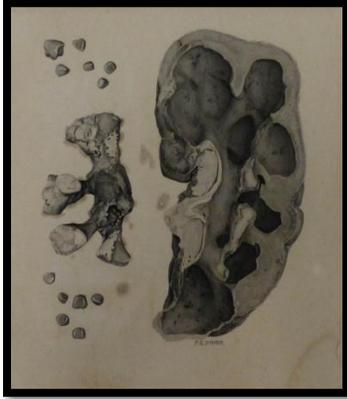

00002: Carcinoma of Intestine, Acc #1343

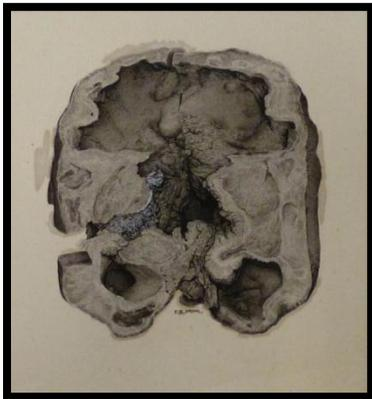

00003: Unidentified Surgical Procedure Involving Graft and Drain Implant, n.d. [1 of 2]

00004: Unidentified Surgical Procedure Involving Graft and Drain Implant, n.d. [2 of 2]



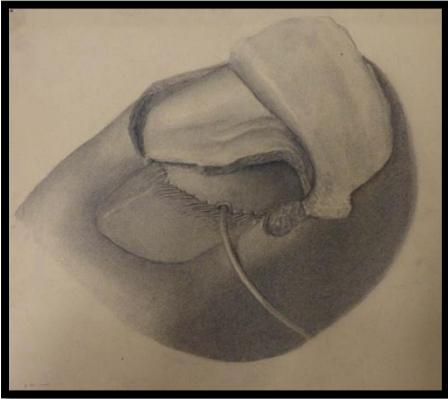

00005: Broncho Pneumonia Influenza, Hemorrhagic Type, Acc # 2696



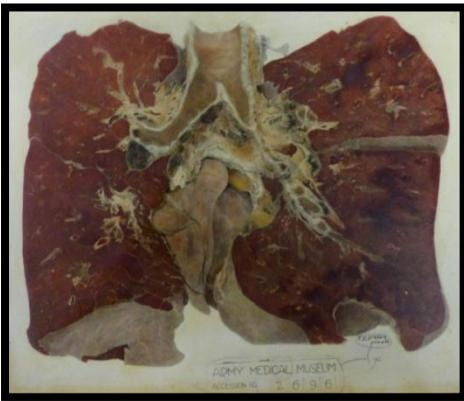

00006: Broncho Pneumonia Influenza, Lung, Acc # 2704





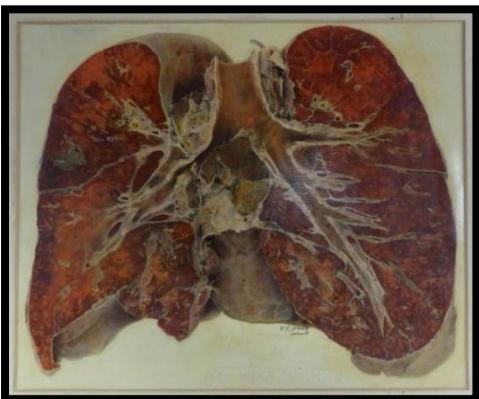

00007: High Explosive Wound, Gas Gangrene, Right Knee, Acc # 2908



00008: High Explosive Wound, Right Leg with a Compound Comminuted Fracture of Femur, Acc # 4707



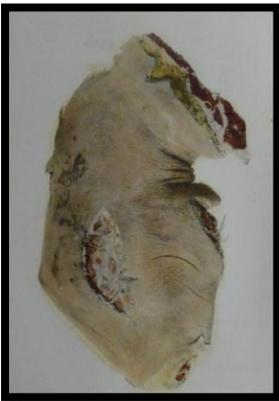

00009: Tuberculosis, Section of Right Lung Showing a Caseating Consolidation, Acc # 8470





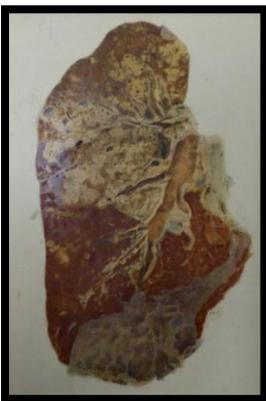

00010: Chronic Pulmonary Tuberculosis, Lungs and Trachea Sectioned, Acc # 9905



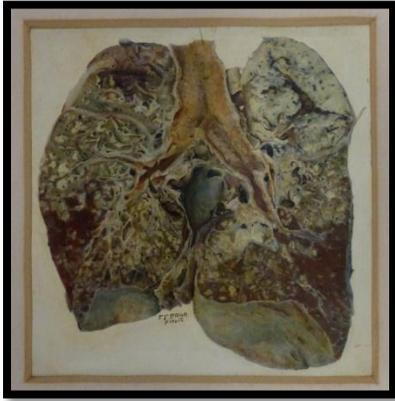

00011: Experimental Hemolytic Streptococcus Pneumonia, Pithecus Philippensis Geoff, Acc # 10392



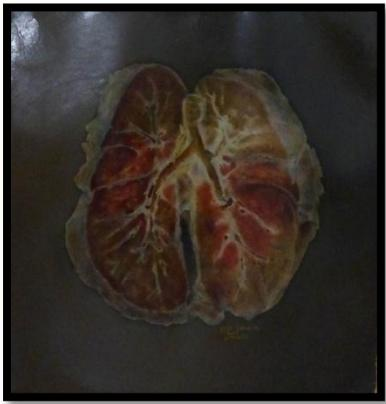

00012: Pneumonia, Both Lower Lobes, Acc #10396





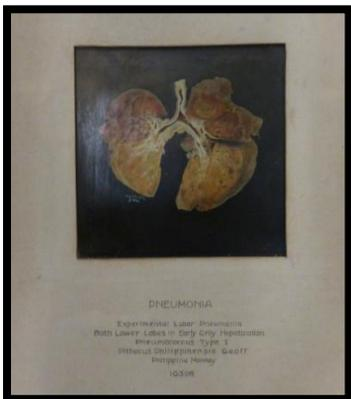

00013: GSW, Heart Showing a Gutter Wound of the Apex Caused by a 32 Caliber Bullet, Acc # 11523



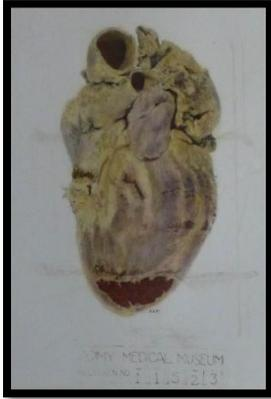

00014: Melanosarcoma Developing in Pigmented Mole, Acc #13102



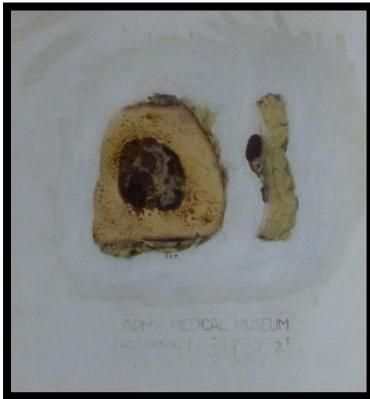

00015: Pulmonary Pneumonia, Midsection of Lung, Acc # 13127





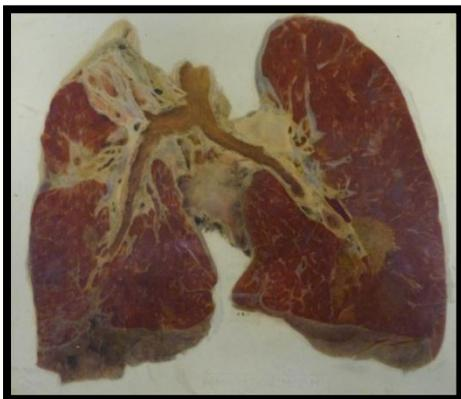

00016: Adenocarcinoma, Section of Liver, Acc # 13127



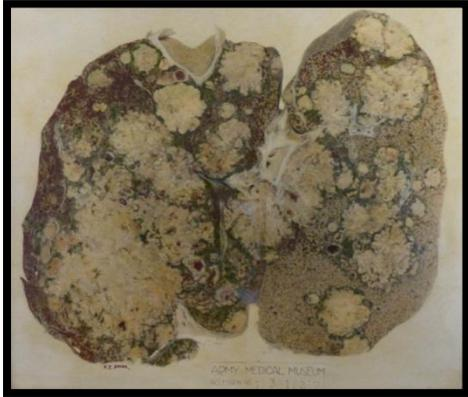

00017: Blastomycosis, Midsection of Both Lungs, Acc# 13282



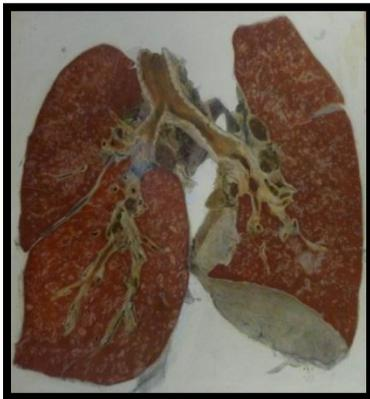

00018: Tuberculosis of Bone, Femur, Acc # 13450





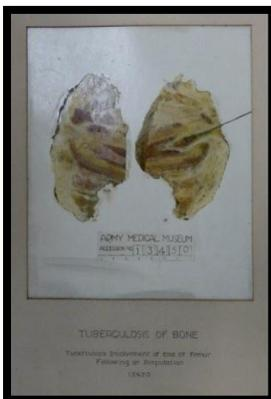

00019: Preaotic Lymphnodes, Metastasis From Operated Teratoma of Testicle, Acc # 17387 [Missing]

00020: Lympho Blastoma (Hodgkin's Disease), Metastases in Spleen, Acc # 17390

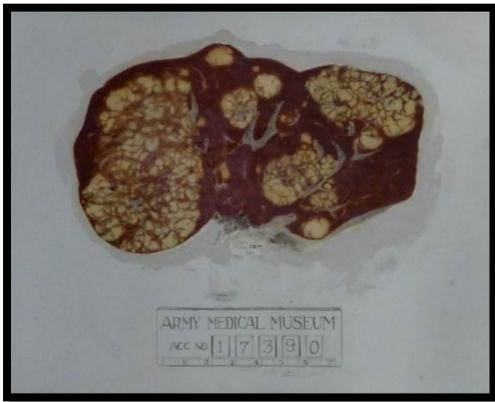

## **Box 014: Richardson [1 of 2]**

Note: Richardson completed these illustrations at USA General Hospital No. 2 at Fort McHenry, MD. They are part of a facial surgery series executed in 1919. Due to the large number of images in Box 014 and Box 015, only a representative sample is provided in the finding aid below.

00001: Lt. John M. Jacobs, Serial No. 6173, Sketch I: 4/23/19; Sketch II: 6/2/19



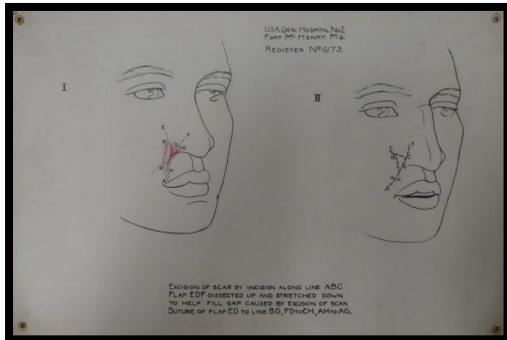

00002: Lt. Schenck, Serial No. 8856, Sketch I: 3/11/19; Sketch II: 5/1/19

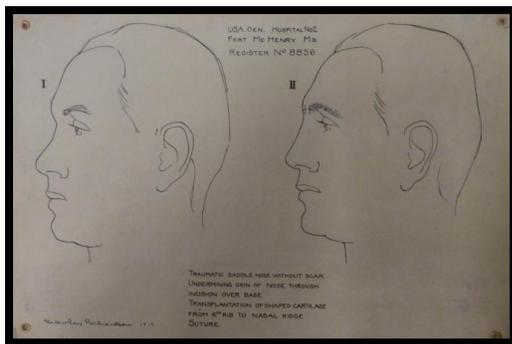

00003: Lt. Bryan Sotwe, Serial No. 12157, Sketch I: 5/3/19; Sketch II: 6/5/19

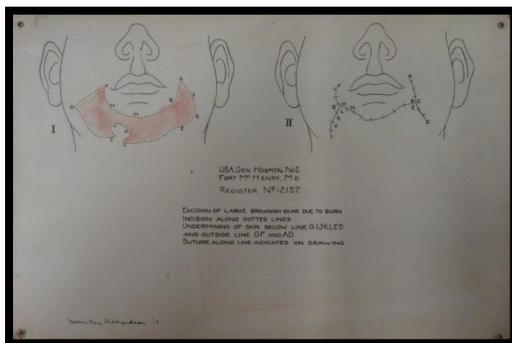

00004: Patrick Wade, Serial No. 13543, Sketch I: 4/25/19



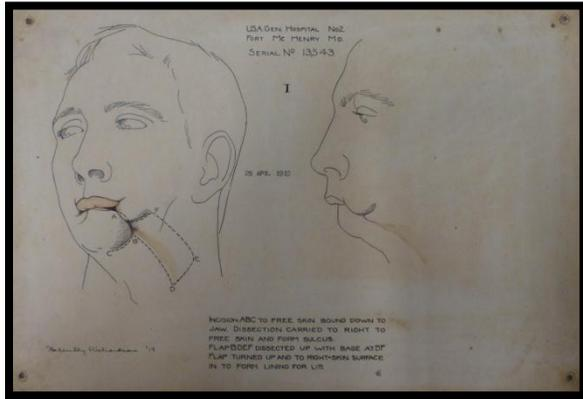

00005: Patrick Wade, Serial No. 13543, Sketch II: 8/19/19

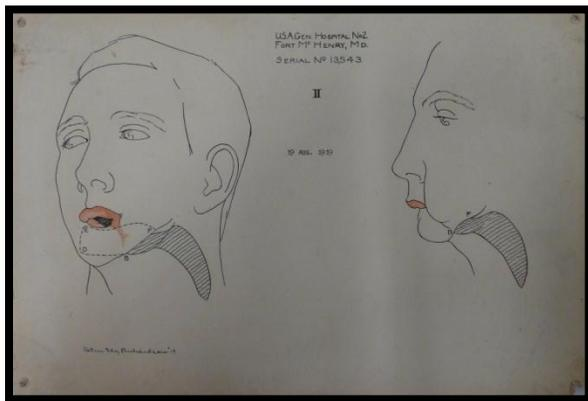

00006: George Yuigling, Serial No. 17911, Sketch I: 4/10/19

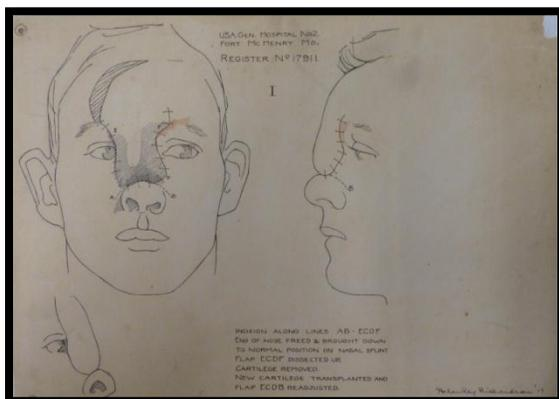

00007: George Yuigling, Serial No. 17911, Sketch II: 8/5/19



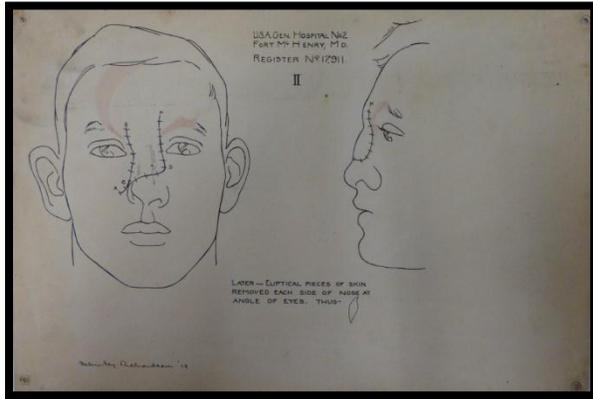

00008: Alfred Dube, Serial No. 24267, Sketch I: 2/13/19

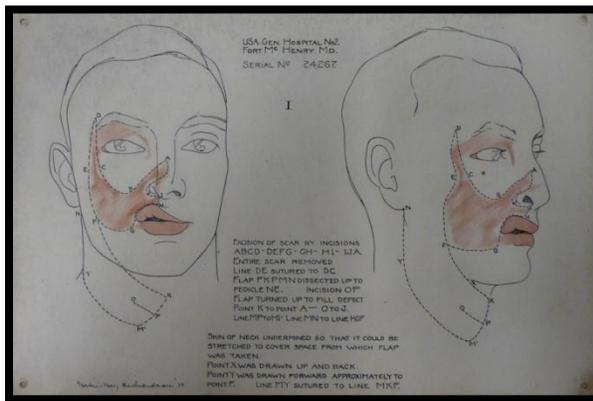

00009: Alfred Dube, Serial No. 24267, Sketch I: 7/2/19





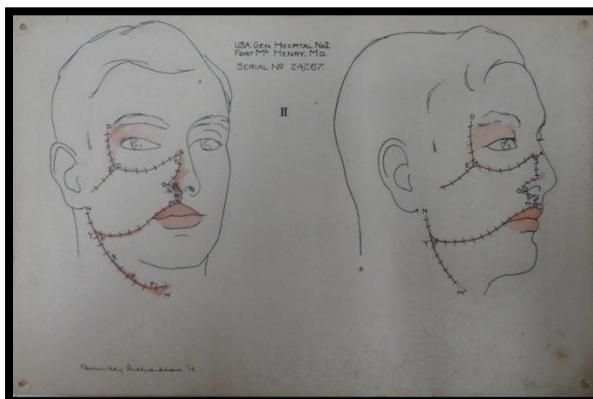

00010: Gottfried Thompson, Serial No. 51702, Sketch I: 6/19/19; Sketch II: 8/6/19



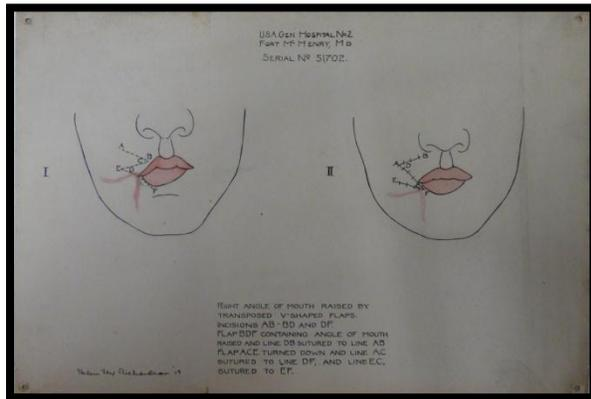

00011: Benjamin Kulczynski, Serial No. 57345, Sketch I: 6/19/19; Sketch II: 8/13/19

00012: Ellery Moody, Serial No. 68458, Sketch I: 3/17/19; Sketch II: 4/14/19

00013: Ellery Moody, Serial No. 68458, Sketch III: 8/18/19

00014: Charles Phillips, Serial No. 155548, Sketch I: 3/24/19

00015: Charles Phillips, Serial No. 155548, Sketch II: 6/7/19

00016: Charles Phillips, Serial No. 155548, Sketch III: 7/1/19; Sketch IV: 9/20/19

00017: Chester Armstrong, Serial No. 244462, Sketch I: 2/28/19; Sketch II: 5/6/19

00018: Dalton Woodward, Serial No. 547638, Sketch I: 3/4/19; Sketch II: 3/28/19

00019: Ezra Muse, Serial No. 553231, Sketch I: 6/24/19

00020: Fred Woodruff, Serial No. 1044337, Sketch I: 3/24/19; Sketch II: 4/8/19

00021: John Seaman, Serial No. 1211590, Sketch I: 5/8/19; Sketch II: 8/20/19

00022: James Kissock, Serial No. 1245139, Sketch I: 2/5/19

00023: James Kissock, Serial No. 1245139, Sketch II: 6/30/19

00024: James Kissock, Serial No. 1245139, Sketch III: 8/5/19

00025: John Ruel, Serial No. 1247898, Sketch I: 3/20/19; Sketch II: 4/10/19

00026: John Ruel, Serial No. 1247898, Sketch III: 4/26/19; Sketch IV: 8/11/19



## **Box 015: Richardson [2 of 2]**

00001: John Hiatt, Serial No. 1321861, Sketch I: 6/18/19  
00002: W. Wojciechowski, Serial No. 1683156, Sketch I: 2/13/19  
00003: W. Wojciechowski, Serial No. 1683156, Sketch II: 5/6/19  
00004: W. Wojciechowski, Serial No. 1683156, Sketch III: 5/31/19  
00005: Everett Cleveland, Serial No. 1694288, Sketch I: 3/5/19; Sketch II: 3/25/19  
00006: Asa Call, Serial No. 1764380, Sketch I: 6/18/19; Sketch II: 9/9/19  
00007: Ziegenfuss 34, Serial No. 1787701, Sketch I: 3/24/19; Sketch II: 6/5/19  
00008: Lumia Vandreck, Serial No. 187771, Sketch I: 2/5/19; Sketch II: 4/8/19  
00009: M. Zampolli, Serial No. 1908283, Sketch I: 7/15/19; Sketch II: 8/7/19; Sketch II: 8/23/19  
00010: Forest Reed, Serial No. 1945414, Sketch I: 4/26/19; Sketch II: 5/24/19  
00011: John Foster, Serial No. 1986137, Sketch I: 4/14/19; Sketch II: 5/16/19  
00012: John Foster, Serial No. 1986137, Sketch III: 5/31/19  
00013: John Foster, Serial No. 1986137, Sketch IV: 6/24/19  
00014: Walter Pochard, Serial No. 2105783, Sketch I: 3/15/19; Sketch II: 5/26/19  
00015: James Hart, Serial No. 2158896, Sketch I: 2/17/19; Sketch II: 8/16/19  
00016: William Woods, Serial No. 2230946, Sketch I: 3/17/19; Sketch II: 3/28/19  
00017: Charles Baxter, Serial No. 2262972, Sketch I: 3/4/19; Sketch II: 3/17/19  
00018: E. Stephen, Serial No. 2425492, Sketch I: 3/17/19  
00019: E. Stephen, Serial No. 2425492, Sketch II: 8/12/19  
00020: S. Skirripie, Serial No. 2469268, Sketch I: 1/20/19; Sketch II: 3/25/19  
00021: Joseph Anthony, Serial No. 2662818, Sketch I: 3/20/19; Sketch II: 6/5/19  
00022: William Gallagher, Serial No. 2707339, Sketch I: 3/11/19; Sketch II: 5/8/19  
00023: Carl Martin, Serial No. 2942278, Sketch I: 3/18/19, Sketch II: 4/4/19



**Box 016: Lt. William T. Schwarz**

00001: Cranial Injury and Repair, Mobile 6, Charles Blease, #2982359, 106/18



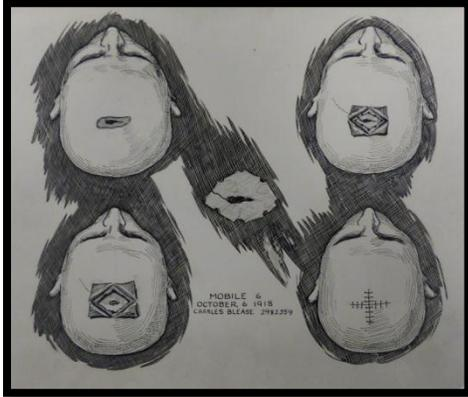

00002: Reconstruction of Nose, Vichy France, 1918

00003: Reconstruction of Lip, n.d.

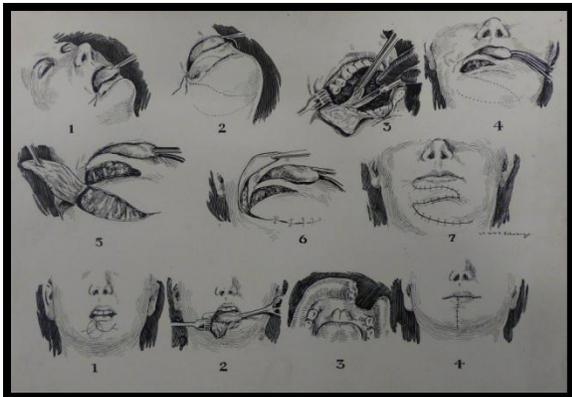

00004: Facial Reconstruction, n.d.



00005: Muscular Spiral Nerve, Interosseus Branch, Pvt. Charlie Gooden; 4<sup>th</sup> Inf; 3<sup>rd</sup> Div.



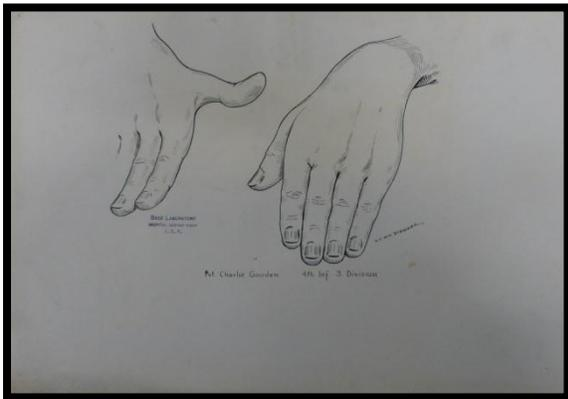

00006: Peroneal Nerve; Complete Section, Pvt. George Witzel; Co. D; 30<sup>th</sup> Regt.

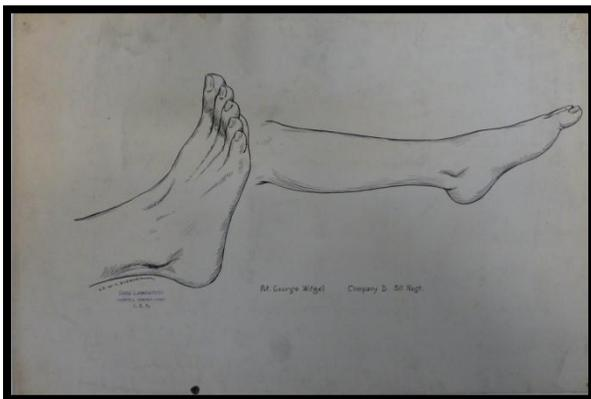

00007: Muscular Spiral Nerve/Muscular Cutaneous Nerve Partial; Pvt. Paul Koller; 120<sup>th</sup> Inf; No. 261175



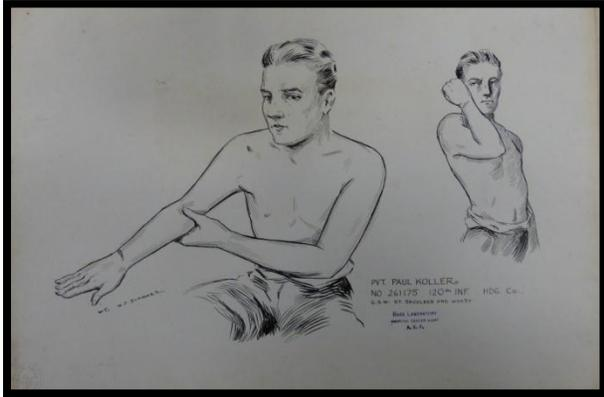

00008: Median Nerve Partial Section, Cpl. Floyd Russel, Co. M; 73<sup>rd</sup> Inf.; No. 52249

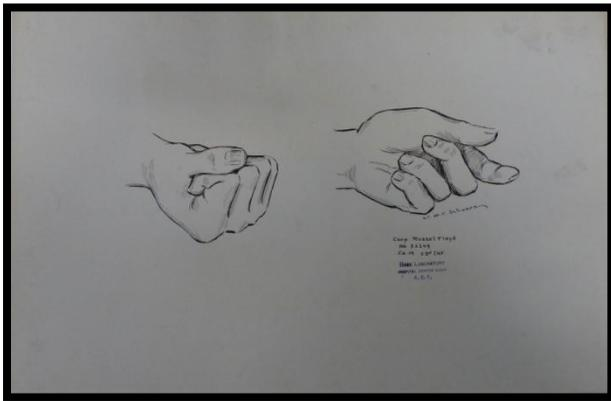

00009: Section of Exterior of Tendon to Ring Finger, Pvt. Robert E. Morrow; Co. B; 27<sup>th</sup> Eng.; No 524869





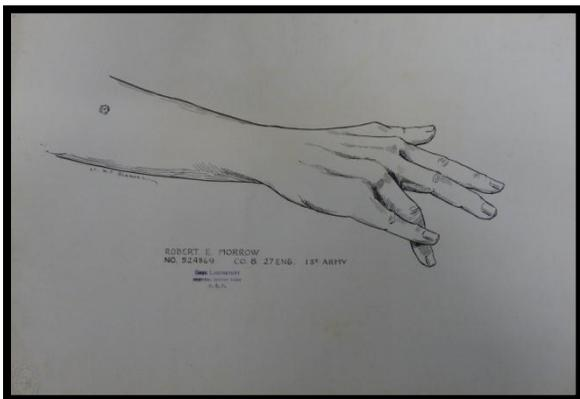

00010: Circumflex Complete Paralysis, Pvt. Charlie Mitchell; Co. B; 123<sup>rd</sup> MGB; No. 1385487



00011: Hand and Arm Injury, Harry Kraft; Co. d; 145<sup>th</sup> Inf.; No. 1517899

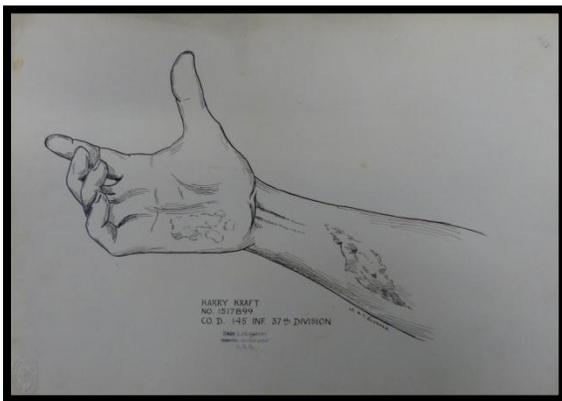

00012: Section of Ulnar Nerve, Sgt. Isidor Fiedler; Co. M; 308<sup>th</sup> Inf.; No. 1710288





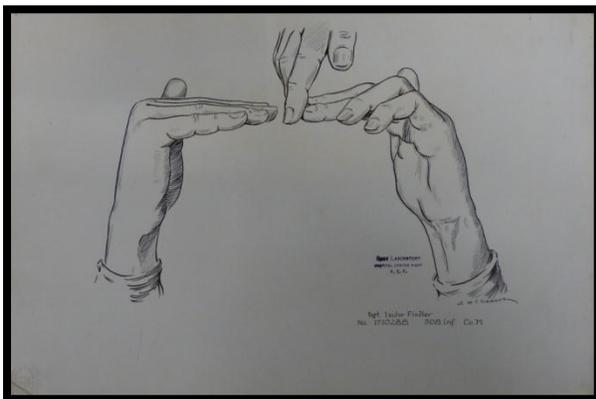

00013: Muscular Spiral Nerve, Complete Sensory and Motor Block, John Bokleituer, No. 3339997



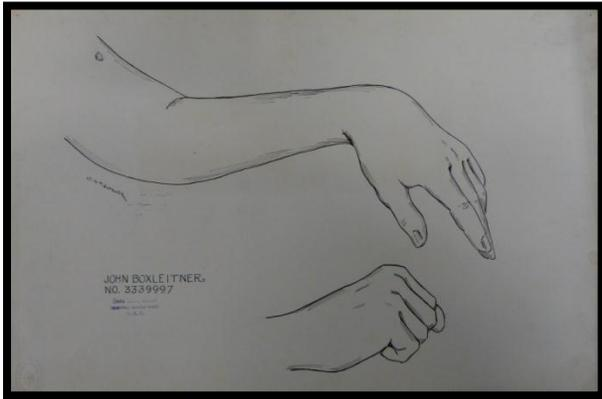

00014: Harelip, n.d.

00015: Traumatic Ulcer of Femoral Artery, Pvt. Geo O. Lynch; 318<sup>th</sup> Inf.; 1/14/19





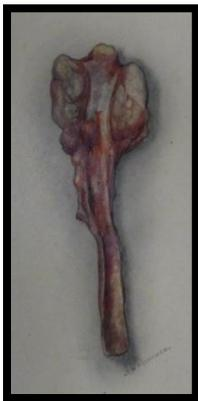

00016: Quick Formalization of Brain After Death, Pvt. Wm. Tearney; 309<sup>th</sup> Inf.; 11/12/18



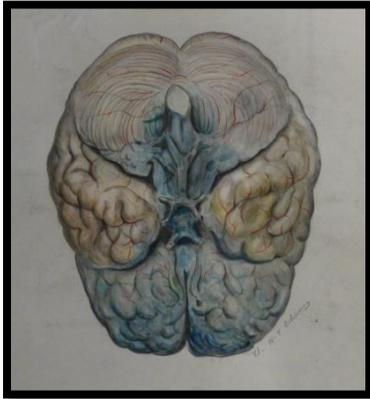

00017: Three Culture Tubes Showing Coagulation Produced by Bacillus Perfringens, Vichy



00018: Unlabeled, Possible Liver Section, n.d.





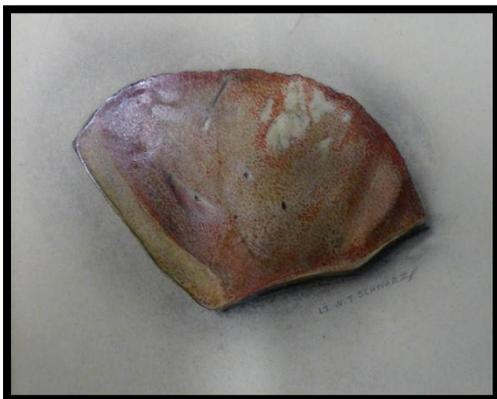

00019: Red Lung Type of Pneumonia, Pvt. H.D. Cauvel; MDBH 76; 10/9/18



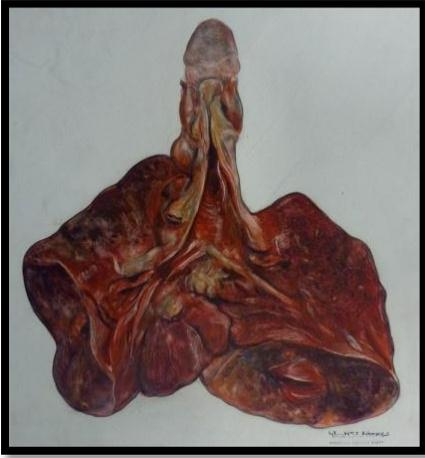

00020: Typical Typhoid Fever, 3<sup>rd</sup> Week, Pvt. Frank Satkowiack; 128<sup>th</sup> Inf.; 11/26/18



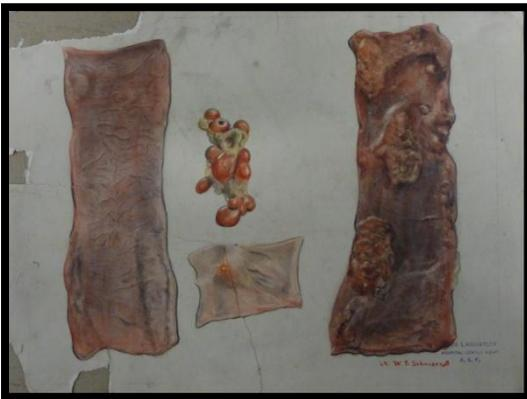

00021: Extensive Typhoidal Ulcers in Ileum, Pvt Thos. Fogerty; Hdqts. Co. 7; 11/12/18





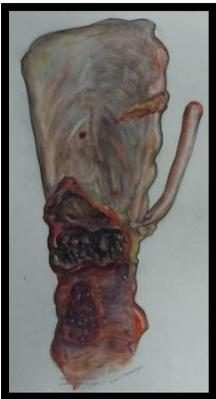

00022: Fracture, Frontal Bone, John Cowell, 9/20/18



00023: Eye Injury, n.d.



The remainder of the illustrations in this box do not clearly identify Lt. Schwarz as the artist, however they are done in the same style as 00023. They appear to be from the same series, executed shortly after Schwarz completed the illustrations noted above, and record a variety of eye injuries and surgical interventions. They were completed at the USA General Hospital No. 2 at Fort McHenry, MD.

00024: USAGH #2, Ft. McHenry, Catalog No. 624

00025: USAGH #2, Ft. McHenry, Catalog No. 625



00026: USAGH #2, Ft. McHenry, Serial No. 1271544, Catalog No. 627, 7/18/19



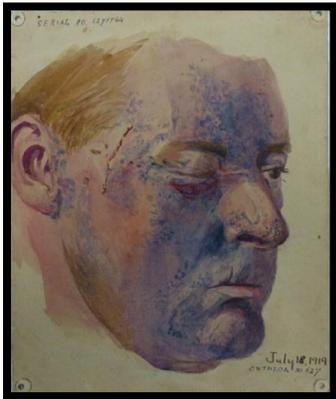

00027: USAGH #2, Ft. McHenry, Serial No. 3737164, Catalog No. 651





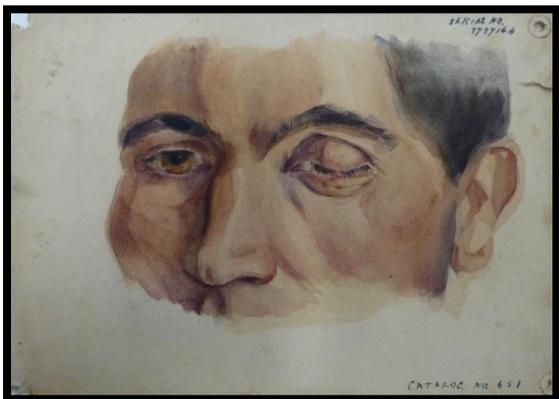

00028: USAGH #2, Ft. McHenry, Catalog No. 703



00029: USAGH #2, Ft. McHenry, Serial No. 1969169, Catalog No. 711



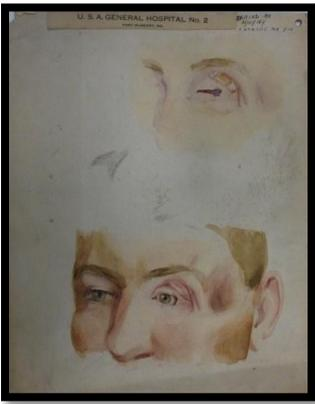

00030: USAGH #2, Ft. McHenry, Serial No. 3107167, Catalog No. 712





00031: USAGH #2, Ft. McHenry, Serial No. 3107167, Catalog No. 713



00032: USAGH #2, Ft. McHenry, Serial No. 2706843, Catalog No. 714



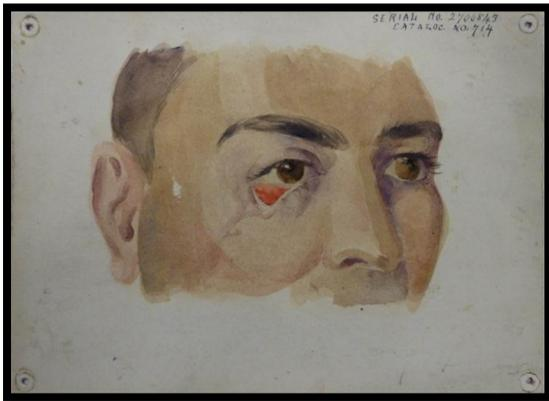

00033: USAGH #2, Ft. McHenry, Catalog No. 715





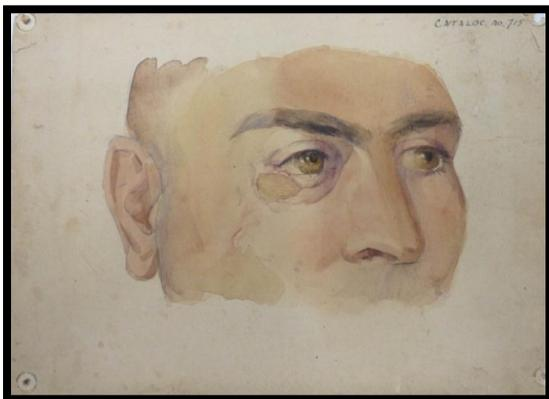

00034: USAGH #2, Ft. McHenry, Serial No. 205450, Catalog No. Missing



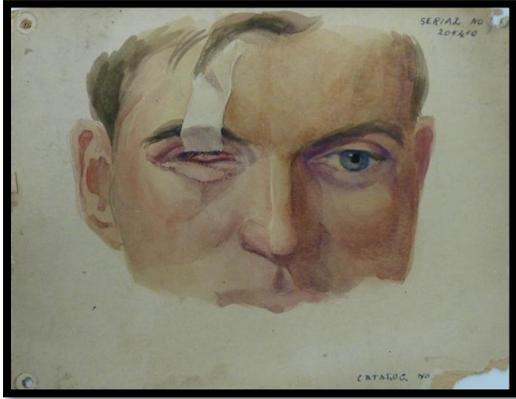

00035: Lungs Show Hematogenous Emboli, Pneumonia w/Abscesses, Cpl. Eric Rheinhard, 11/18/18



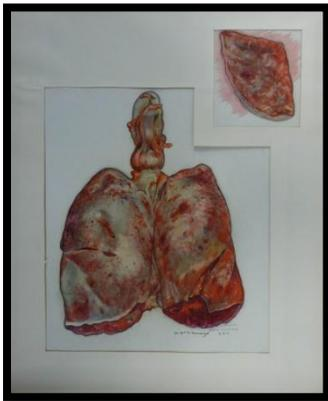

00036: Path of Bullet Perforating Neck, Pvt. A. Centini, 10/27/18





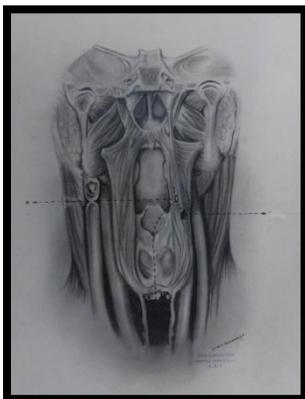

**Box 017: Stocking, PBS, JFS and Wild**

**Illustrations by B.E. Stocking:**

00001: Wound Following Extensive Schede Operation, 1918, Patient: Southard



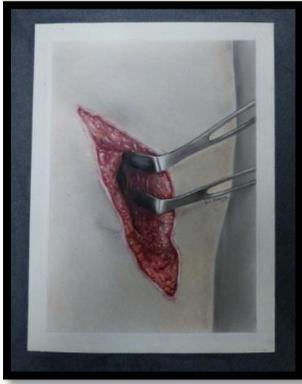

00002: Wound Following Extensive Schede Operation, 1918, Patient: DiBicarri

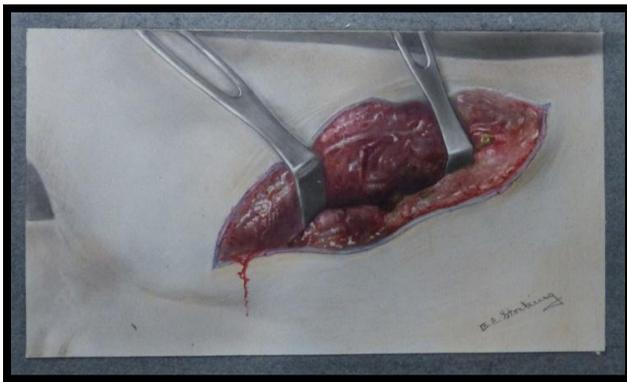

00003: Wound Following Extensive Schede Operation, 1918, Patient: Rice

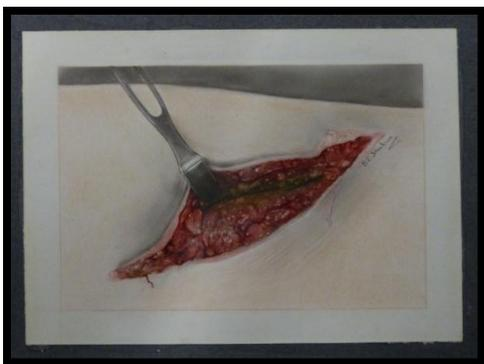

00004: Flutter Valve, 1918, [1 of 2]



00005: Flutter Valve, 1918, [2 of 2]

00006: Suction Apparatus, 1918

00007: intermittent Suction and Flushing Apparatus, 1918



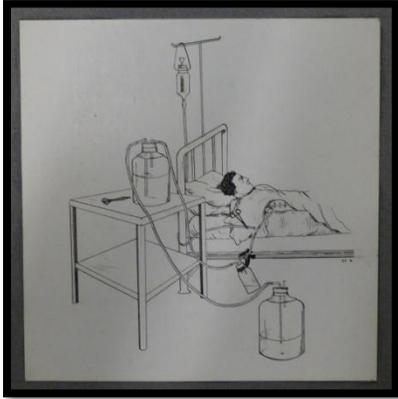

00008: Empyaema of Left and Fibrino-Purulent Pericarditis, 1918, Maj. Edward Danham



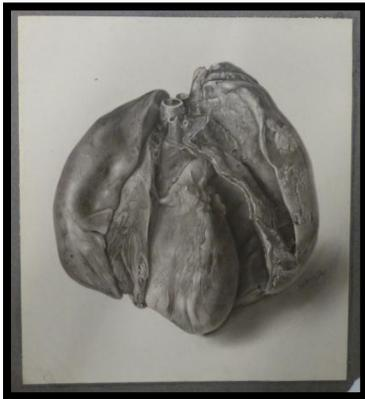

00009: Streptococcus Origin with a Pleuro Pericardial Involvement, Empyaema Commission, 1918, Camp Lee, VA

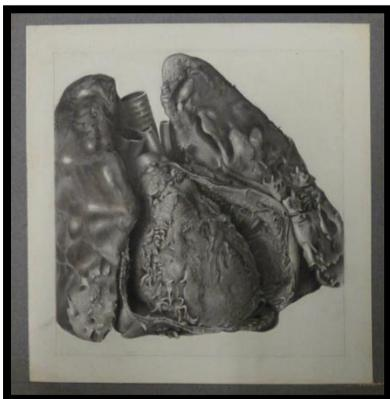

00010: Lung of Bronchopneumonia and Empyaema, 1918



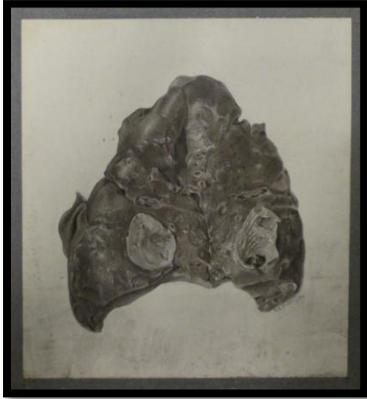

00011: Lung of Chronic Suppurative Pleurisy, Empyaema Commission, 1918

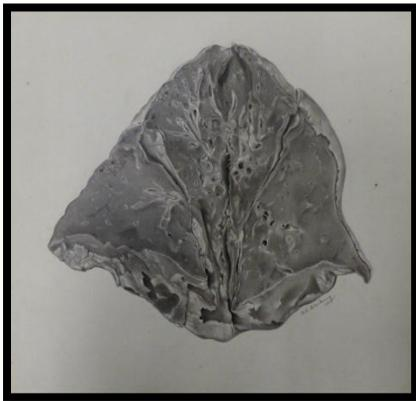

00012: Heart, View Into Ventricle





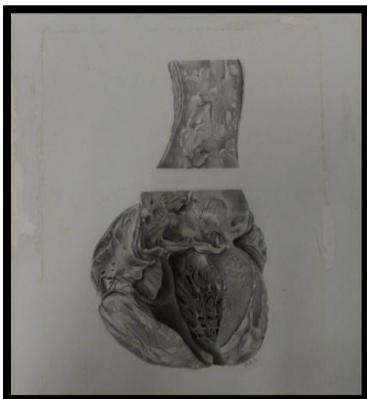

00013: Rupture of Aorta, Syphilitic Aortitis, Dissecting Aneurysm, Acc. No. 509



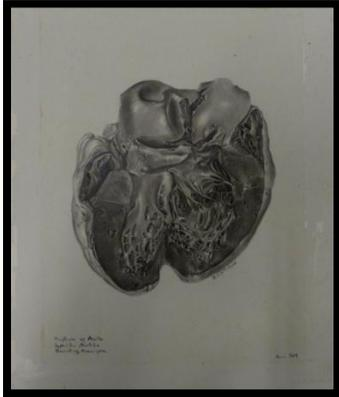

00014: Right Lung, Influenza, 10/3/18, Patient: Benjamin Burton



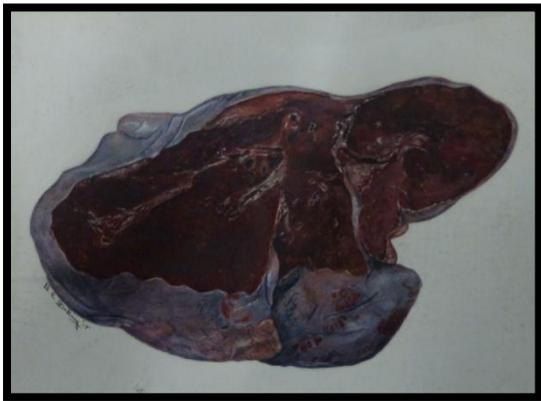

00015: Influenza/Pneumonia, Lobar and Broncho, 10/7/18, Patient: Benjamin Burton

00016: Influenza/Pneumonitis, Hemorrhagic, Bilateral, 1918, Patient: Sgt. Felix Sabut



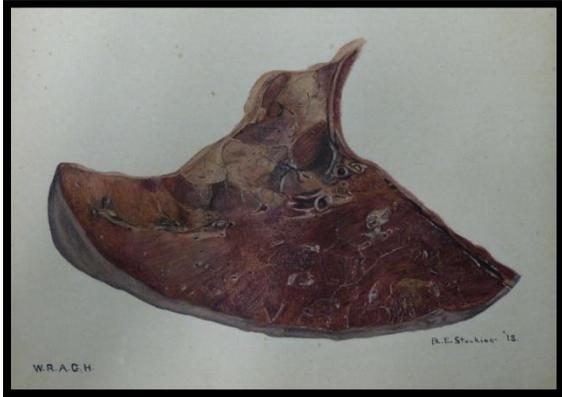

00017: "Streptococcus Hemolyticus of Lung," 10/20/18, Watercolor, Patient: Nick Hermiaza



00018: "Bronchopneumonia with Congestion and Edema of Lungs," 9/27/18, Watercolor, Patient: PFC David B. Reissman





00019: Influenza, Acute, Pulmonary Congestion & Edema, Pvt. Bruce McDugold, Autopsy 112, 10/20/18



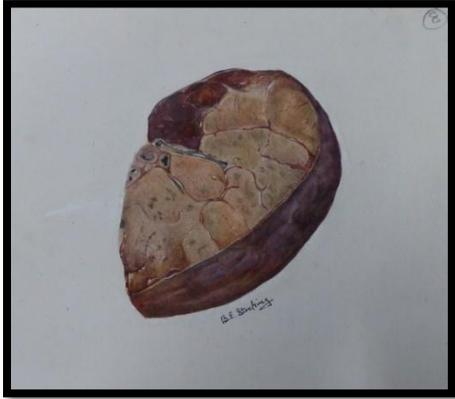

00020: Interstitial Bronchopneumonia, Streptococcus, Pvt. Gamaliel Ripley, Autopsy 157, 1/18/19



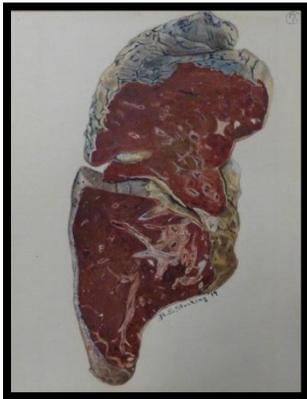

00021: Lungs, Autopsy No. 1384, n.d.



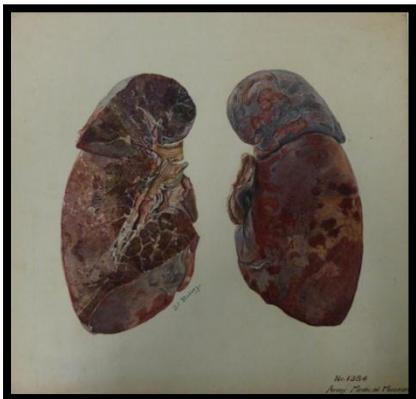

00022: "Dental Caries," n.d., Watercolor and Pencil



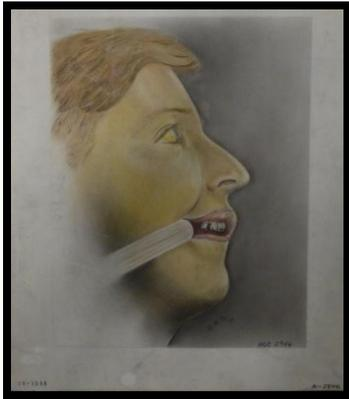

**Illustrations by PBS:**

00023: Gas Injuries to Buttocks and Thigh, Pvt. Silvior Lemeuze, 12/7/18

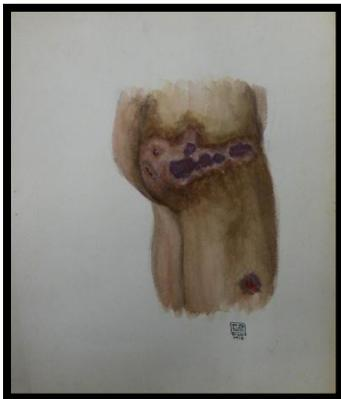

00024: Gas Injuries to Buttocks, Pvt. James Hasting, Attirgy, 12/7/18

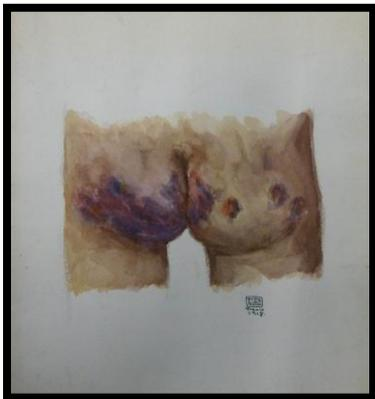

00025: Gas Injuries to Arm, No additional data



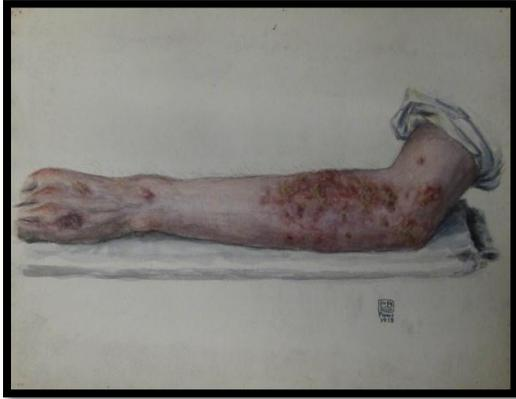

00026: Gas Injuries to Buttocks, Corp. Stanley Swanson, Verdun, 11/18



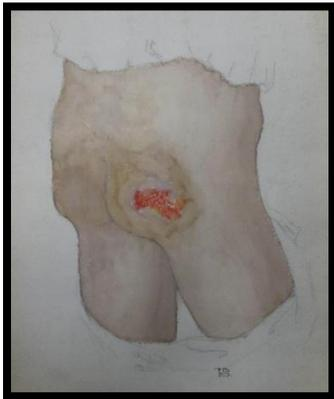

00027: Gas Injuries to Buttocks, Pvt. Andrew Krivda, Roumain, 11/18





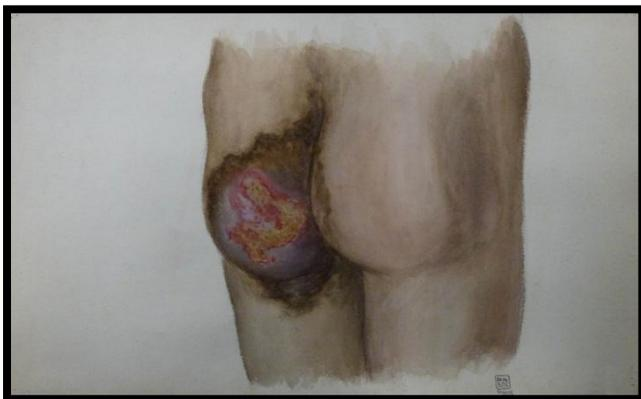

00028: Gas Injuries to Buttocks and Thigh, Sgt. Philip D. Cook, Fismet, 9/7/18



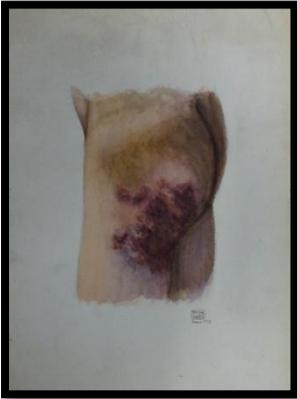

00029: Gas Injuries to Arm, Pvt. Henry Ambrecht, Verdun, 9/18



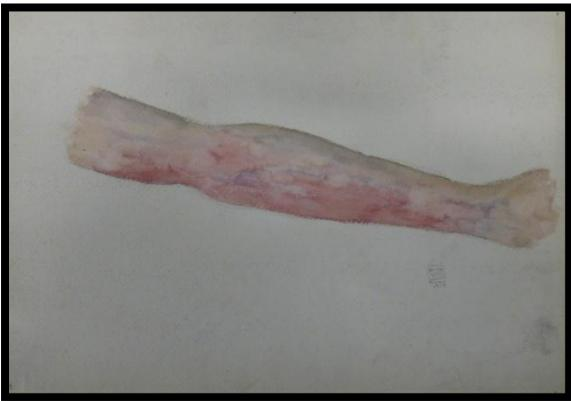

00030: Gas Gangrene, Pvt. Pete Condris, Verdun, WWI Series # 80, 10/26/18





00031: Gas Injuries to Hand, Pvt. Pete Condril, Verdun, WWI Series #81, 11/27/18



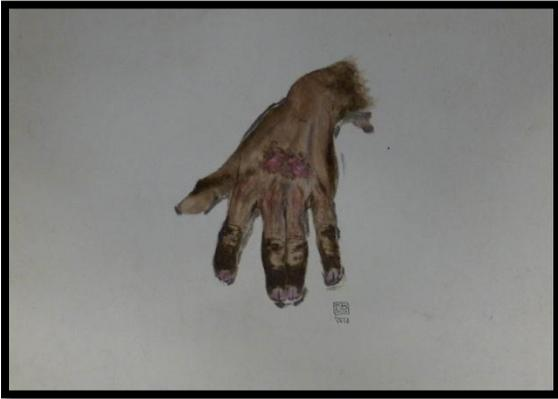

00032: Gas Injuries to Groin, Pvt. Gay Davies, Vancherville, WWI Series #82, 11/25/18



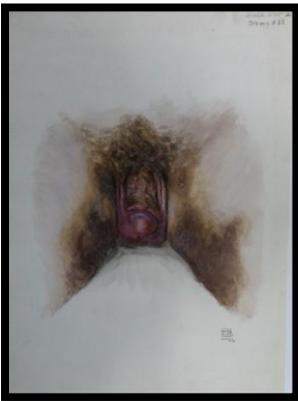

00033: Gas Gangrene, France 1918, WWI Series #83



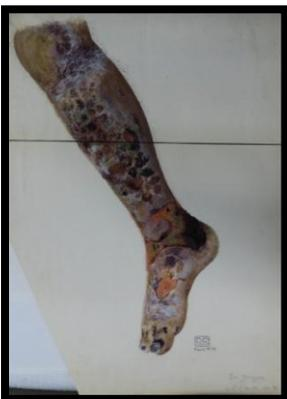

00034: Gas Injuries to Torso, No Additional Info, WWI Series #84



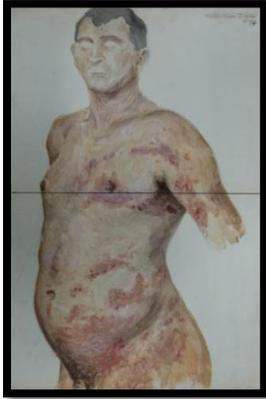

Illustrations by JFS:

00035: Operation for Exposure of Maxillary Sinus, 3 in Series



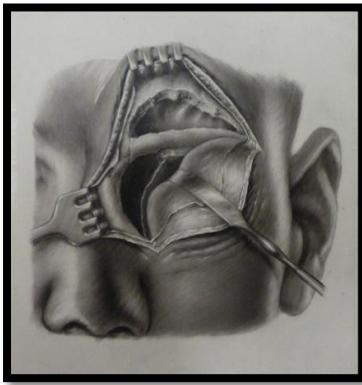

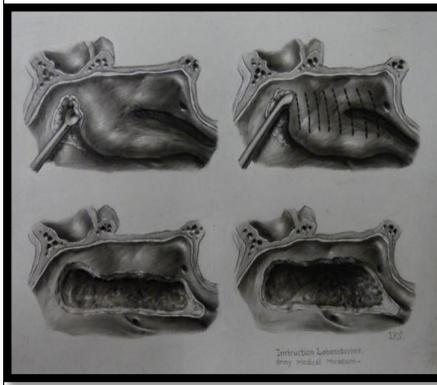

Illustrations by Sgt. H. Wild:

00036: Painting of Rectal Fistula, Pvt. Fred Smith, No. 139`861; Co. F; 132<sup>nd</sup> Inf; 33<sup>rd</sup> Div; Watercolor

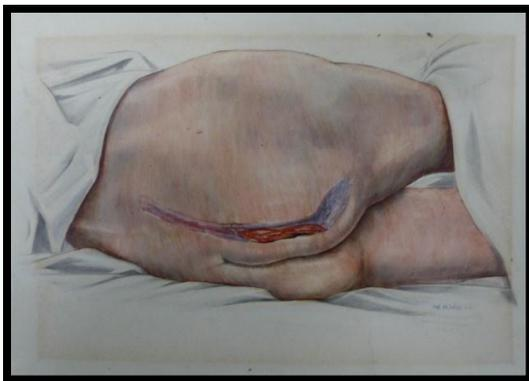

00037: Three Pictures of the Same Forearm, Pvt. Wm. T. Woelfel; No. 1239014; Co. B; 110<sup>th</sup> Inf; #144



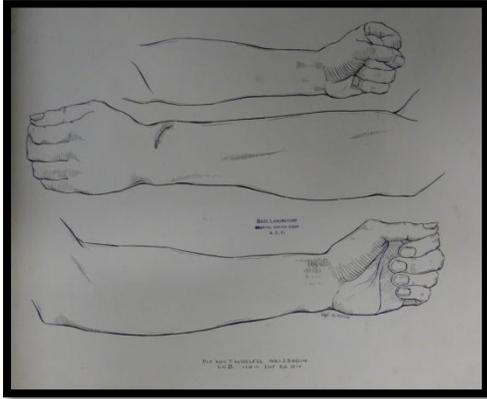

00038: Forearm, Pvt. Wm. J. Woelfel; No. 1239014; Co. B; 110<sup>th</sup> Inf; #145

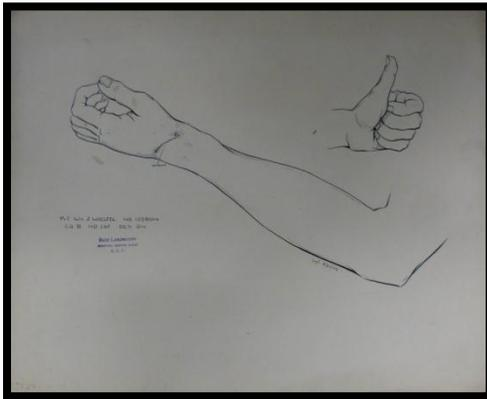

00039: Two Pictures of Same Forearm, Pvt. Auguly Travers; No. 2394747; Co. L; 60<sup>th</sup> Inf; 5<sup>th</sup> Div; #146

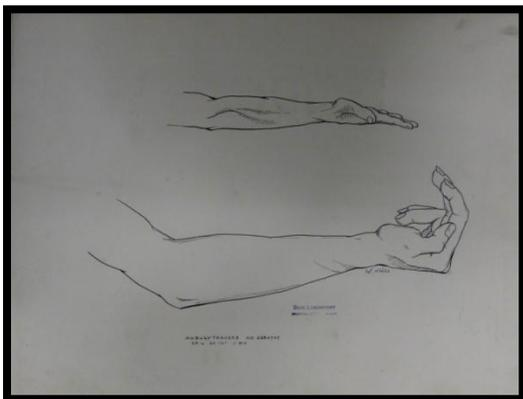

00040: Two Pictures of Same Forearm, Pvt. Obadia Lawson; No. 2169114; Co. F; 326<sup>th</sup> Inf; 92<sup>nd</sup> Div; #148



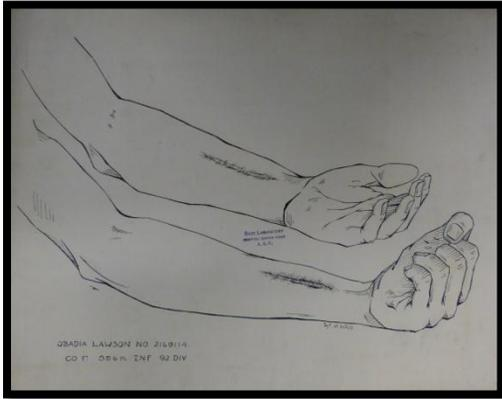

00041: Picture of Both Forearms and Hands, Pvt. Herbert Julian; No. 1692558; Co. I; 58<sup>th</sup> Inf; #156

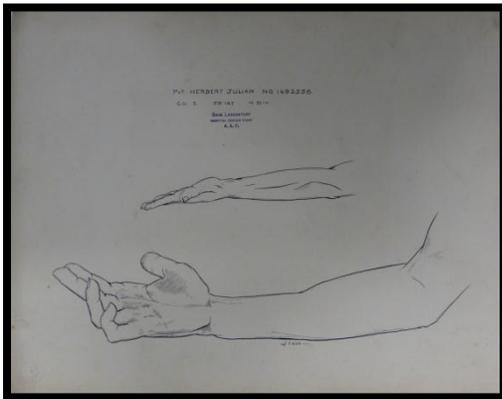

00042: Upper Torso, Pvt Alex Carnock; No. 2663589; Co. B; 320<sup>th</sup> Inf; 8<sup>th</sup> Div; 1919; #157

00043: Arm, Forearm, Pvt. Alex Carnock; No. 2663589; Co. B; 320<sup>th</sup> Inf; 8<sup>th</sup> Div; #158



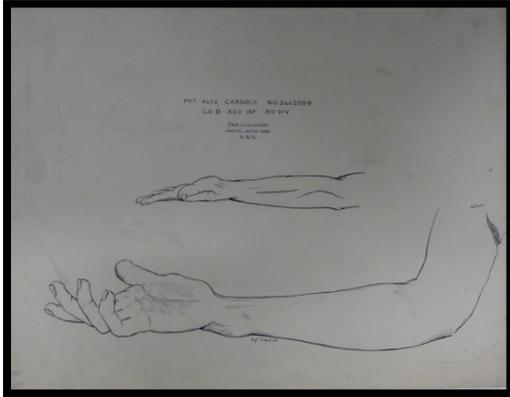

00044: Picture of Both Forearms and Hands, Pvt. C. Envoldson; No. 2181766; Co. A; 128<sup>th</sup> Inf; #162

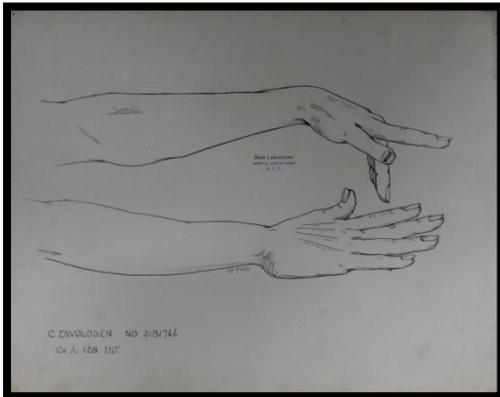

00045: Two Pictures of Left Arm, Two of Right Arm, 1 of Upper Right Torso and Arm; Joseph Wyesnski; No. 151826; Co. K; 23<sup>rd</sup> Inf; 2<sup>nd</sup> Div; #163

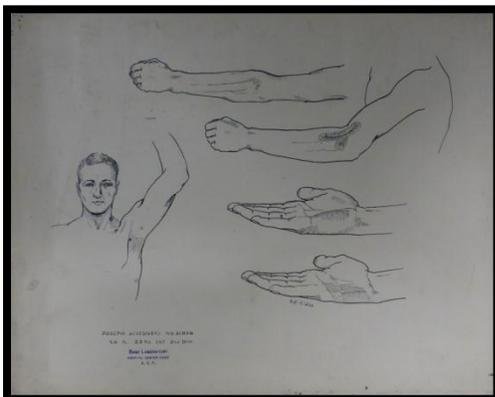

00046: Upper Torso, Chas. Hoffman; No. 2183006; Co. L; 354<sup>th</sup> Inf; 98<sup>th</sup> Div; #166



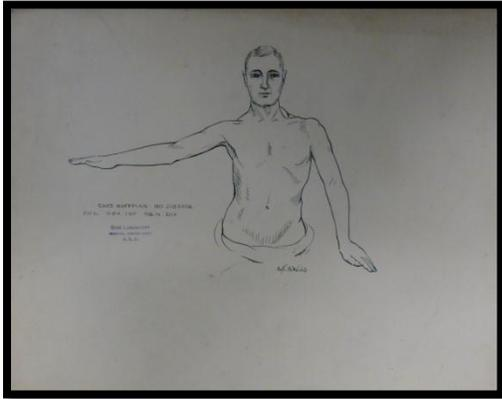

00047: Two Pictures of Upper Torso, Pvt. Francis Turner; Co. G; 102<sup>nd</sup> Inf; 26<sup>th</sup> Div; #167

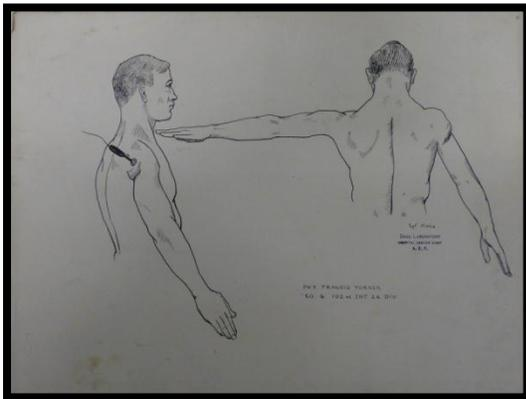

00048: Picture of Man Sitting, Waist Down, Pvt. Joseph Derkes; No. 2309532; Co. E; 165<sup>th</sup> Div; #173





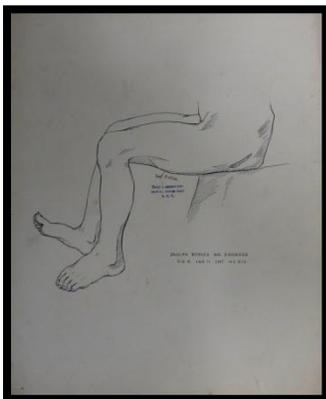

00049: Picture From Knees Down, Pvt. Bernice Childs; No. 99097; Supply Co; 167<sup>th</sup> Inf; 42<sup>nd</sup> Div; #179



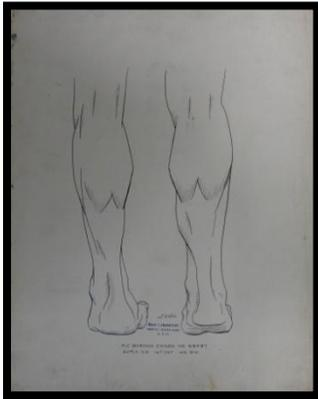

**Box 018: Misc. Single Artist**

00001: Corp. John Butler: Mustard Gas Burn of Penis and Scrotum, Pvt. Aug. W. Dreher, AEF, 9/14/18



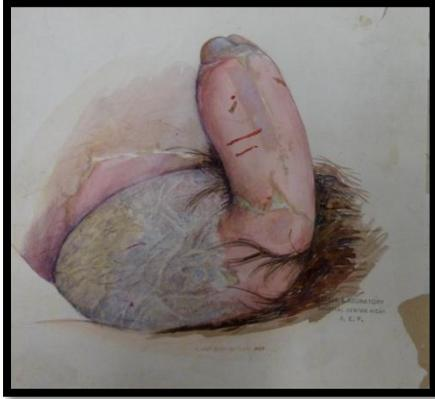

00002: J.L. Lambert: Autopsy 115, Lung

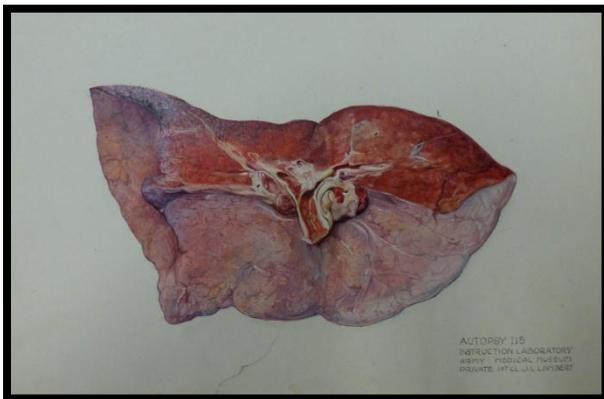

00003: Leo Mayer: Endothelioma, Situated in the Rolandic Fissure, Acc # 5419, 3/24/19





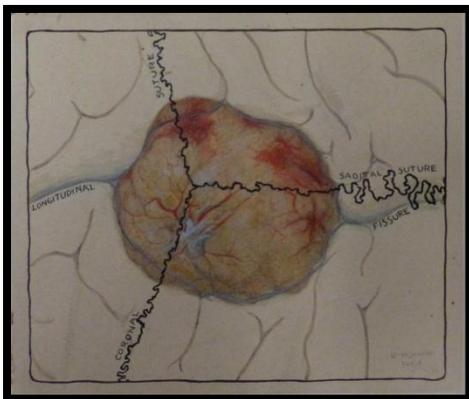

00004: Summers: Operation of Neck, n.d.



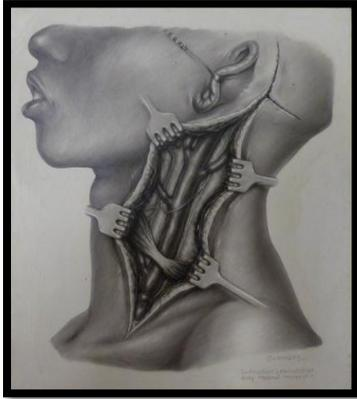

00005: Sgt ERS: Lung Showing Tuberculous Lymphadenitis of Pleura, Harold H. Cass



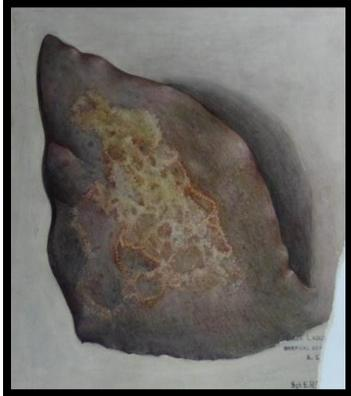

00006: Sgt. W.G. Thayer: Possible Cyst in Unidentified Tissue/Organ





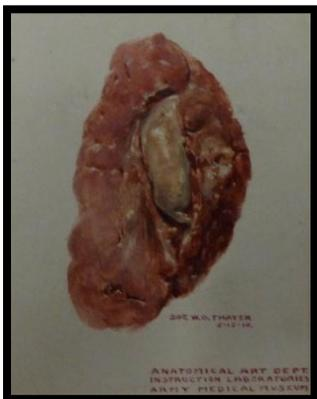

00007: Lewis Waters: Unlabeled, 8/24 (Possibly Fragment of Lung with Carcinoma)



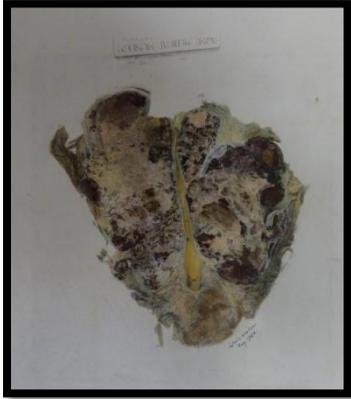

## **Box 019: Unknown Artists, Drawings and B&Ws**

00001: "In this Manner, the Famous Typhoid Mary Infected Family After Family," Exhibit No. 40328



00002: Transmission of Intestinal Diseases and Flies

00003: Pastoral Scene, Neg. No. 40329 for Exhibit





00004: Water Bearing Stratum, Exhibit, Neg. No. 40399



00005: Rural Home, Exhibit Neg. No. 40330



00006: Well Polluted by Cesspool Below Protected From Cesspool Above, Exhibit Ne. No. 40326

00007: Market Scene



00008: Microscopical Agglutination Reaction (Widal)

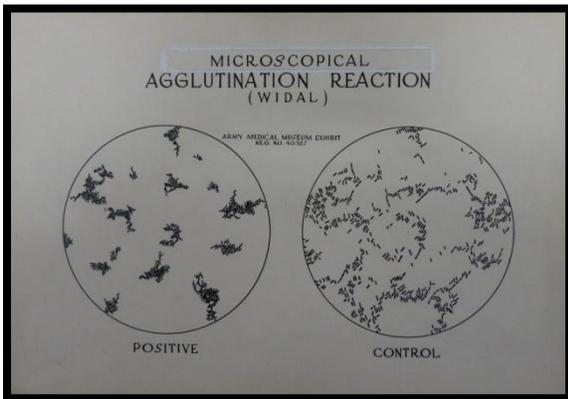

00009: Agglutination Reaction, Exhibit Neg. No. 40324

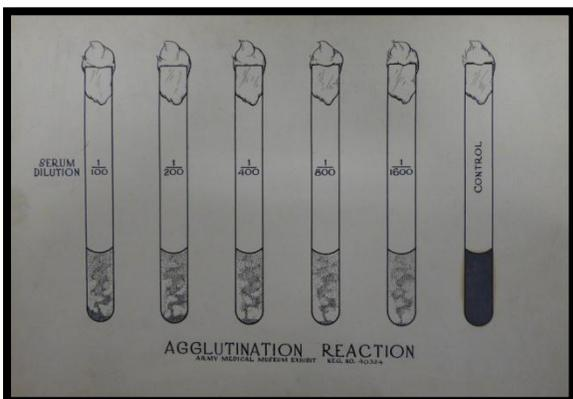

00010: Empyema, Right With Pocket Formation



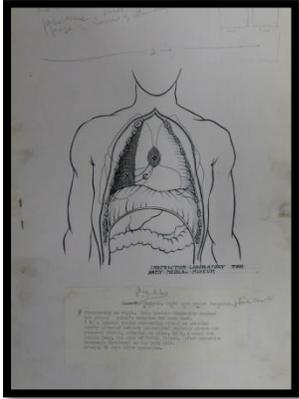

00011: Double Empyema, Costectomy on Right, Repeated Aspiration on Left

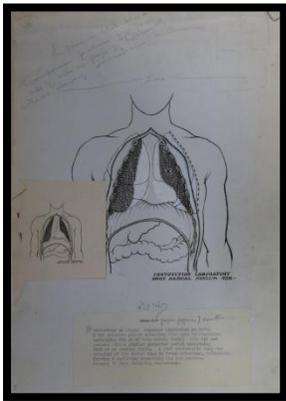

00012: DuBois-Reymond's Method of Attaching Giessler Tubes

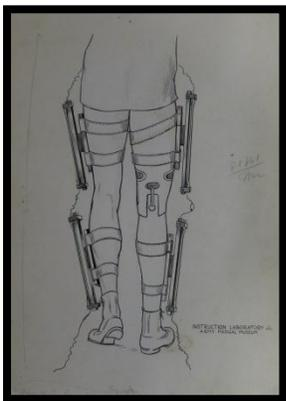

00013: Giessler Tube Ready to be Attached



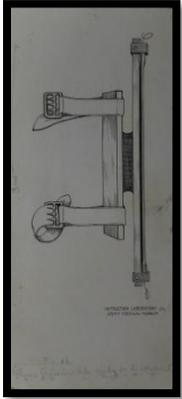

00014: Markings Recording Normal Gate and Record with Artificial Limb

00015: Association of Military Surgeons of United States Emblem





00016: Depressed Bridge of Nose, Sgt. Cornelius O'Rourke, 11/16-20, Acc #171



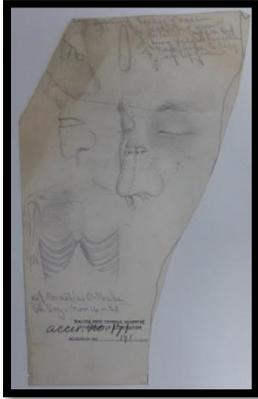

00017: Sutures Behind Ear, Ludeman, March 3<sup>rd</sup>, Acc #134

00018: Possible Tumor

00019: Nasal Deformity



00020: Gunshot Wound of Chest and Axilla

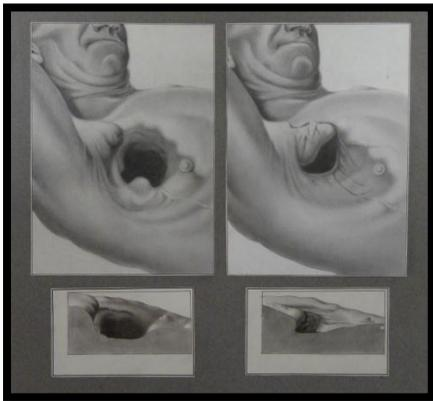

00021: Path of Fragment, Penetrated Rt Arm, Thoracic Wall, Pericardium, Pvt. Fred L. Engbarth, 9/8/18





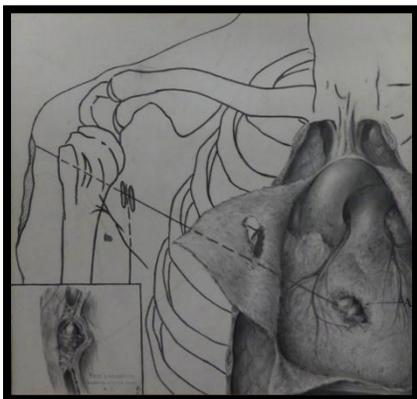

00022: Remarkable Path of Bullet Through Both Greater Sciatic Nothces, 1<sup>st</sup> Lt. Ralph Perry, 11/22/18



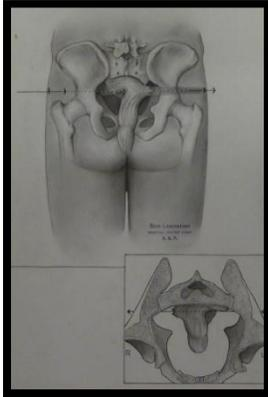

00023: Leg w/ Sutures [1 of 3]

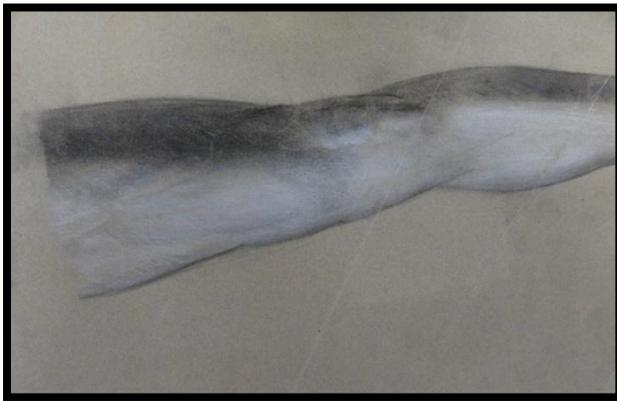

00024: Wound to Thigh with Sutures [2 of 3]

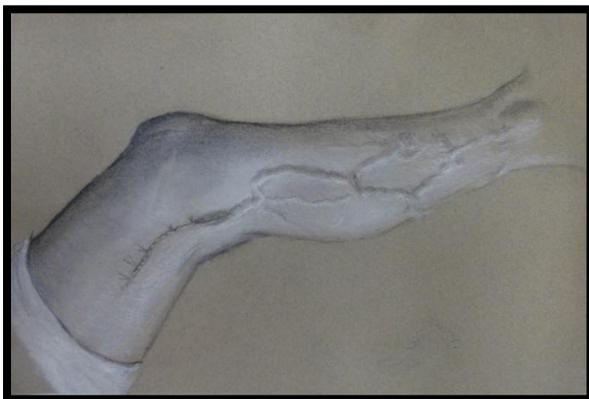

00025: Wound to Shin [3 of 3]



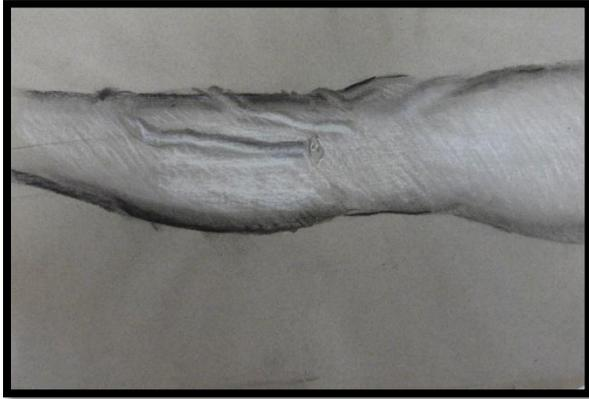

00026: Neuroma of Ulnar Nerve Below Int. Condyle



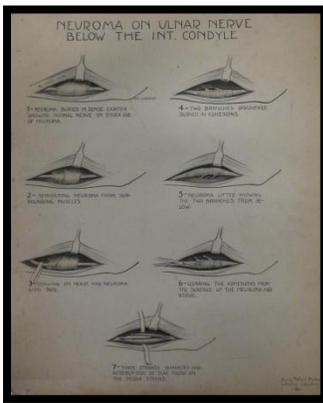

00027: Streptococcus Sepsis Following GSW, Pvt. Dean Butcher, 12/27/18



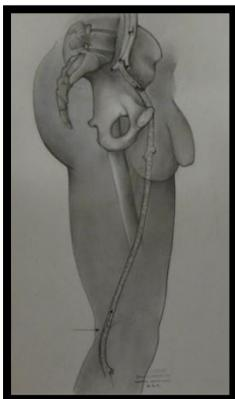

## Box 020: Misc. Unknown Artists (Color)

00001: Cystitis Cystica, Trigone



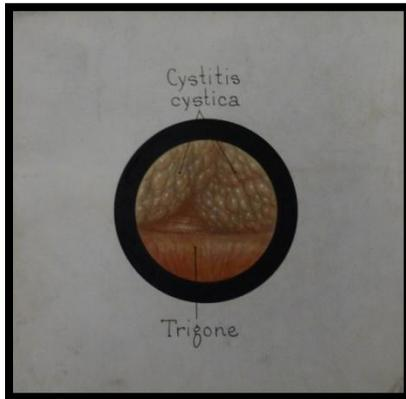

00002: Wilson Autopsy No. 195: Perniceous Anaemia, Late Stage, Hematoxylin Eosin, Bone Marrow

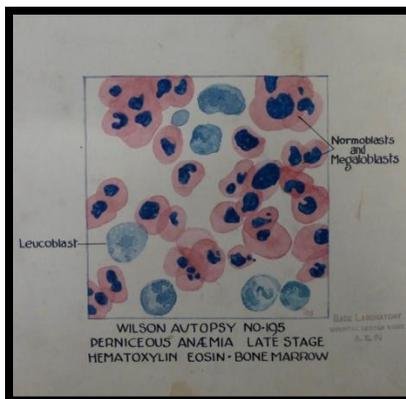

00003: Wilson Autopsy No. 195: Perniceous Anaemia, Late Stage, Blood Slide, Wright Stain





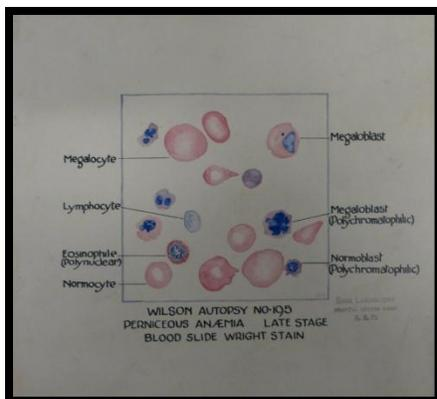

00004: Mustard Gas Burns to Face, Harry Ruehlman; Co. L; 28<sup>th</sup> Inf.



00005: Mustard Gas Burns of External Genitals and Thighs with Diffuse Pigmentation

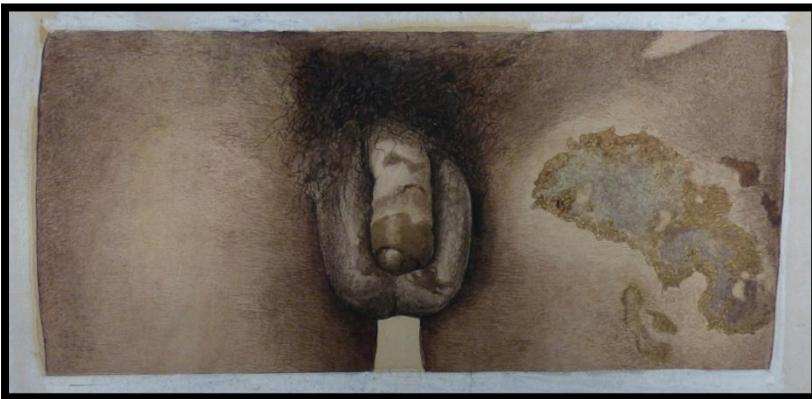

00006: Knee Injury, Three Views, Internal and External, Acc #2914





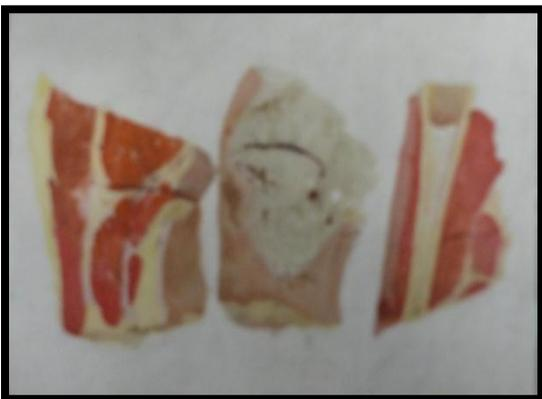

00007: Right Knee Showing a Delayed Gas Gangrene of Thigh Muscles, Acc # 2919



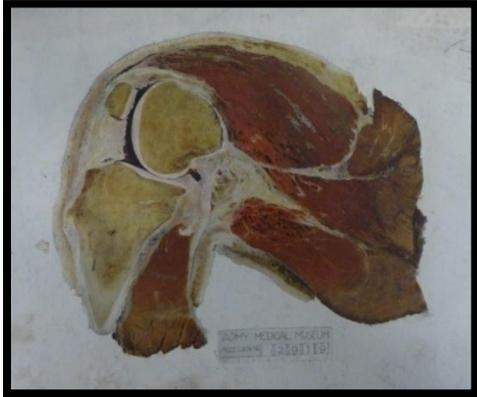

00008: Right Knee Showing Gas Gangrene of Thigh Muscles, Acc #2919



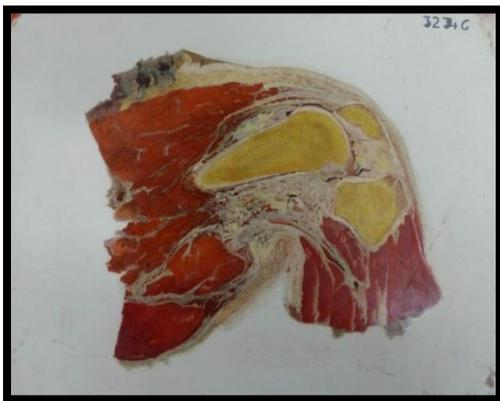

00009: Right Knee, Gas Gangrene with Notes on Reverse, Acc #2919

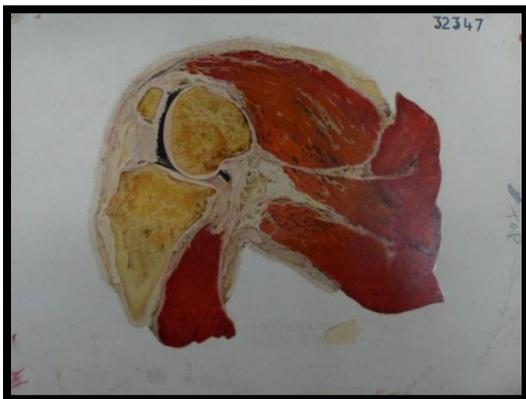

00010: Gunshot Wound to Tongue, Trachea and Adnexa, Acc #2893



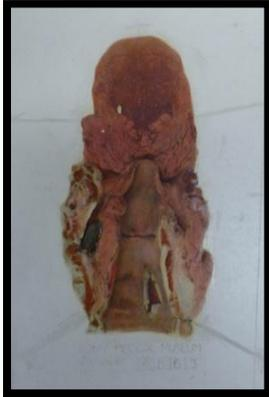

00011: Machine Gun Bullet in Pulmonary Artery

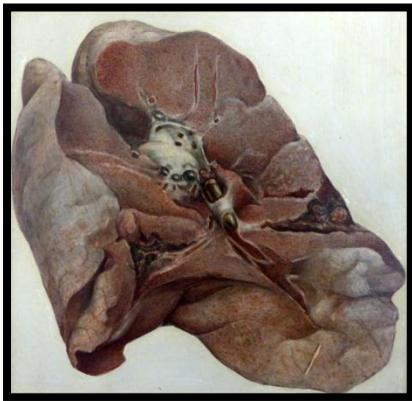

00012: Spleen, Kidney and Aorta of Dog Surviving 49 Hours After Inhalation of Arsene, Spec # D899L





00013: Spleen, Kidney and Wall of Aorta of Dog Dying 8 Hours After Inhalation of Arsene, Spec # DL927



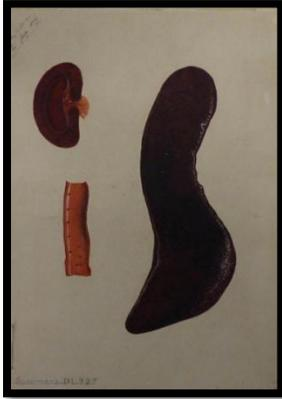

00014: Lungs and Heart of Experimental Dog, Specimen # 456



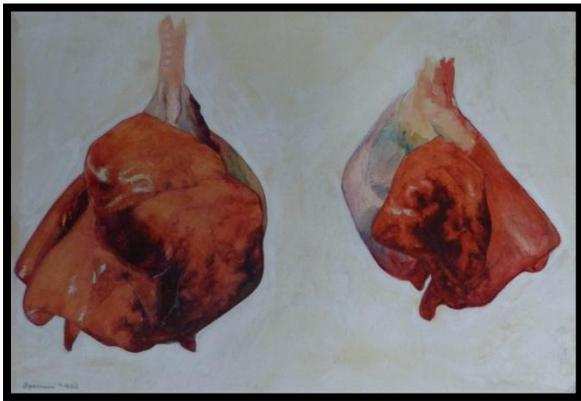

00015: Lungs of Dog Killed 14 Days After Phosgene Gassing

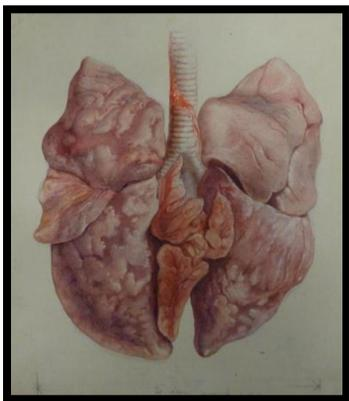

00016: Catastrophic Loss of Both Lower Legs



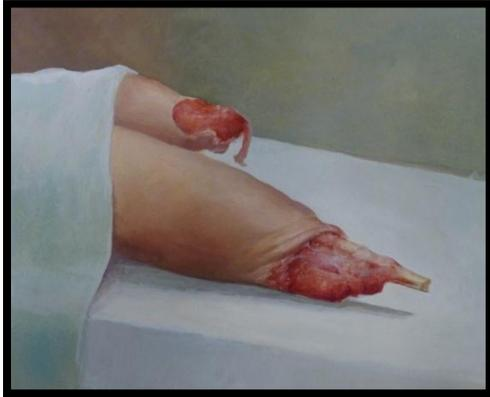

00017: Finger Suspension for Traction, Fracture Left Arm, Cpl. Jack Rathblatt, Co. H; 11<sup>th</sup> Inf; 11/22/18



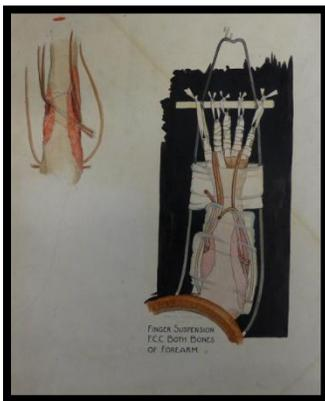

00018: Brain Shows Petechial Hemorrhages Throughout, Pvt. Ledbetter, 57<sup>th</sup> Pioneer Inf.





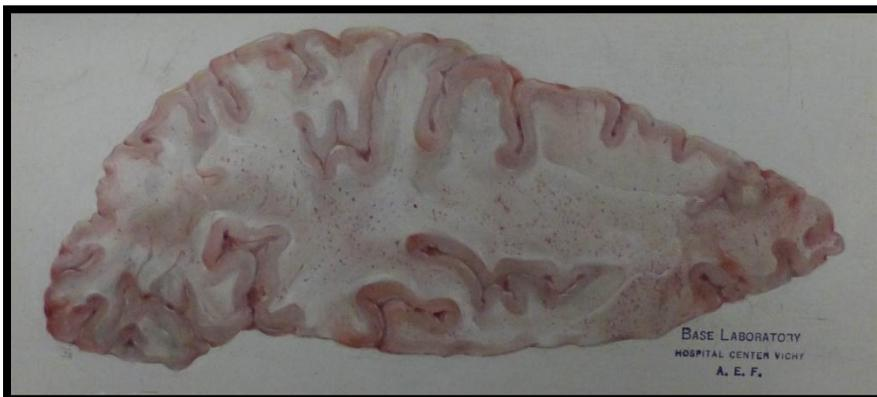

00019: Primary Carcinoma in "Hobnail" Liver, A-233, Y.M.S.



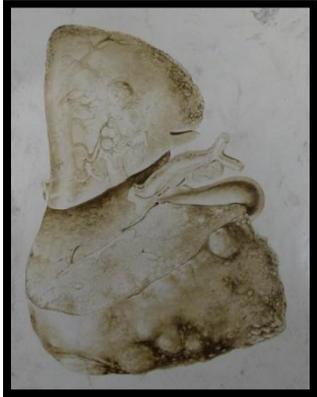

00020: Right Lung, Septic Thrombosis, Pvt. Robt C. Strong, Co. G; 23<sup>rd</sup> Inf; Autopsy 399



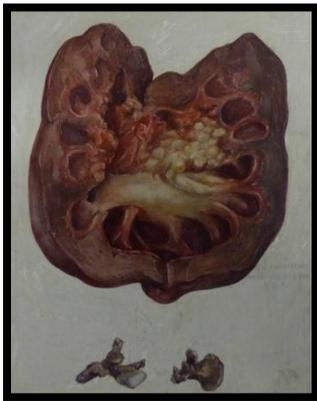

00021: Lung, Interstitial Pneumonia, Acc # 606

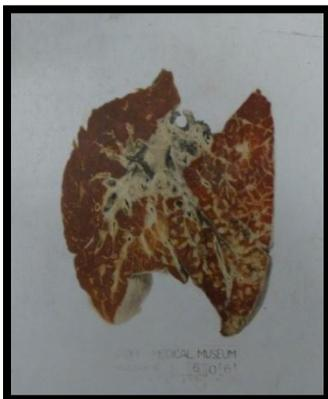

00022: Lung Section, Acc # 2703



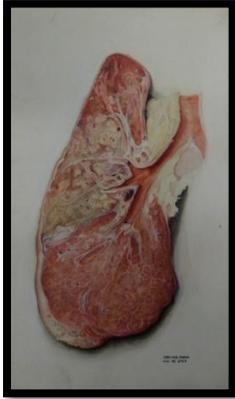

00023: Lungs, Acc #13282



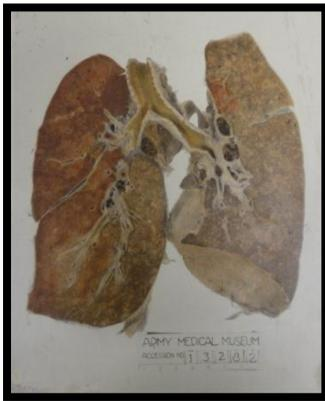

00024: Lung, Influenza, Streptococcus, Acc #16646





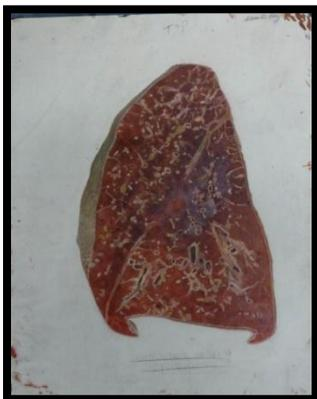

00025: Lung, Broncho-Pneumonia Influenza, Acc # 21282



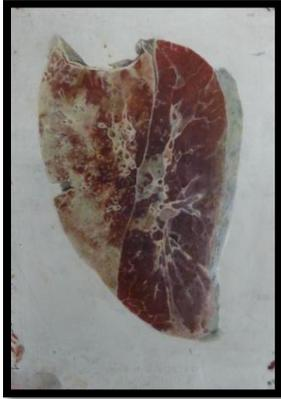

00026: Catastrophic Facial Wounds With Scarring, Favreau



00027: Wound to Cheekbone, McKenna





00028: Abrasions to Cheek, No Name



00029: Wound to Neck, Drysma

00030: Wound to Cheek, Moore





00031: Diphtheritic Throat Caught From Cat Causing Death, For Col. Boak (possibly Moncure)



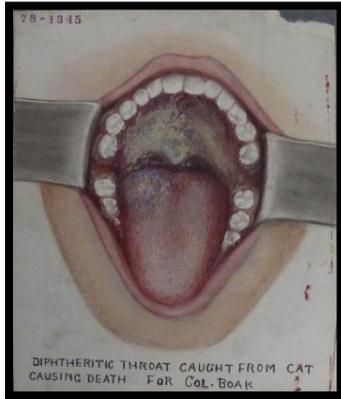

00032: Tubercular Ulcer of the Small Intestine, Case No. 1648



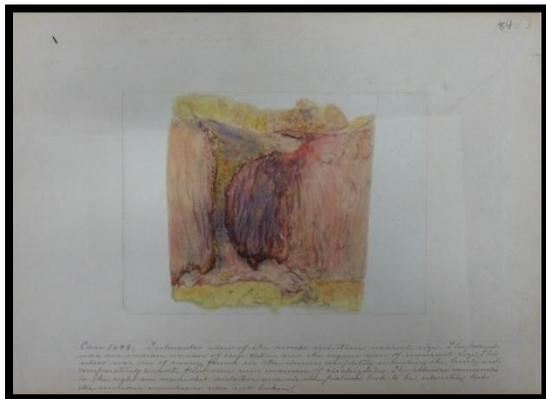

00033: Lymphoblastic Erythrodermia (Skin Condition of Foot) [1 of 4]

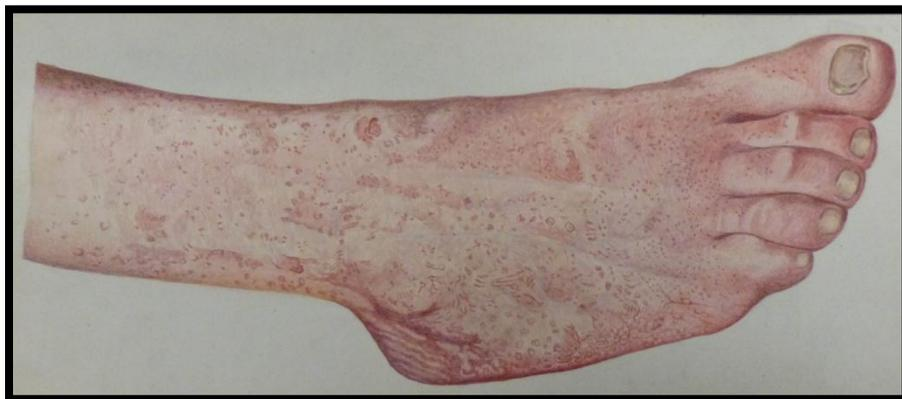

00034: Lymphoblastic Erythrodermia (Skin Condition of Arm and Hand) [2 of 4]



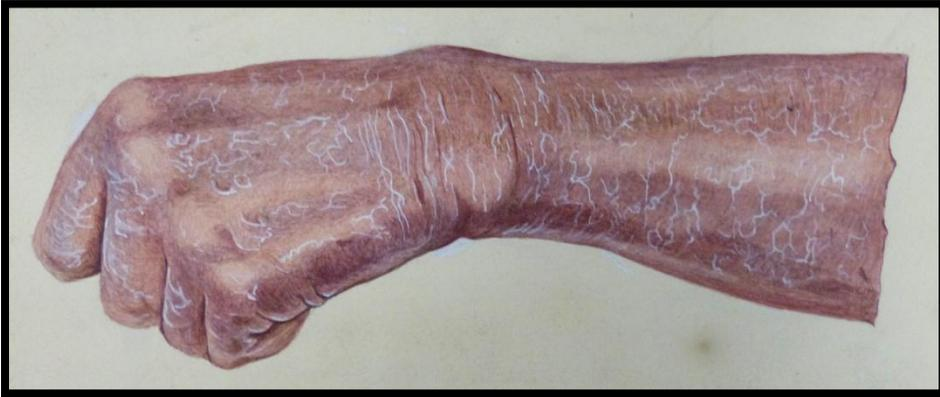

00035: Lymphoblastic Erythrodermia (Skin Condition of Arm, Upper Torso, and Face) [3 of 4]



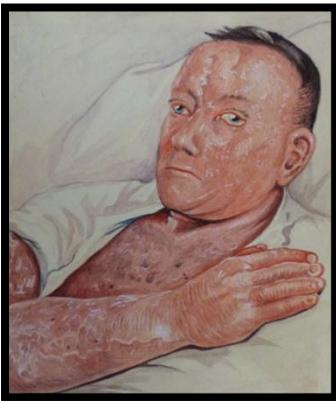

00036: Lymphoblastic Erythrodermia (Skin Condition of Head and Chest) [4 of 4]





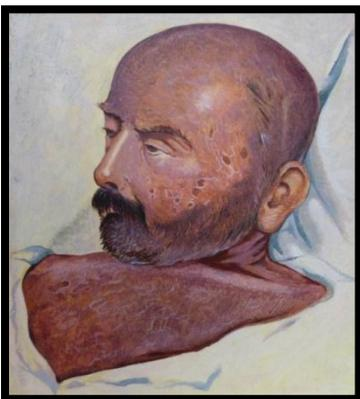

## Box 021: Misc. Unknown Artists, Oversized [1 of 2]

00001: Extensive Debrided Wound of Knee, w/ Drainage Tubes, Sgt. Wm James; 328<sup>th</sup> Inf;; 1918



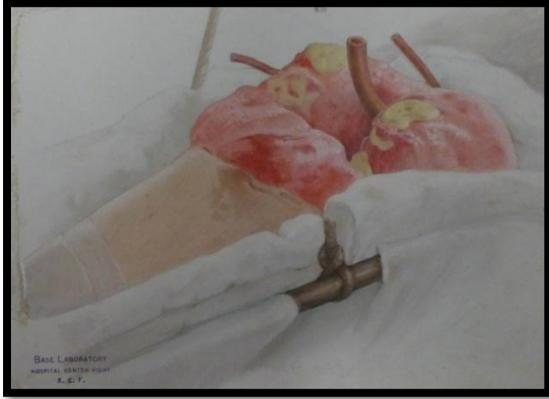

00002: Penetrating Facial Wound, Cheek



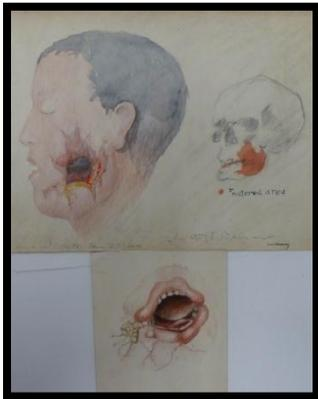

00003: High Explosive Shell Wound of Face, Pvt. Alex G. Nesbit, AEF, 10/9/18





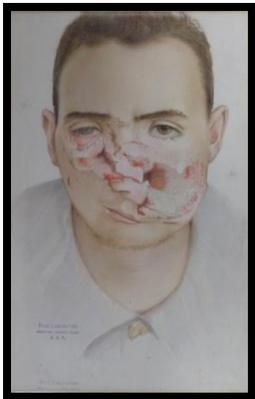

00004: GSW High Explosive of Face, Pvt. Alex G. Nesbit, AEF, 10 29/18



00005: Powder Burns Due to Explosion of Hand Grenade, AEF, 9/28/18

00006: Mustard Gas Burns of Body, AEF, n.d.





00007: Mustard Gas Burns to Scrotum on 16<sup>th</sup>, 17<sup>th</sup> and 22<sup>nd</sup> Days, B.R. Harris, AEF, France, 10/3-4-9/18



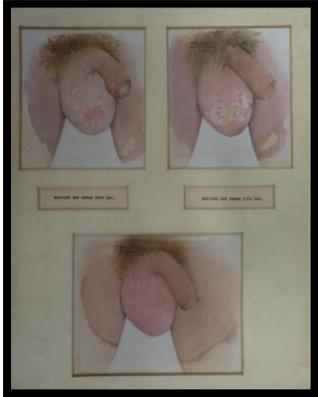

00008: Gas Gangrene of Leg from Postmortem Specimen, Sent to lab, AEF, Vichy



00009: 2<sup>nd</sup> Degree Mustard Gas Burns of Left Shoulder and Arm, Pvt. Chas. W. Quinnelly, AEF, 10/11/18





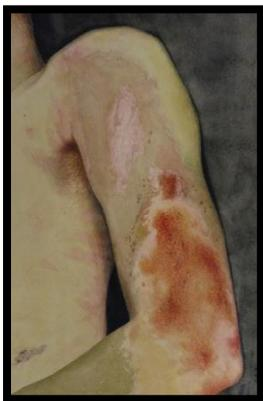

00010: Gas Gangrene, Foot-Gunshot Wound, Acc #2934



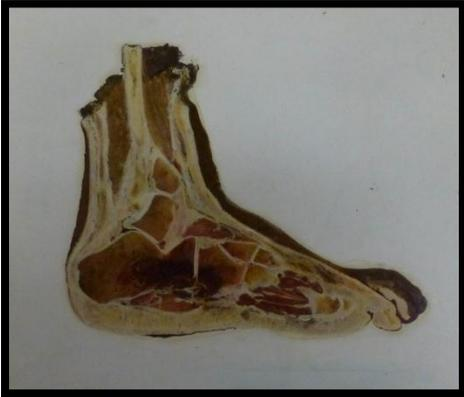

00011: Bullet Wound of Lower End of Left Thigh Bone (Femur), AFIP #613451-3





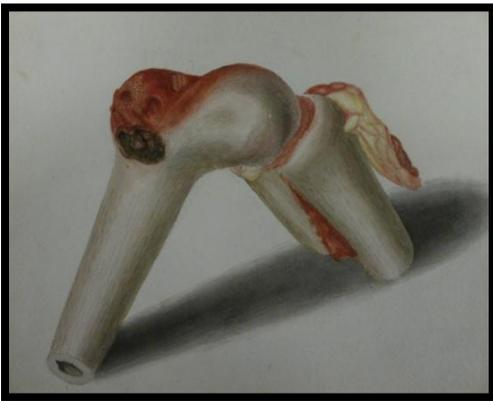

**Box 022: Misc. Unknown Artists, Oversized [2 of 2]**

00001: Myeloma—Multiple, Two Ribs and Cross Section of Humerus, Acc #16723



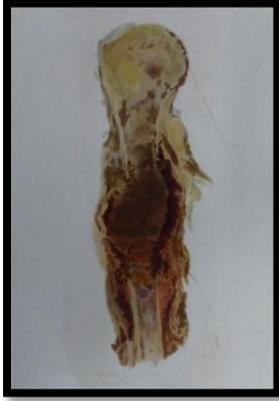

00002: Multiple Myeloma, Acc #16723



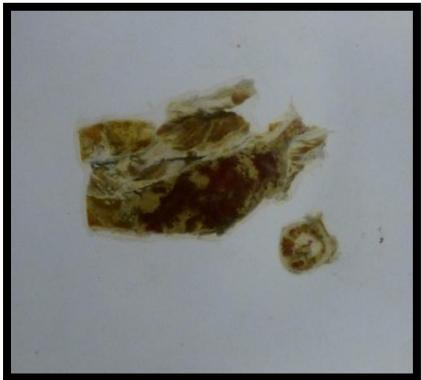

00003: Myeloma-Multiple, Femur, Vertebra and Humerus, Acc #16723





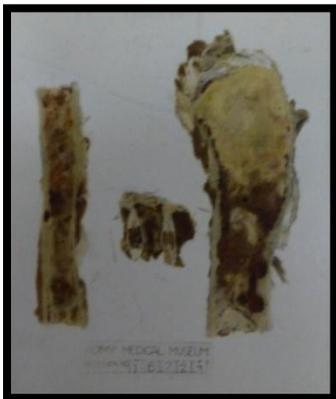

00004: Myeloma-Multiple, Femur, Spontaneous Fracture, Acc #16723



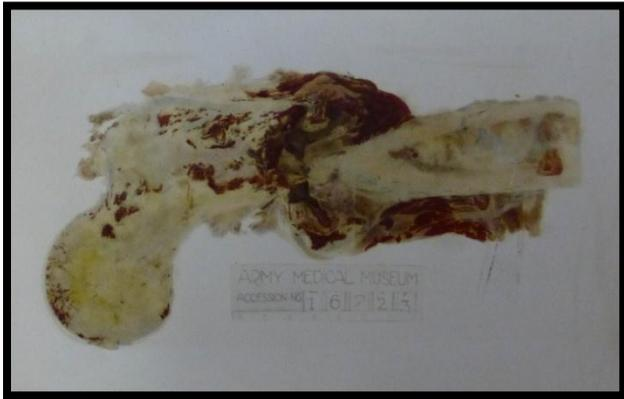

00005: Streptothricoses Nocardioses, Chicken Vertebra in Right Inferior Bronchus, Acc #17787



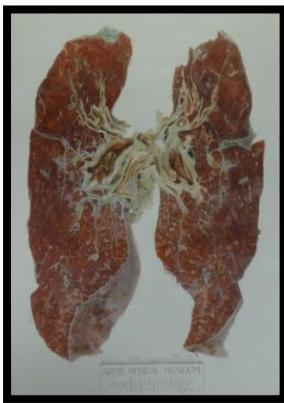

00006: Heart—Vegetatious, Acc # 20093





00007: Heart, No additional Information



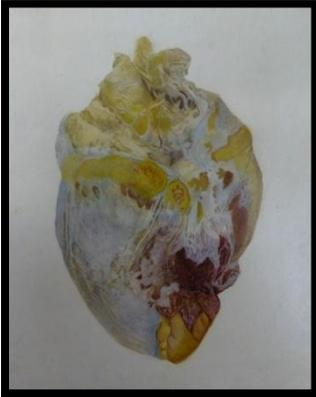

00008: Possible Heart, Unidentified



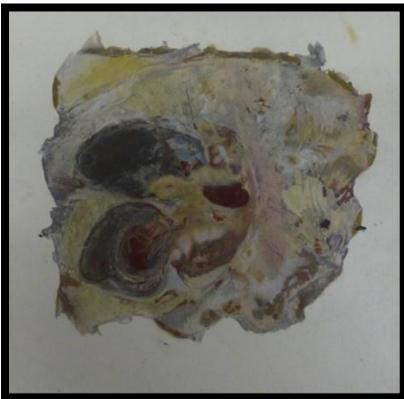

00009: Carcinoma of Lung





00010: Tumor, Unknown



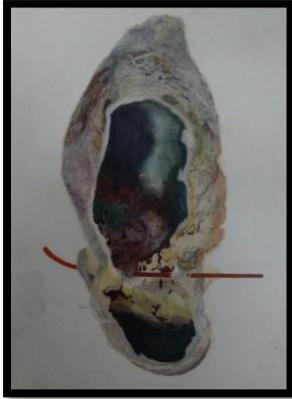

00011: Laceration, Hemorrhage



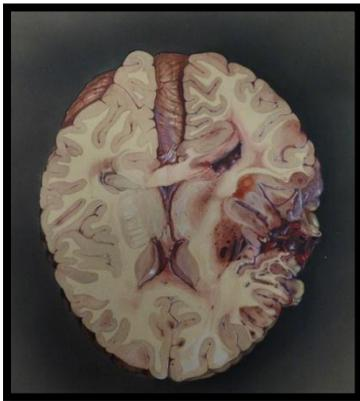

00012: Meningioma





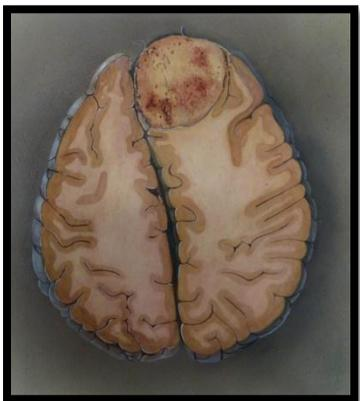

## SERIES 003: POST-WORLD WAR I ILLUSTRATIONS

### Box 023: Mildred G. Burrage, Halloran General Hospital

00001: Osteomyelitis, Chronic Ethmoids, PFC Menzo M. Burt, May 1945, #1



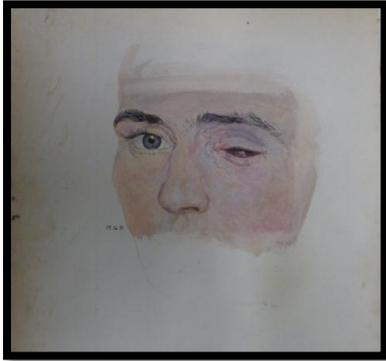

00002: Right Eye Developed Growth, Glass Sphere Implanted, PFC Buddy G. Sharp, March 1945, #2



00003: Appearance Following Plastic Operation on Left Upper Lid, PFC Menzo M. Burt, June 1945, #3





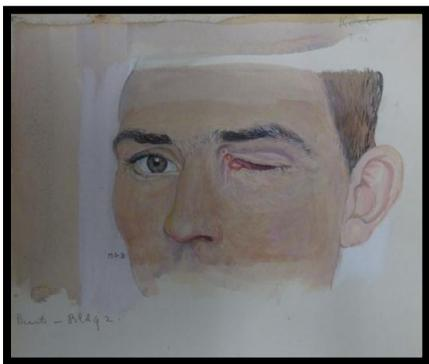

00004: Preoperative Appearance with Conformer, Pvt. Kenneth C. Johnson, April 1945, #4



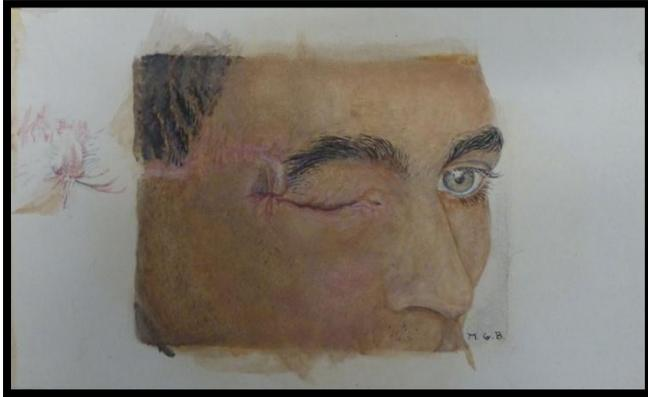

00005: Excision of Scar and Reattachment of Inner Canthus, POW Fassbender, Aug. 1945, #5



00006: Preoperative Appearance with Conformer, Pvt. Kenneth C. Johnson, April 1945, #6





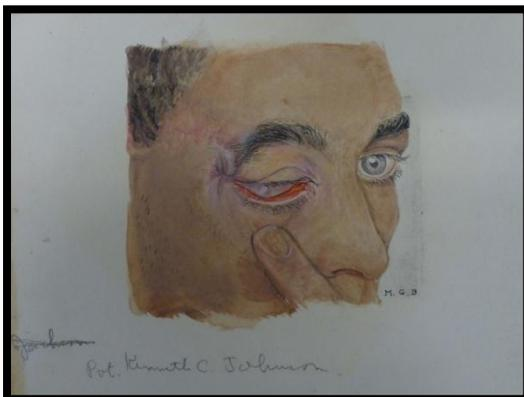

00007: Pupil Ectopic Displaced Upward, Cpl. Alfons Frese, Jan 1945, #7a



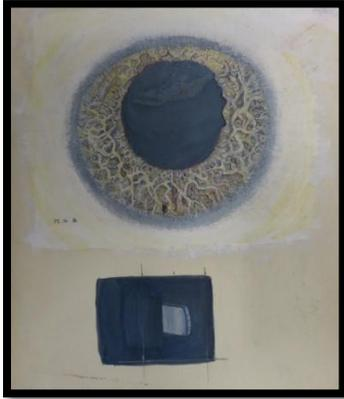

00008: Postoperative Appearance with Plastic Eye, Pvt. William Watson, June 1945, #7

00009: Preoperative Appearance with Glass Eye, PCT William Watson, April 1945, #8





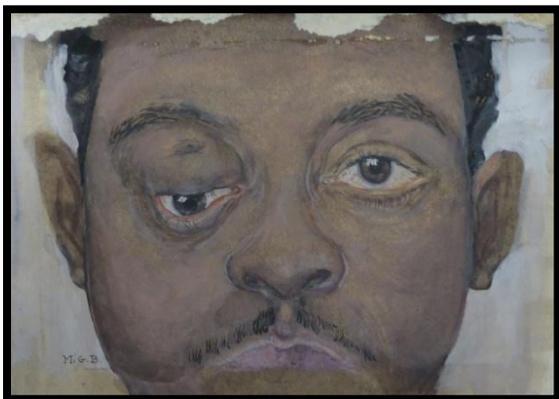

00010: Repair of Lower Lid, Cartilage Implant, Sgt. Joseph J. Kelly, Jan. 1945, #9



00011: Depressed Fracture of Orbit, Preoperative Appearance with Glass Eye, Jan 1945, #10

00012: Mucous Membrane Excised, Cilia Transplantation, PFC Carmine A Botti, July 1944, #11





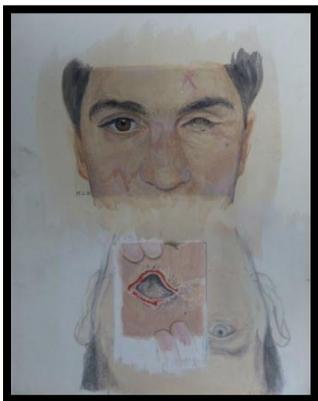

00013: Severe Laceration of Eyelid Repaired, Sgt. Joseph J. Kelly, March 1945, #12



00014: Cicatricial Epicanthus, Sgt. George Riviere, April 1945, #13



00015: Cartilage Implant of Floor of Left Orbit, Pvt Michael E. Kane, march 1945, #14





00016: Epithelialization of Anterior Lens, Cpt. Edward L. Hoffman, Nov. 1945, #15



00017: Scissor Injury to Eye, Enucleation, Preoperational, PFC Armand Scanzillo, June 1945, #16



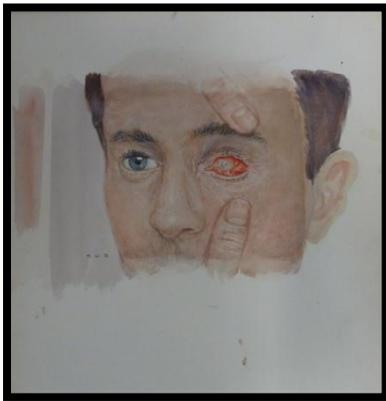

00018: Preserved Cartilage Implant, Floor of Orbit, Postoperative, Raymond B. Roberts, July 1945, #17

00019: Enucleation, Preoperative Appearance with Plastic Eye, Raymond B. Roberts, June 1945, #18



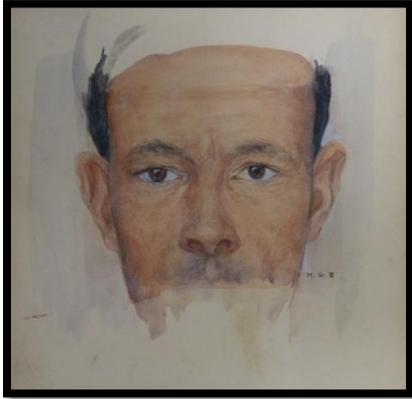

00020: Entropion, Canaliculi, Philip Emerson, 1944, #19



00021: Cut Over Right Eye, No Additional Information, #20

## **Box 024: Cleare and Dorne**

**Illustrations by Helene Cleare, Mc Cornack General Hospital:**

00001: 9<sup>th</sup> Rib Cartilage Graft Wired in Place, Pt: 2<sup>nd</sup> Lt. Richard Coire, 2/18/46, #12



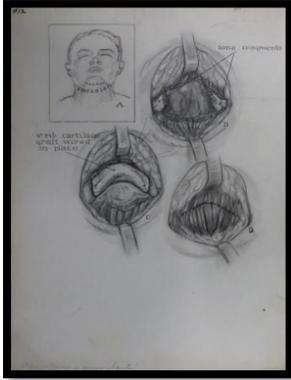

00002: Defect of Medial Side of Left Leg, Hinge Flap, Split Graft, Pt: Capt. Lukats, 12/15/46, #13

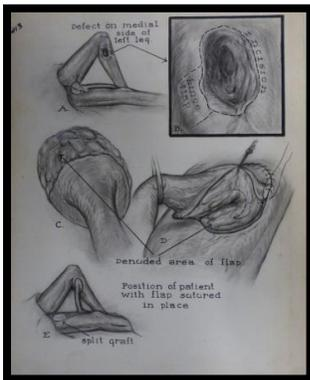

00003: Cross Section Showing Flap and Tube Sutured in Place, Pt. Capt. Peters, 10/20/46, #15

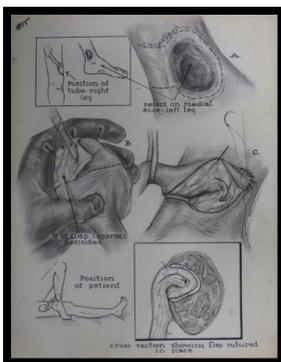

00004: Undermining for Dermal Graft, Fascia Strip, Prosthesis, Pt: Lawrence Stabley, 10/15/46, #31



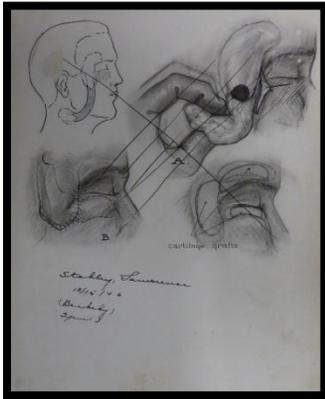

00005: Heel of Tube/Split Graft of Face, Unknown Patient, n.d., #63

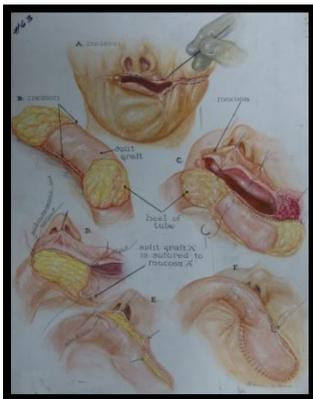

00006: Undermine under Cartilage, Incisions and Split Graft, Unknown Patient, n.d., #72



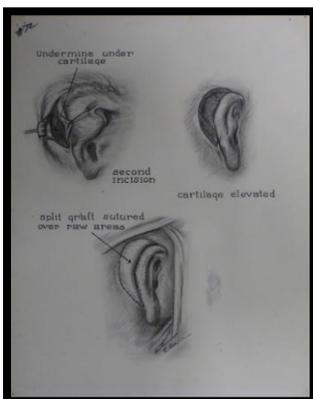

00007: Hair Line Incision, Position of Cartilage, Unknown Patient, n.d., #73



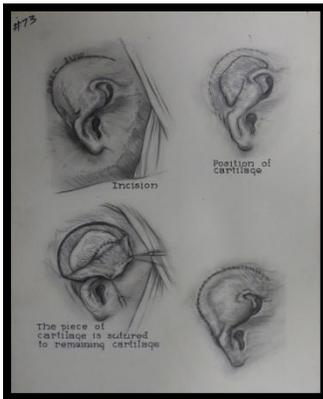

**Illustrations by Albert Dorne:**

00008: Surgical Scene, Operating Room



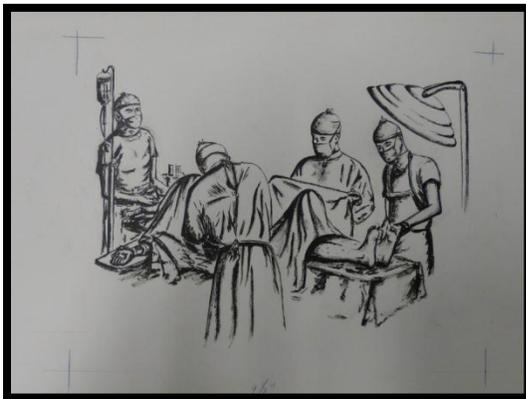

00009: Two Soldiers Tending to Wounded Comrade





00010: Soldier with Wound to the Arm



00011: Red Cross Medics Caring For Soldiers



00012: Soldier with Leg Wound Receiving Treatment in the Field





00013: Soldier Sprinkling Powder on Arm Wound



00014: Soldier Bandaging Arm Wound



00015: Soldier with Abdominal Wound Bandaged





00016: Soldier with Chest Wound Bandaged



00017: Soldier Receiving Sulfanilamide Treatment for Chest Wound



00018: Soldier Bandaging Own Leg Wound





00019: Soldier with Leg Wound Awaiting Treatment



## **Box 025: Gibbons**

**Illustrations by June Gibbons @ McCornack General Hospital:**

Note: the finding aid below only includes only a representative sample of images.

00001: Revision Flap on Neck, Paul W. Hah, 2/11/47, Working Drawings



00002: Reconstructing Chin, Paul Hahn, Case History and Drawing [1 of 3]

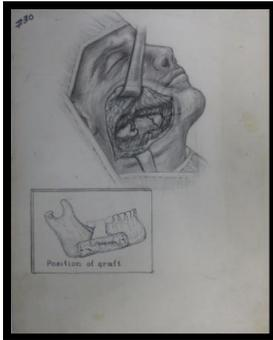

00003: Reconstructing Chin, Two Thirds of Lower Lip and Mandible, Paul Hahn, Drawing [2 of 3]

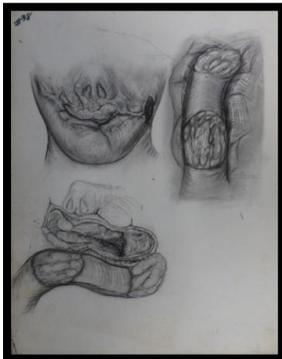

00004: Revision Flap on Neck and Chin Dermefacial Fat Graft, Paul Hahn, 2/11/47, Plate [3 of 3]



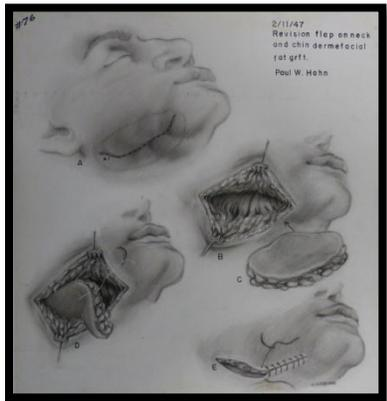

00005: Flap Shift Left Thigh, Raymond Kujala, 2/17/47, Working Drawings

00006: Flap Shift Left Thigh, Raymond Kujala, 2/17/47, Plate 1 [1 of 2]

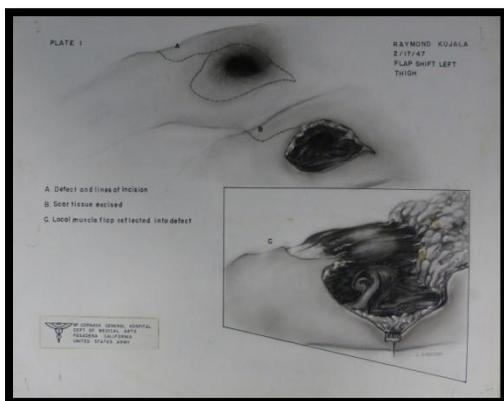

00007: Flap Shift Left Thigh, Raymond Kujala, 2/17/47, Plate 2 [2 of 2]



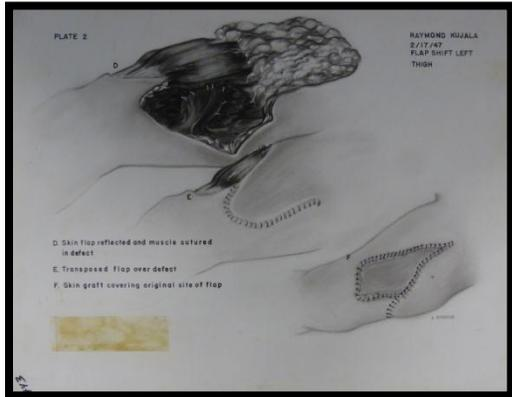

00008: Proximal and Distal Tibiofibular Arthrodesis, William A. Nash, 2/18/47, Working Drawings



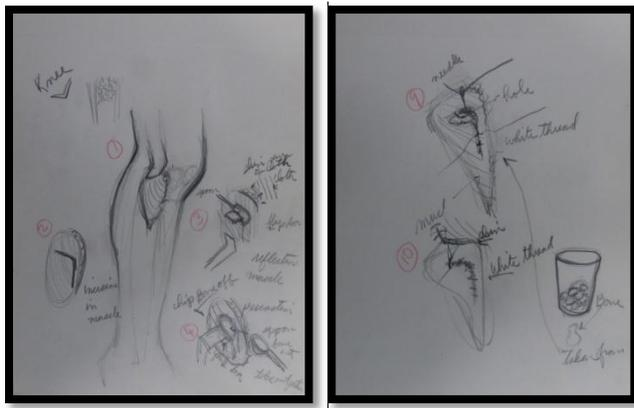

00009: Arthrodesis of Tibio Astragalar Joint, Wm. S. Reid Jr., 2/21/47, Working Drawings



00010: Arthrodesis of Tibio Astragalar Joint, Wm. S. Reid Jr., 2/21/47, Case History and Plate 1 [1 of 2]



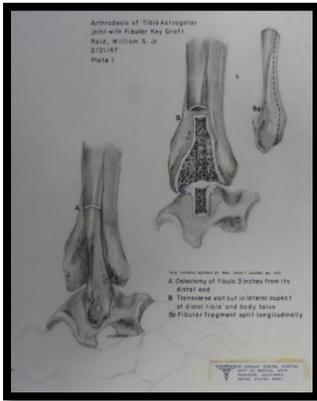

00011: Arthrodesis of Tibio Astragalar Joint, Wm. S. Reid Jr., 2/21/47, Plate 2 [2 of 2]

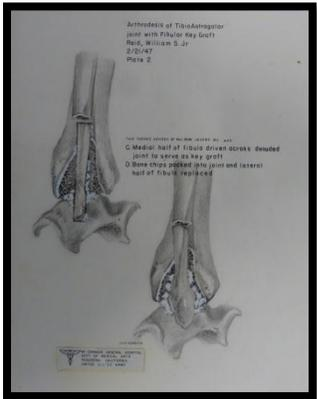

00012: Osteotomy, Bone Graft, Jack Holopoff, 2/25/47, Working Drawings

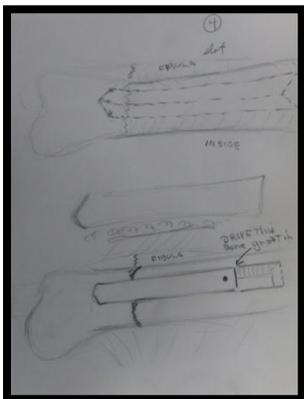

00013: Osteotomy, Bone Graft of Tibia, Jack Holopoff, 2/25/47, Case History and Plate 1 [1 of 2]



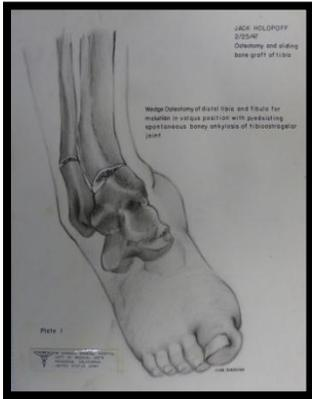

00014: Osteotomy, Bone Graft of Tibia, Jack Holopoff, 2/25/47, Plate 2 [2 of 2]

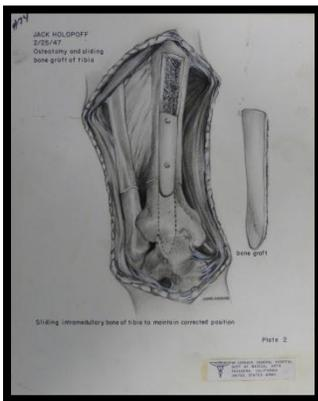

00015: Vitallium Cup Arthroplasty, Carl R. Grimm, 3/7/47, Working Drawings

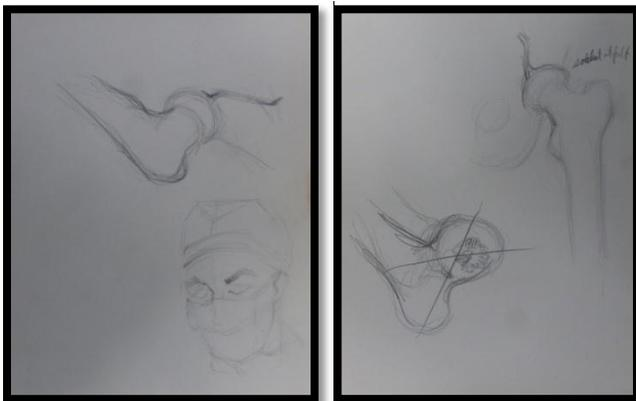

00016: Vitallium Cup Arthroplasty of Hip, Carl Raymond Grimm, 3/7/47, Plate 1 [1 of 2]



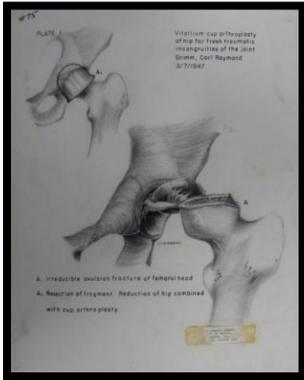

00017: Vitallium Cup Arthroplasty of Hip, Carl Raymond Grimm, 3/7/47, Plate 2 [2 of 2]

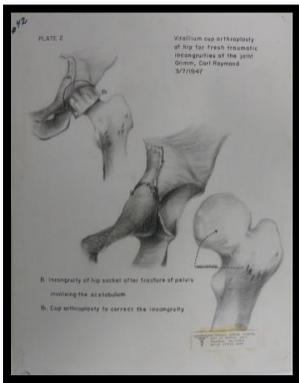

**Box 026: Garnet W. Jex**

00001: Background Information for Garnet W. Jex

00002: Hernia of Ileum, 1925, Acc #23070, Item #1-2



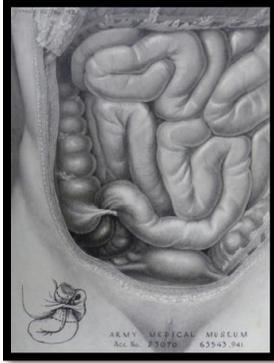

00003: Cystitis Granulosa, 1917-19, Item #2-2

00004: Ureteral Orifice, 1917-19, Item #3-2

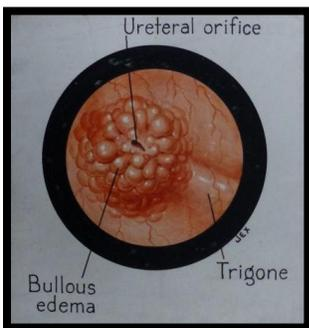

00005: Intravascular Tubercle, 1925, Item #4-2



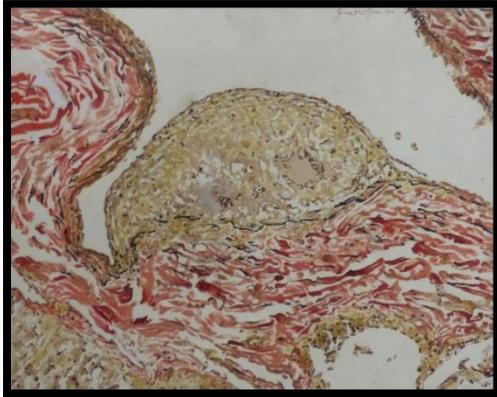

00006: Anatomical Relations of Muscles and Internal Condyle, Col. Keller's Knee, 1925, Item # 5-2

00007: Col. Keller's Knee: Tendons Ready for Passage, 1926, Item # 6-2

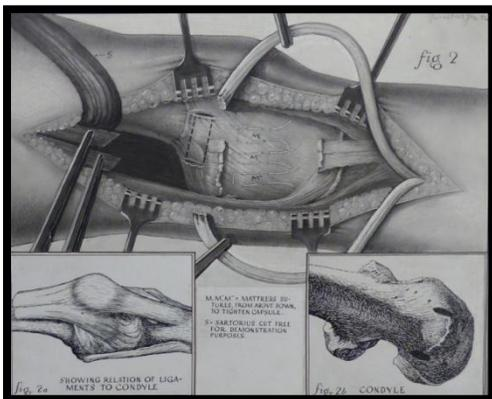

00008: Col. Keller's Knee: Tendons Passed Through and Sutured, 1926, Item #7-2



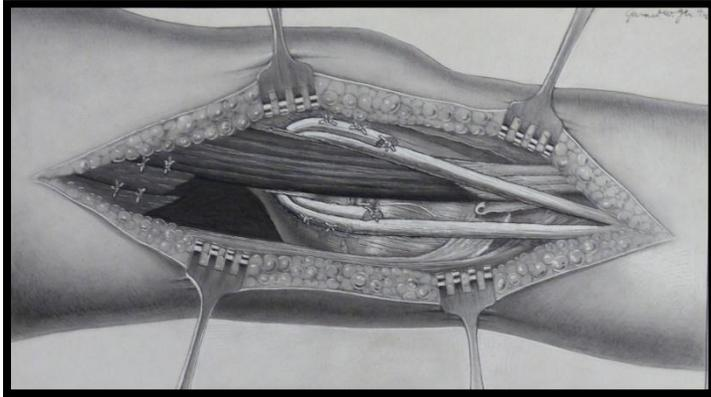

00009: Notes and Sketches on Knee Case Series, Item #8-2



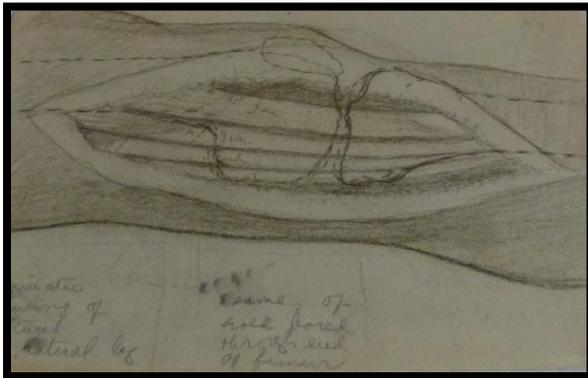

00010: Tunnel Graft Illustrated, 4 Boards, 1917-19, Item #9-2





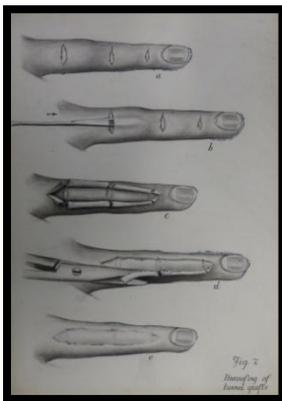

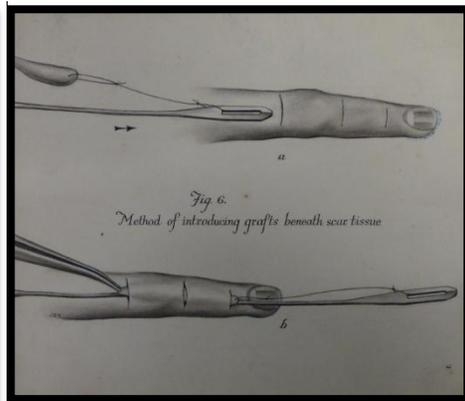

00011: Hematochromatosis, 1924, Acc # 19834, Item #10-2



00012: Adenocarcinoma of Lung, Acc #21203, Walter Reed Hospital, Nolan, 1923-24, Item #2-1



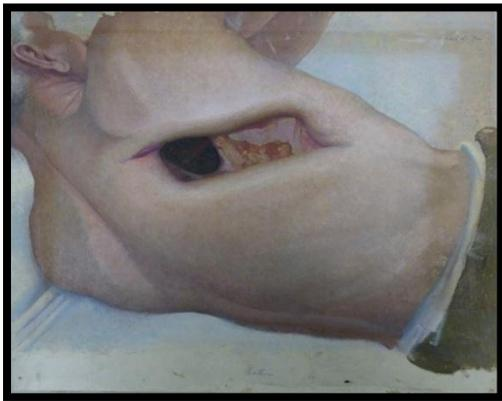

00013: Adenocarcinoma of Lung, Acc #21203, Walter Reed Hospital, Nolan, 1923-24, Item #3-1





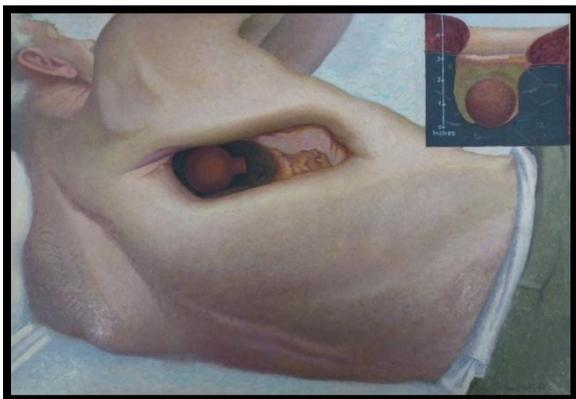

00014: Adenocarcinoma of Lung, Acc #21203, Walter Reed Hospital, Nolan, 1923-24, Item #4-1



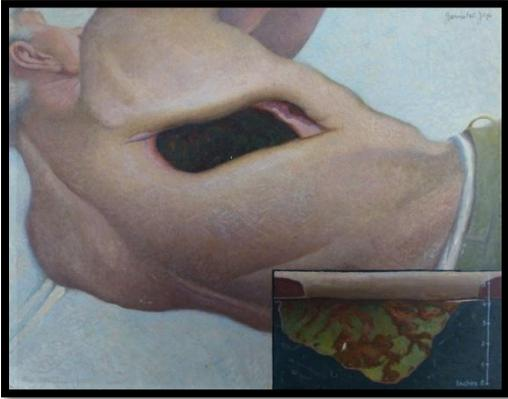

00015: Inguinal Hernia, Neg. No. 42939, 1926, Figure 1



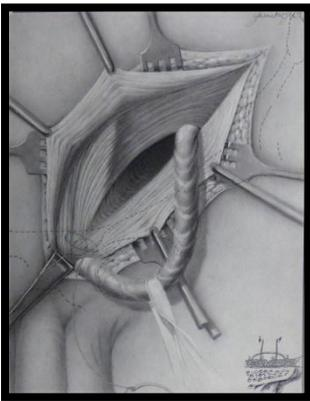

00016: Inguinal Hernia, Neg. No. 42939, 1926, Figure 2

00017: Inguinal Hernia, Neg. No. 42939, 1926, Figure 3



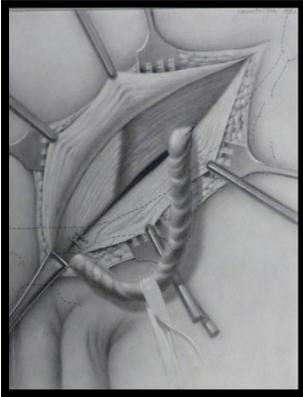

00018: Notes on Inguinal Hernia, Sketches and Photographs

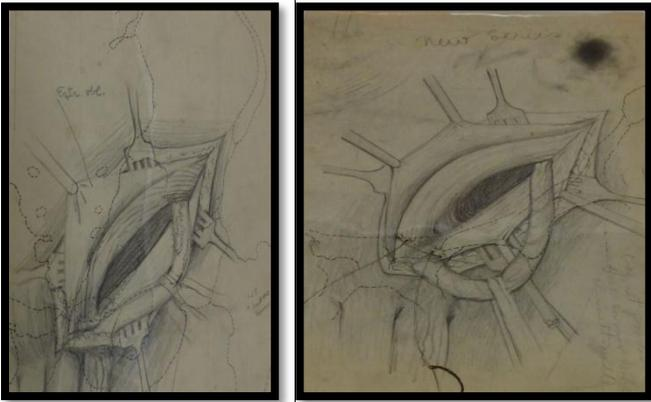

00019: Unidentified Surgical Procedure, Col. Herbert Williams, Acc #32645, 1917-19

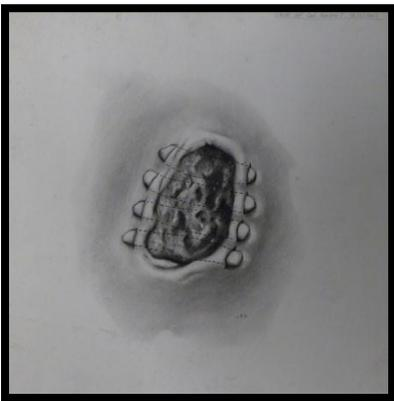

00020: Surgical Repair of Arm, Lt. Maxwell Balfour, Acc #32644, 1917-19



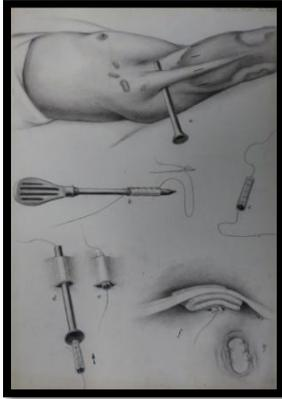

00021: Oral Surgery, Neg. No. 42957, 1926



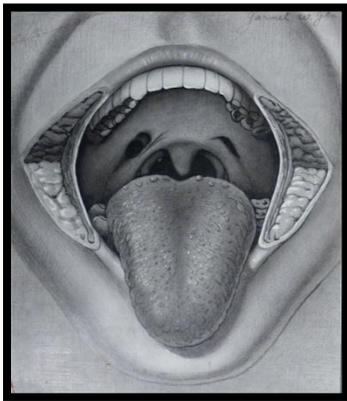

00022: Skin Pigmentation, Mr. Silverman @ Georgetown University Hospital, Jan-Feb 1932

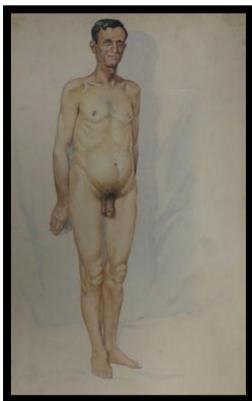

## **Box 027: Tom Jones**

Note: includes a reprint of the article "Via Optica," by Jones, and some duplicate negatives and slides

00001: #1—Cancer of the Bladder



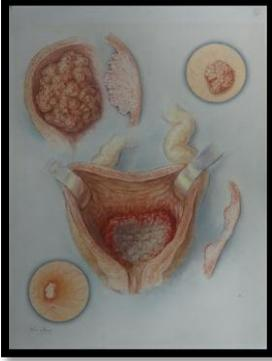

00002: #2—Osteogenic Carcinoma



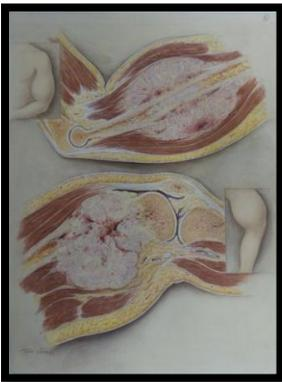

00003: #3—Carcinoma of the Colon





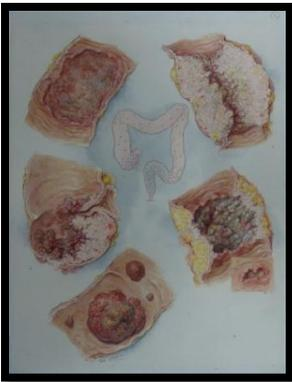

00004: #4—Cross-section of the Stomach



00005: #5—Paovarian Cysts



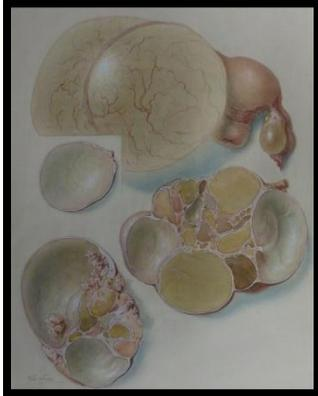

00006: #6—Gangrene of Foot





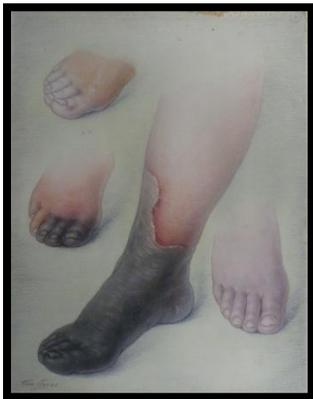

00007: #7—Varicose Veins



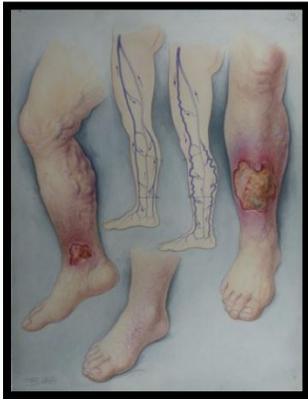

00008: #8—Ovarian Tumors



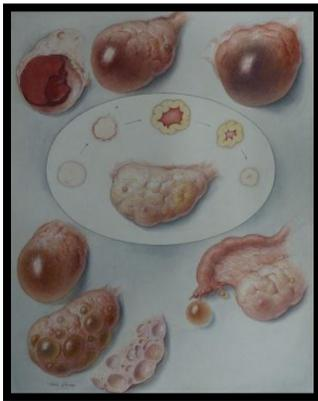

00009: #9—Uterus, Tumor





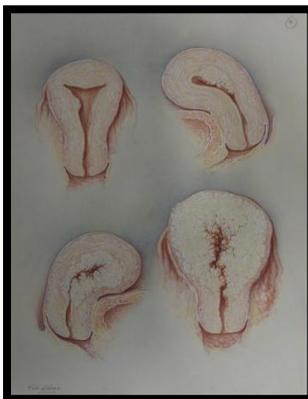

00010: #10—Renal Calculi



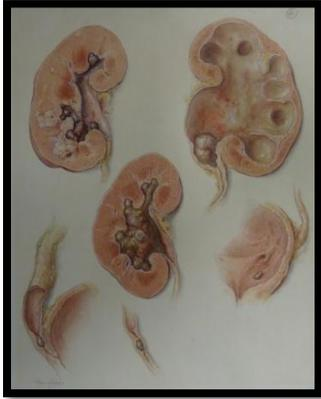

00011: #11—Intestinal Obstruction



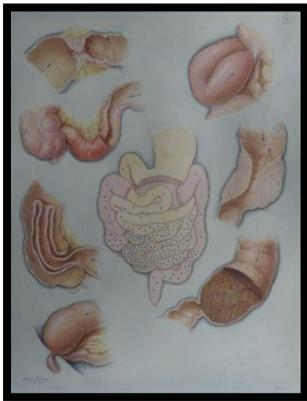

00012: #12—Gastric Ulcer

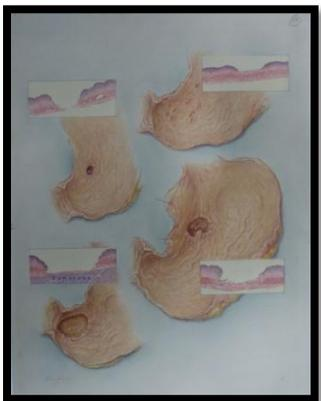

00013: #13—Malignant Tumors of the Kidney



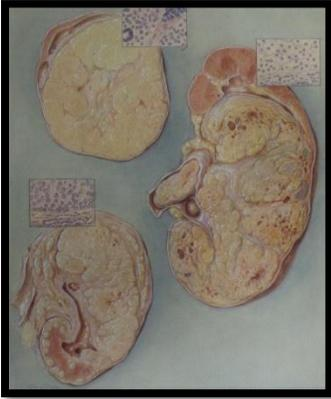

00014: #14—Dissection of Thyroid



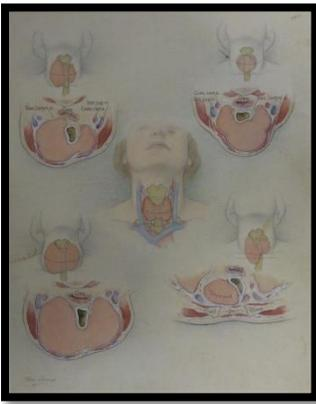

00015: #15—Malignant Tumors of Thyroid

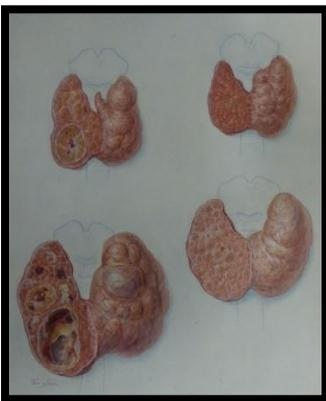

00016: #16—Benign Prostatic Hypertrophy



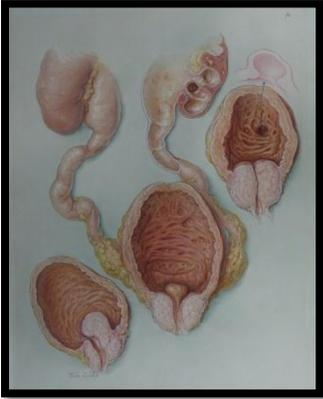

00017: #17—Renal Tuberculosis



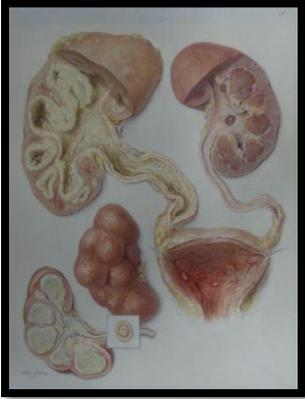

00018: #18—Carcinoma of the Mouth





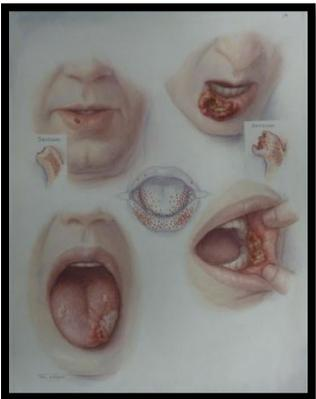

00019: #19—Appendix



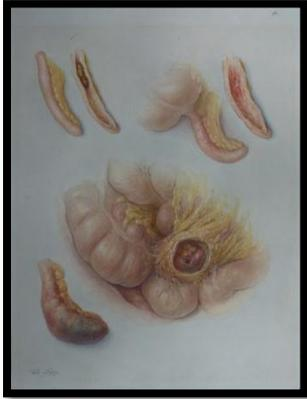

00020: #20—Vagina

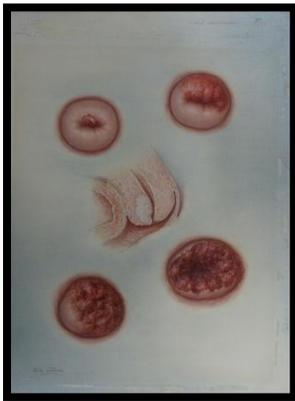

00021: No #--Ulcer of Duodenum





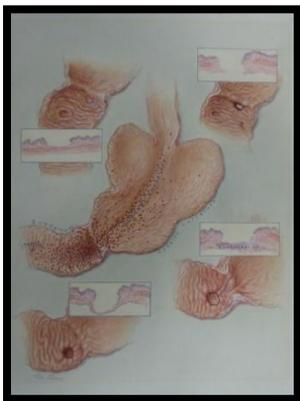

00022: No #-Intestinal Obstruction



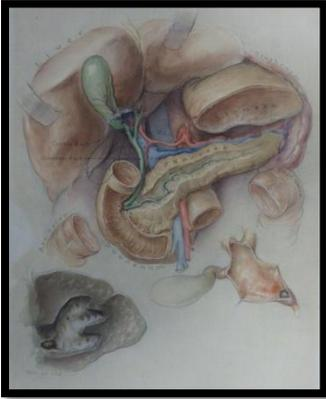

00023: No #-Salpingitis (Gonorrhea)

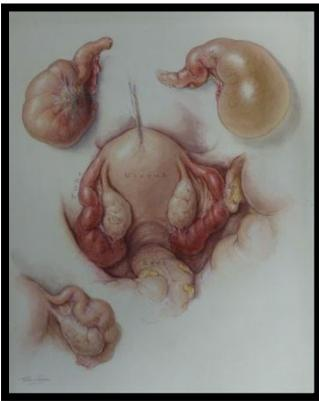

00024: No #-Intestinal Tumor





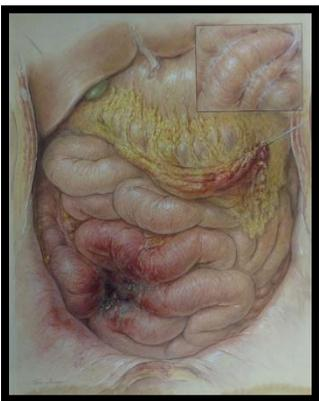

00025: No #--Fibromyoma





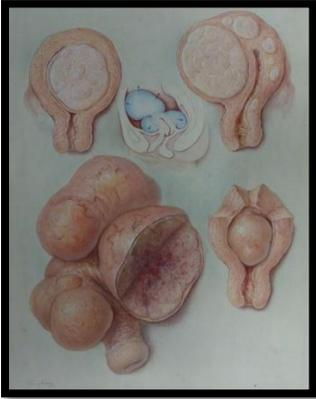

## **Box 028: Frank H. Netter's Drawings of Diseased Lungs:**

00001: Primary Infection with the Tubercle Bacillus



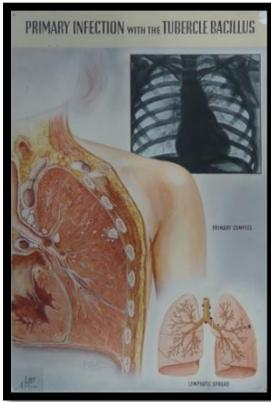

00002: Sarcoidosis

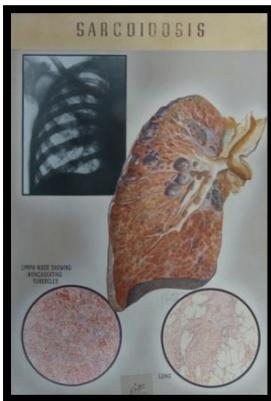

00003: Cancerous Abscess

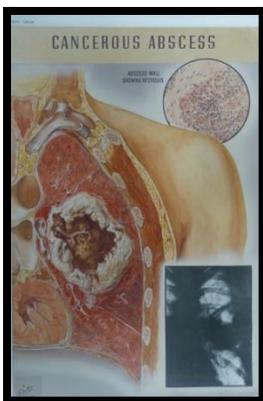

00004: Lymphangitic Cancer



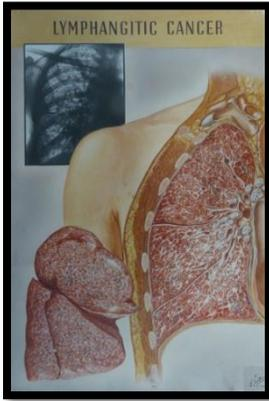

00005: Metastatic Cancer in the Lungs



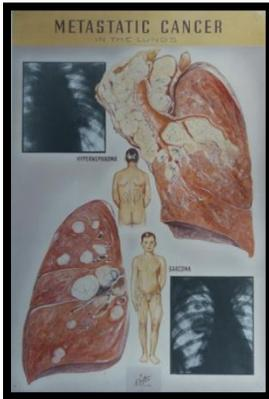

00006: Pulmonary Infarction

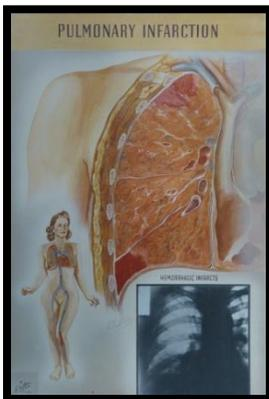

00007: Hodgkin's Disease



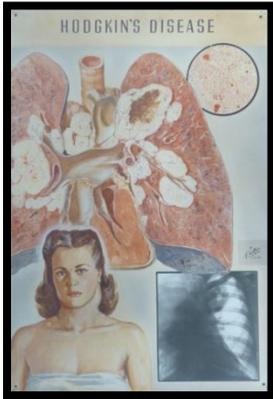

00008: Chylothorax

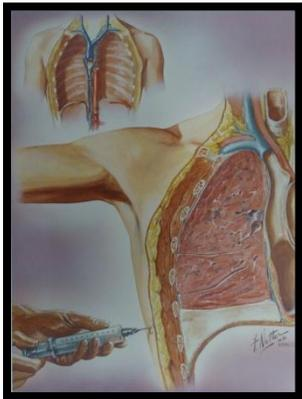

00009: Massive Collapse (Atelectasis)

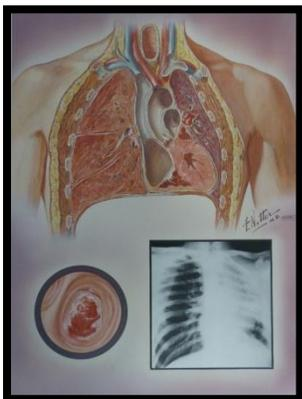

### 00010: Pulmonary Vessels and Bronchi



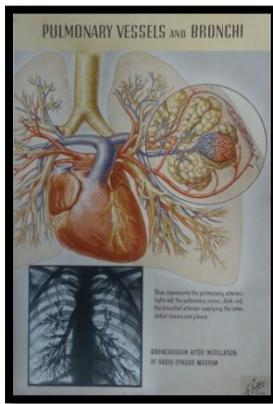

### 00011: Complicated Thoracic Cage Injuries

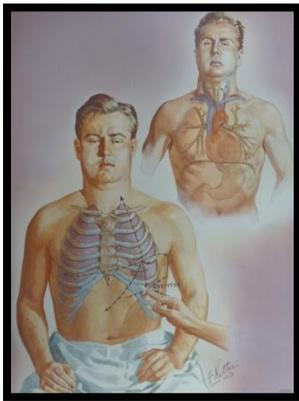

### 00012: Bronchiectasis





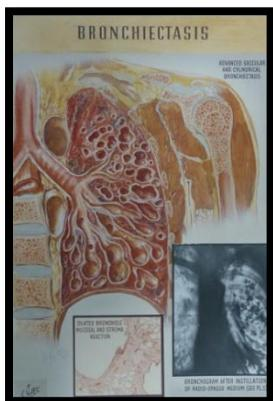

00013: Emphysema



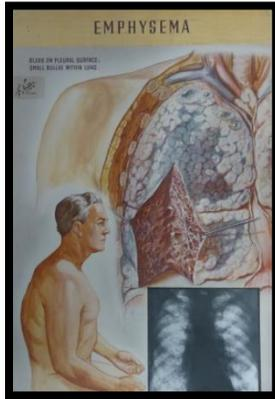

00014: Cancer of Bronchus

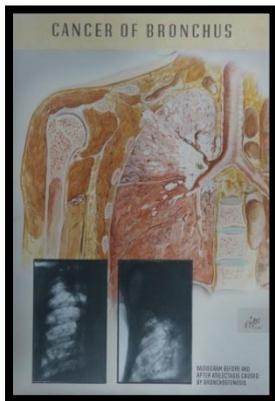

00015: Arteriosclerotic Disease of the Heart and Aorta

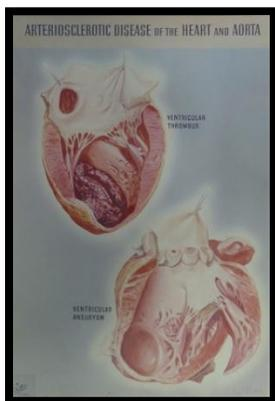

00016: Cystic Disease



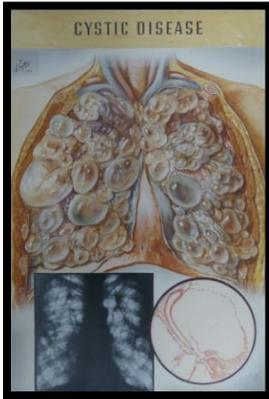

00017: Apical Cancer





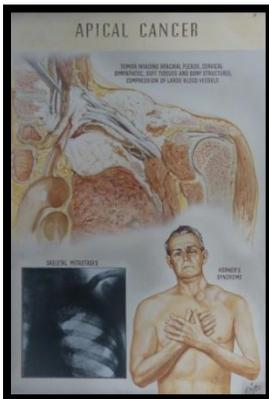

**Box 029: A.N. Simpkin**

00001: Battlefield Scene with Wounded Soldiers at Bombed-out Building [1 of 2]



00002: Battlefield Scene with Medical Personnel at Bombed-out Building [2 of 2]



00003: Soldier Kneeling with Wounded Arm Bandaged





00004: Soldier Lying Prone with Head Bandaged and Bleeding



00005: Soldier with Facial Wound and Medical Kit



00006: Soldier Lying Prone with Head Bandaged





00007: Soldier Dressing Own Arm Wound



00008: Soldier with Arm Wound Opening Medical Kit



00009: Soldier Holding Bandage to Wounded Arm





00010: Soldier Taking Medication



00011: Medics Tending to Wounded Soldiers [2 Illustrations]



00012: Medics Tending to Wounded Soldiers [4 Illustrations]





00013: Soldier Huddled Under Blanket with Rifle

## **Box 030: Woodrow Wilson @ Mc Cornack Hospital**

Note: Due to the large number of illustrations in this box, the finding aid only includes a representative sample below.

00001: Amputation, Long Finger, Charles M. Acebo, 1/7/47, Working Drawings



00002: Amputation, Long Finger Stump and Plastic Revision, Charles M. Acebo, 1/7/47

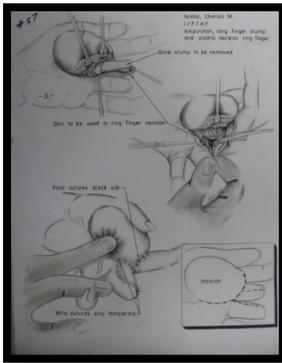

00003: Primary Anastomosis of the Sigmoid Colon and Rectum, Arthur Gould, 1/10/47, Plate 1 [1 of 2]

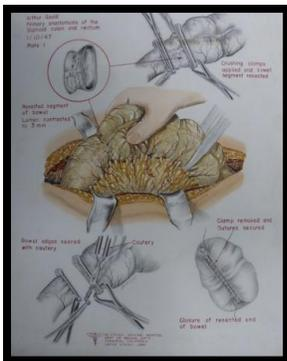

00004: Primary Anastomosis of the Sigmoid Colon and Rectum, Arthur Gould, 1/10/47, Plate 2 [2 of 2]



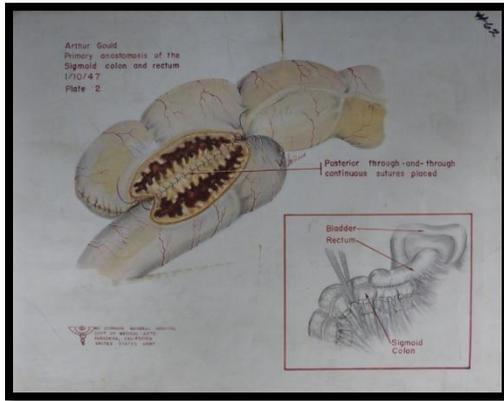

00005: Division T-E Direct Pedicle, Ernest L. Spani, 1/10/47, Plate 1 [1 of 2]

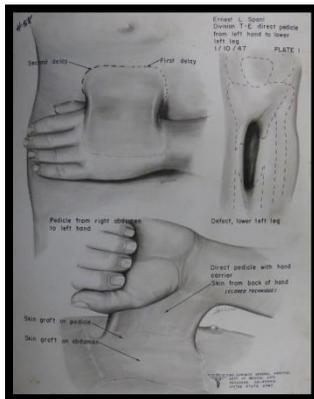

00006: Division T-E Direct Pedicle, Ernest L. Spani, 1/10/47, Plate 2 [2 of 2]

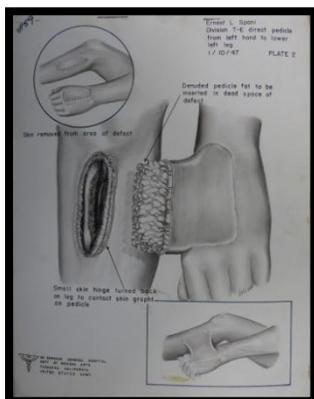

00007: Reconstruction of Vestibule, Arthur Peterson, 2/7/47, Working Drawings



00008: Reconstruction of Vestibule, Arthur Peterson, 2/7/47, Case History and Drawing

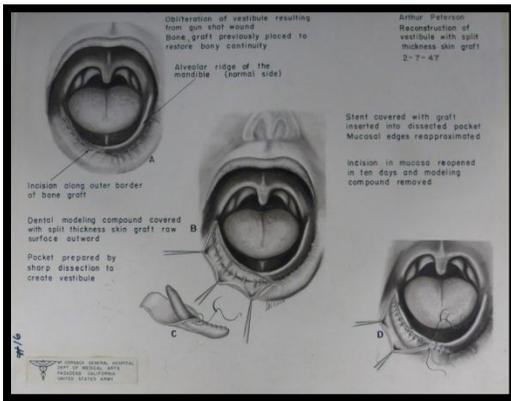

00009: Arthrodesis, Distal and Proximal Tibio-Fibular Joint, Gaile Hallowell, 2/11/47, Working Drawings

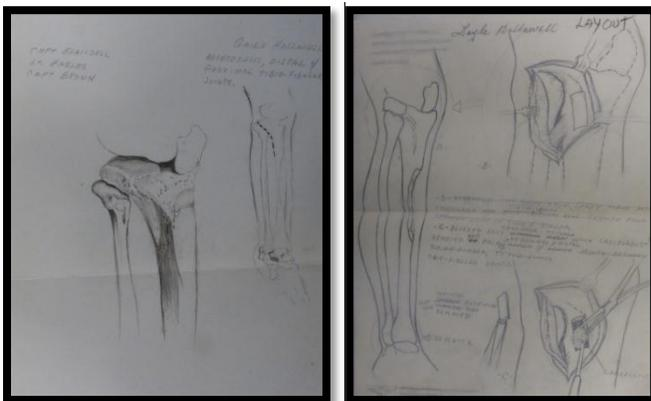

00010: Arthrodesis, Tibio-Fibular Joints, Gaile Hallowell, 2/11/47, Case History and Plate 1 [1 of 2]



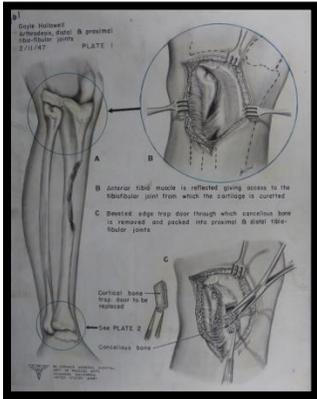

00011: Arthrodesis, Tibio-Fibular Joints, Gaile Hallowell, 2/11/47, Case History and Plate 2 [2 of 2]

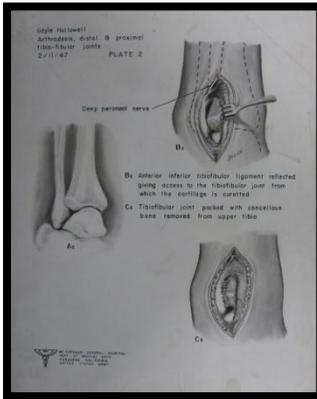

00012: Median Nerve Suture and Tenolysis, Victor Curran, 2/24/47, Working Drawings

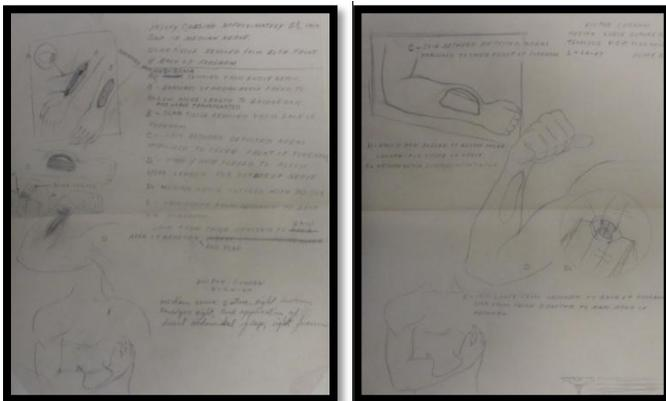

00013: Median Nerve Suture and Tenolysis, Victor Curran, 2/24/47, Case History and Plate 1 [1 of 2]



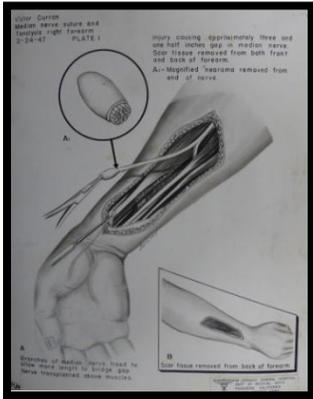

00014: Median Nerve Suture and Tenolysis, Victor Curran, 2/24/47, Plate 2 [2 of 2]

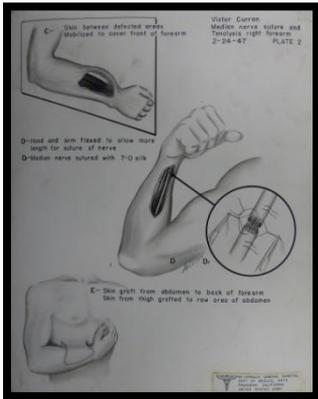

00015: Reposition of Thumb, Carl W. Smith, 2/25/47, Working Drawings

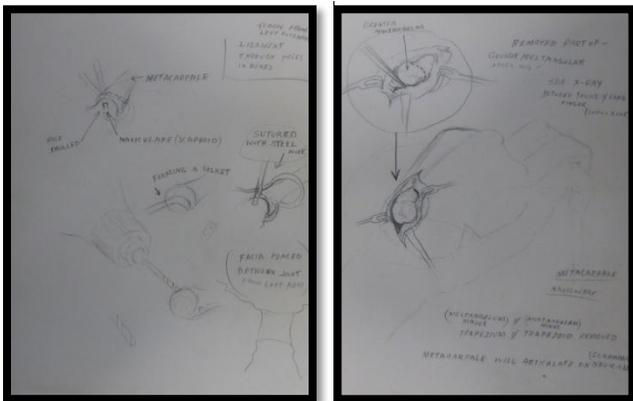

00016: Reposition of Thumb. Carl W. Smith, 2/25/47, Case History and Plate 1 [1 of 2]



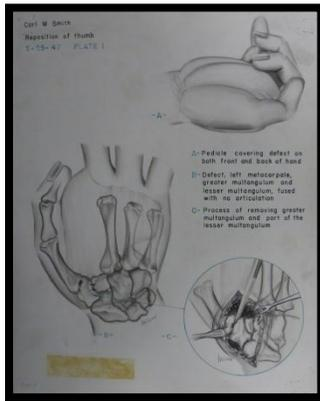

00017: Reposition of Thumb. Carl W. Smith, 2/25/47, Plate 2 [2 of 2]

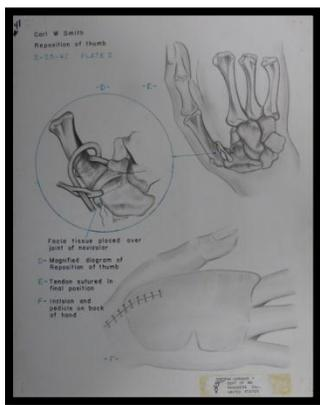

00018: Tendons of Fore and Long Fingers Freed, Richard M. Pisano, Feb 1947, Case History and Plate

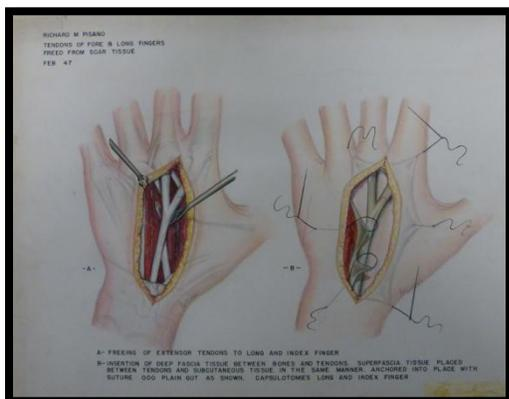

00019: Tendon Graft, Left Hand, Andrew M. Ding, March 1947, Case History and Plate 1 [1 of 2]



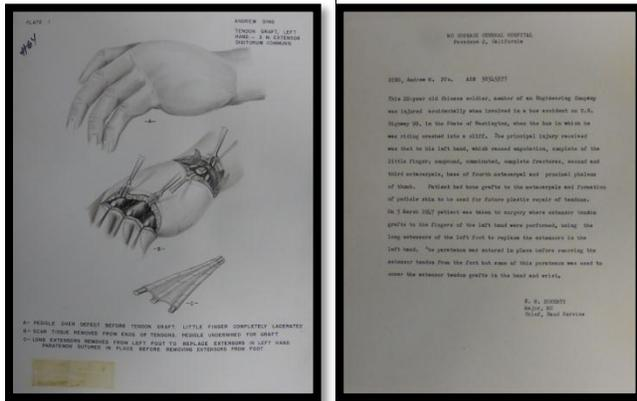

00020: Tendon Graft, Left Hand, Andrew M. Ding, March 1947, Plate 2 [2 of 2]



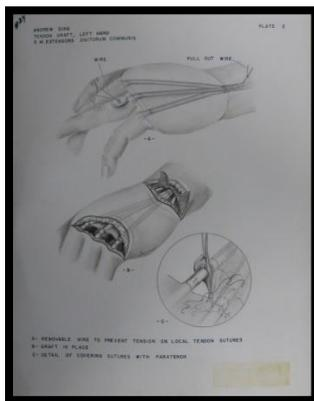

00021: Stripping of Intrinsic Muscle, Left Hand, Claude D. Jackson, Case History, Drawings, and Plate

00022: Reconstruction of Face, Ralph Benaventa, April 1947, Working Drawings

00023: Reconstruction of Face, Lawrence L. Anglin, April 1947, Plate 1 [1 of 5]

00024: Reconstruction of Face, Lawrence L. Anglin, April 1947, Plate 2 [2 of 5]

00025: Reconstruction of Face, Lawrence L. Anglin, April 1947, Plate 3 [3 of 5]

00026: Reconstruction of Face, Lawrence L. Anglin, April 1947, Plate 4 [4 of 5]

00027: Reconstruction of Face, Lawrence L. Anglin, April 1947, Plate 5 [5 of 5]

00028: Resection of Right Condyle, Wilbur D. Terry, May 1947, Working Drawings and Plate

00029: Subtrochantric Osteotomy with Insertion of Newfeld Nail, Barton Henrie, May 1947, Case History, Working Drawings, and Plate

00030: Syme Amputation, Foot, Ferdinand Miglietta, June 1947, Plate 1 [1 of 2]



- 00031: Syme Amputation, Foot, Ferdinand Miglietta, June 1947, Plate 2 [2 of 2]
- 00032: Tubed Pedicle of Thigh, James T. Barnett, Preliminary Drawings
- 00033: Tubed Pedicle of Thigh, James T. Barnett, June 1947, Plate 1 [1 of 6]
- 00034: Tubed Pedicle of Thigh, James T. Barnett, June 1947, Plate 2 [2 of 6]
- 00035: Tubed Pedicle of Thigh, James T. Barnett, June 1947, Plate 3 [3 of 6]
- 00036: Tubed Pedicle of Thigh, James T. Barnett, June 1947, Plate 4 [4 of 6]
- 00037: Tubed Pedicle of Thigh, James T. Barnett, June 1947, Plate 5 [5 of 6]
- 00038: Tubed Pedicle of Thigh, James T. Barnett, June 1947, Plate 6 [6 of 6]
- 00039: Repair of Ruptured Achilles, Phillip C. Starr, Aug 1947 [1 of 3]
- 00040: Repair of Ruptured Achilles, Phillip C. Starr, Aug 1947 [2 of 3]
- 00041: Repair of Ruptured Achilles, Phillip C. Starr, Aug 1947 [3 of 3]
- 00042: Bone Graft from Ilium to Upper Thigh, Theodore C. Fortner, Aug 1947, Plate 1 [1 of 2]
- 00043: Bone Graft from Ilium to Upper Thigh, Theodore C. Fortner, Aug 1947, Plate 2 [2 of 2]
- 00044: Insertion of Tantalum Plate Into Malar, Julious E. Cardel, Sept 1947, Plate 1 [1 of 3]
- 00045: Insertion of Tantalum Plate Into Malar, Julious E. Cardel, Sept 1947, Plate 2 [2 of 3]
- 00046: Revision of Scar and Eye Lids, Julious E. Cardel, Sept 1947, Plate 3 [3 of 3]
- 00047: Use of Tantalum Plate in Covering Skull Defect, Harold Beach, Plate 1 [1 of 7]
- 00048: Use of Tantalum Plate in Covering Skull Defect, Harold Beach, Plate 2 [2 of 7]
- 00049: Use of Tantalum Plate in Covering Skull Defect, Harold Beach, Plate 3 [3 of 7]
- 00050: Use of Tantalum Plate in Covering Skull Defect, Harold Beach, Plate 4 [4 of 7]
- 00051: Use of Tantalum Plate in Covering Skull Defect, Harold Beach, Plate 5 [5 of 7]
- 00052: Use of Tantalum Plate in Covering Skull Defect, Harold Beach, Plate 6 [6 of 7]
- 00053: Use of Tantalum Plate in Covering Skull Defect, Harold Beach, Plate 7 [7 of 7]
- 00054: Patent Interventricular Septum, Heart Abnormality, Baby McKeller, A-38-47
- 00055: A Repair of Inguinal Hernia Using Cooper's Ligament, Procedural Notes and Plates 1-9
- 00056: Lipemia Reninalis, Case of Young Jewish Male, March 1948
- 00057: Hinge Lock, B-Inter Proximal Retention Screw, C Hooks, D Screw, Unknown Patient, n.d., #2



## **Box 031: Working Drawings for Dibble and McCormick Hospitals**

Note: these drawings have not been attributed to a specific artist. As they focus on the same subject and use the same techniques as Woodrow Wilson (Box 030), and they were originally stored with files attributed to June Gibbons (Box 025) and Wilson, they are included here. There are several dozen drawings included in folders 00018-00033; the finding aid below only includes a representative sample.

00001: Ralph Oxford, 9/21/45



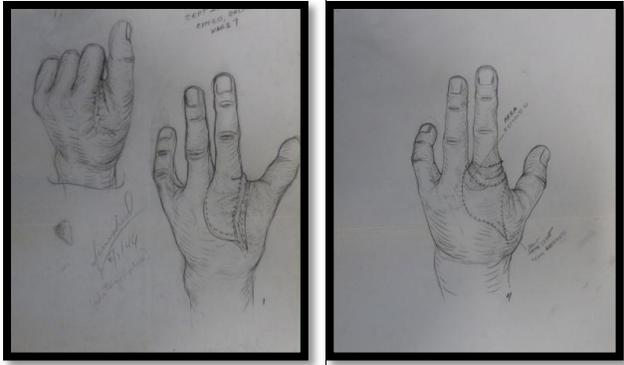

00002: Arthur Jones, 4/2/46



00003: Lawrence Staley, 4/9/46



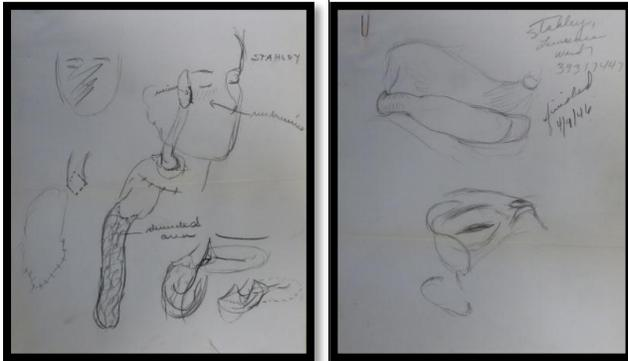

00004: William Savage, 4/16/46  
00005: Wesley Warlick, 4/29/46  
00006: Pedro Ruiz, 6/7/46  
00007: Emil Burch, 6/22/46  
00008: Rubin Grant, 6/25/46  
00009: MacFarland, 6/30/46  
00010: Patrick Foley, 9/9/46  
00011: Ira Sewell, 10/3/46  
00012: Sylvia Swanson, n.d.  
00013: James Washburn, n.d.  
00014: Lawrence Stimmel, n.d.  
00015: Otto Ottoson, n.d.  
00016: Geo. Gillespie, n.d.

## Box 032: Misc. Artists

00001: Lt. Askey, Woman on Stool, Half Hour Sketch, Case #62



00002: Vernon Childs, Human-Machine Time-Distance Relationships, 2/6/59

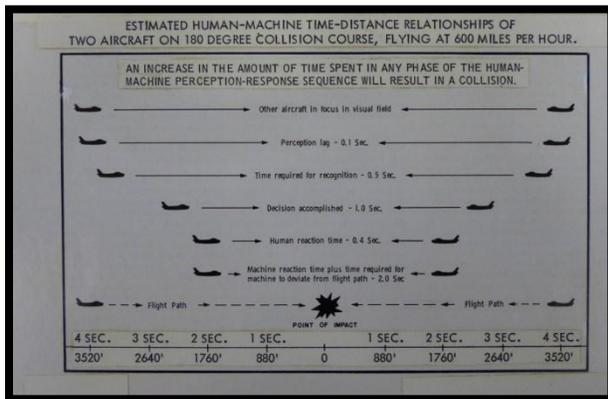

00003: Vernon Childs, Structure of the Eye, 11/9/59

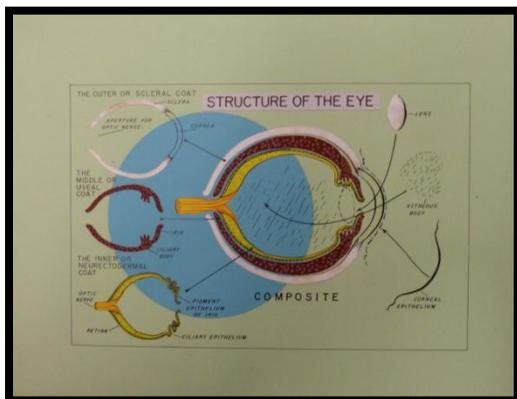

00004: Day, Normal Lens Between Anterior Capsule and Anterior Subcapsular Opacities, 1953



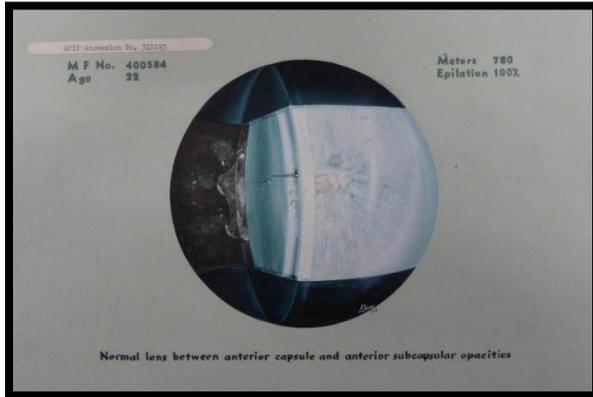

00005: Wm. P.D., Bladder and Papillary Hyperplasia, 1940

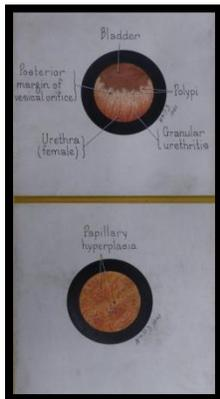

00006: M. Hadden, Abnormality of Genitals, n.d.

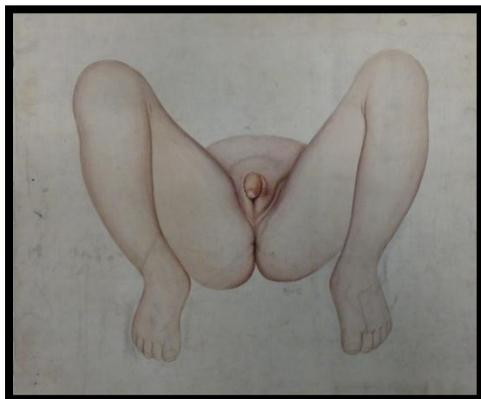

00007: Hollis, Unidentified Skull, #4, n.d.



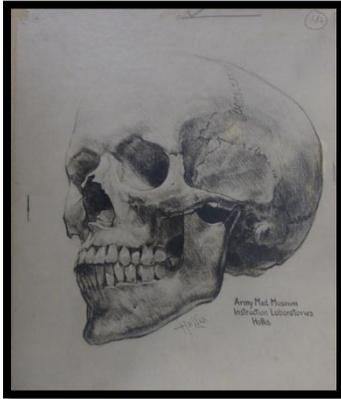

00008: Sgt. Clifton Potter, Mediastinal Teratoma, March 1944

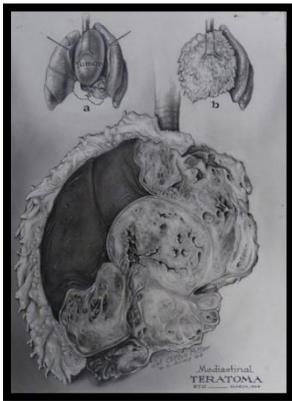

00009: IFS, Frontal Sinus Operation, #13, n.d.





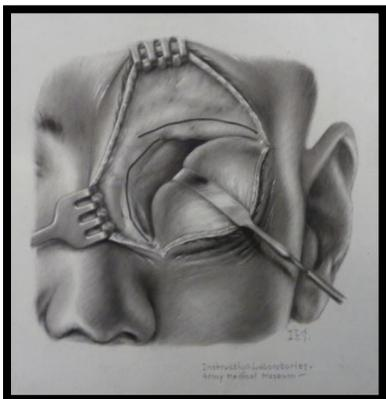

00010: McDonald Smith, Bronchogenic Carcinoma, 30 Year old White Male, 1935



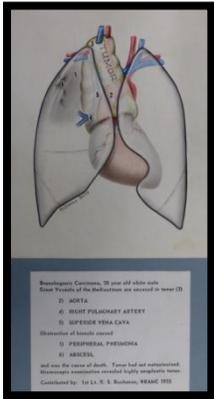

00011: Sturm, Maturation Sequence of Nucleated Red Cells

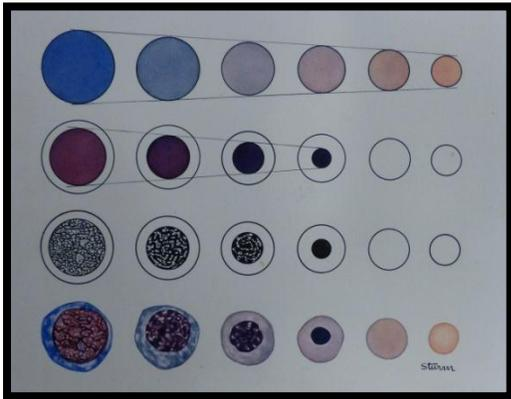

00012: Unknown Artist, Recurrent Dislocations of the Shoulder, Operation on a Laborer @ Walter Reed by Col. Keller, 4/23/23, Drawings/Sketches, #68

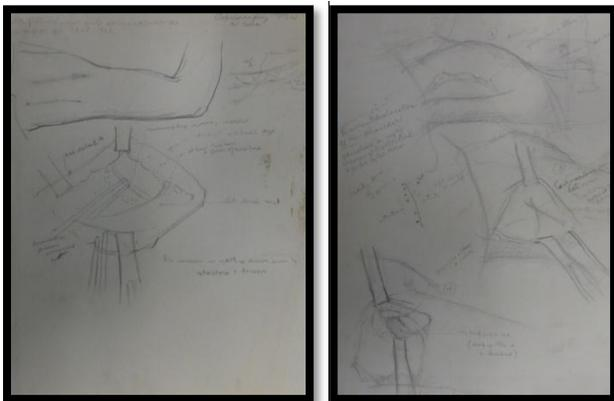

00013: Unknown Artist, Cut Surface of Gallstone, Concentric Layers of Crystals



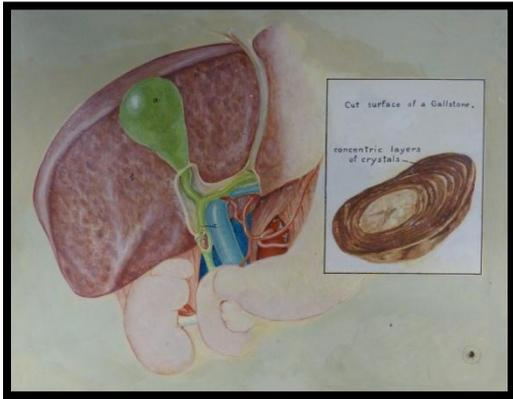

00014: Cat: Initial Cellular Response to Tubercle Bacilli, Camera Lucida, 10X Ocular, Oil Immersion



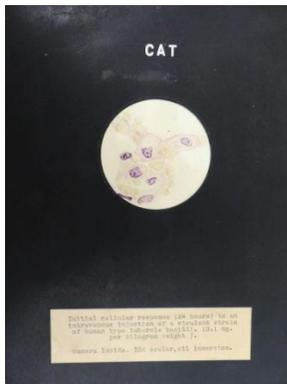

00015: Chicken: Initial Cellular Response to Tubercle Bacilli, Camera Lucida, 10X Ocular, Oil Immersion

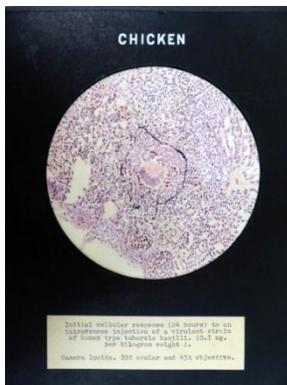

00016: Dog: Initial Cellular Response to Tubercle Bacilli, Camera Lucida, 10X Ocular, Oil Immersion



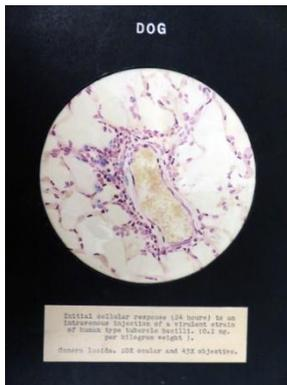

00017: Guinea Pig: Initial Response to Tubercle Bacilli, Camera Lucida, 10X Ocular, Oil Immersion

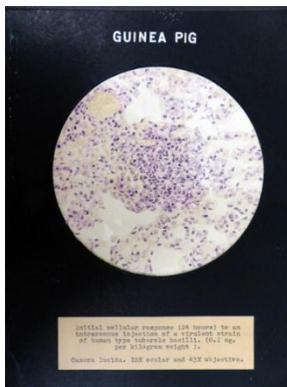

00018: Monkey Initial Cellular Response to Tubercle Bacilli, Camera Lucida, 10X Ocular, Oil Immersion





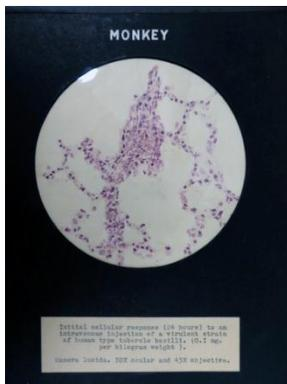

00019: Rabbit: Initial Cellular Response to Tubercle Bacilli, Camera Lucida, 10X Ocular, Oil Immersion



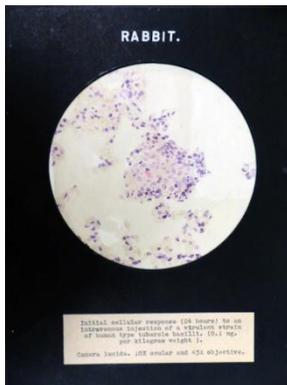

00020: Rat: Initial Cellular Response to Tubercle Bacilli, Camera Lucida, 10X Ocular, Oil Immersion



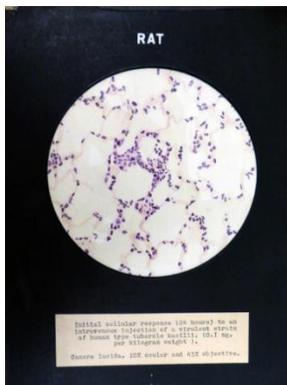

00021: Korean Scroll: Food Handlers, Accession No. 506180



### Box 033: Elementary Sanitation for Chinese

Includes 80 original drawings and photostatic copies, with English and Chinese translations of captions, for a booklet designed to promote sanitary behaviors and public health practices. The booklet tells the story of Lee, a Chinese young man who is “healthy because he takes good care of himself.” The story promotes frequent doctor’s visits, personal hygiene, preventive health practices, and general sanitation. The images below provide a representative sample of the contents.

